Пищеварительная система

Занятие №1

Анатомия органов пищеварения: ротовая полость. Губы, щеки, твердое и мягкое небо, зев, язык.

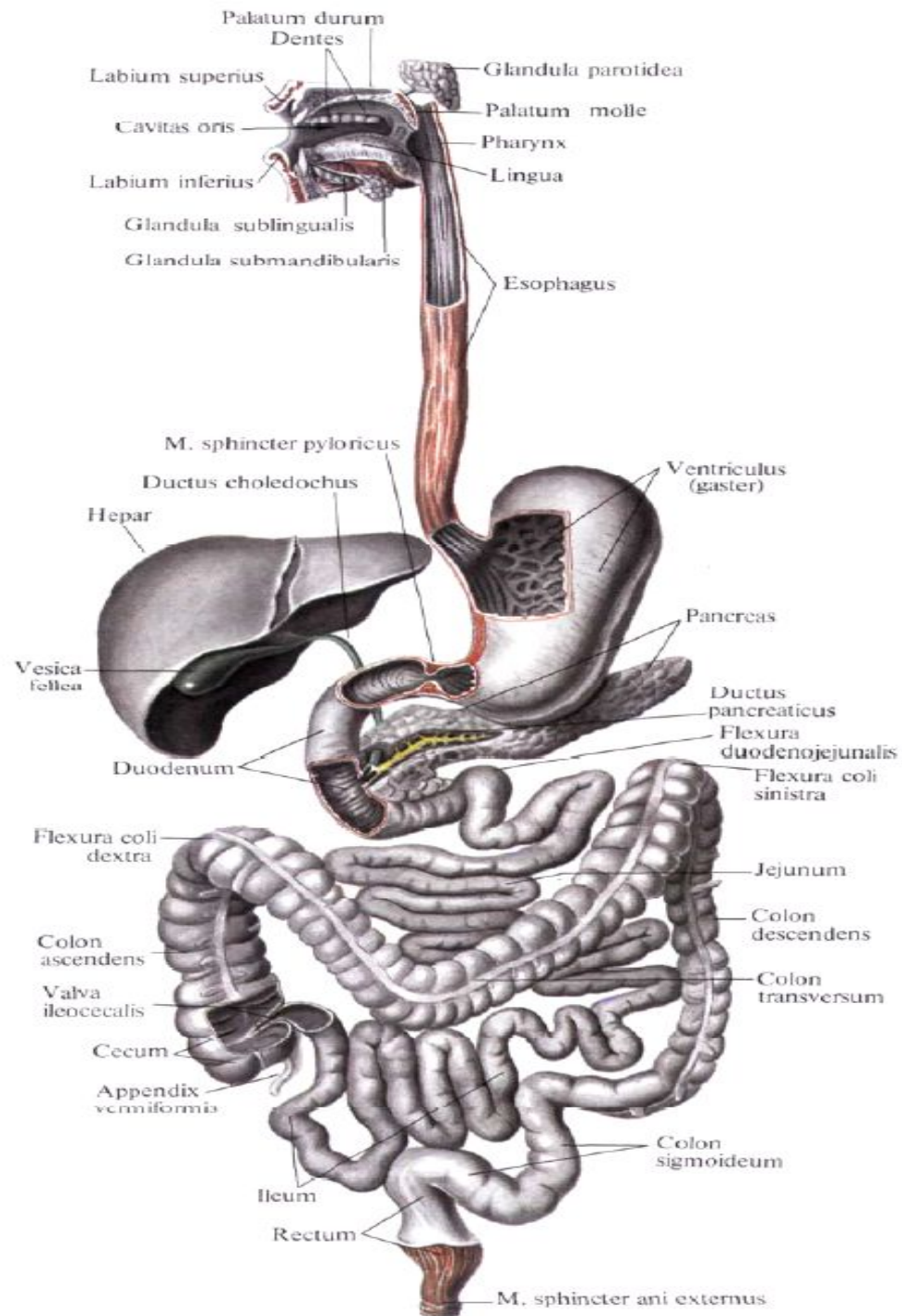

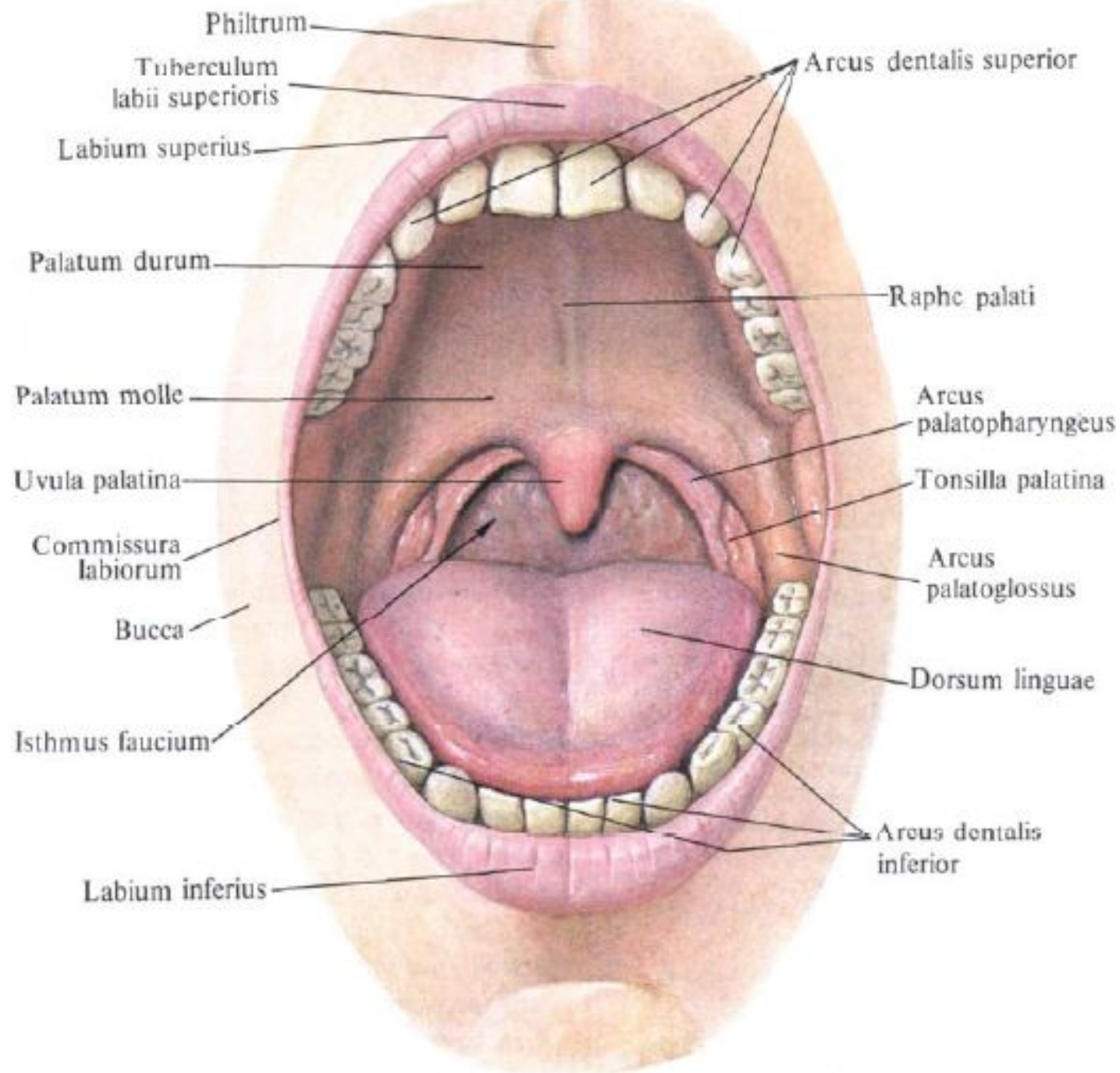

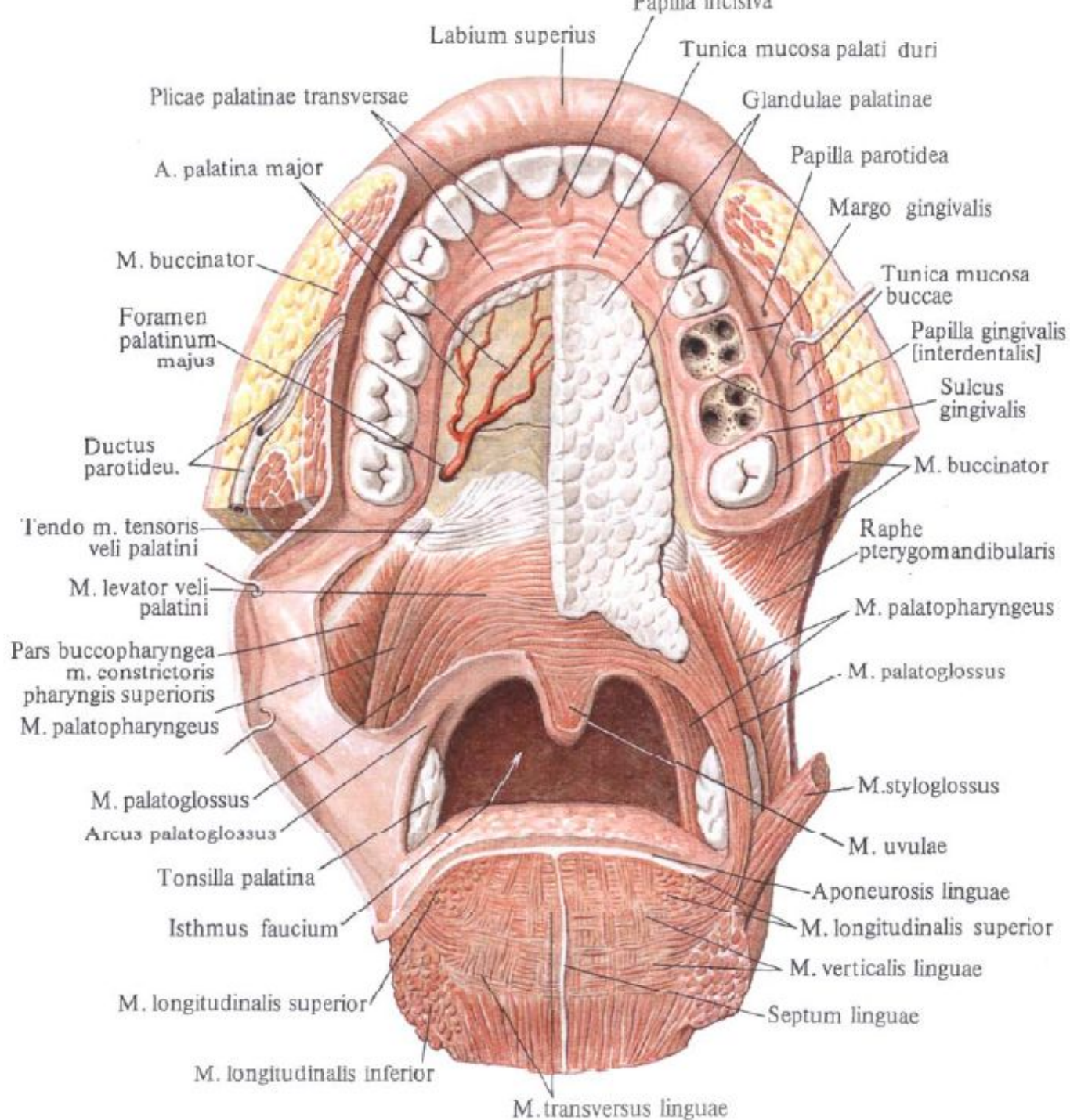

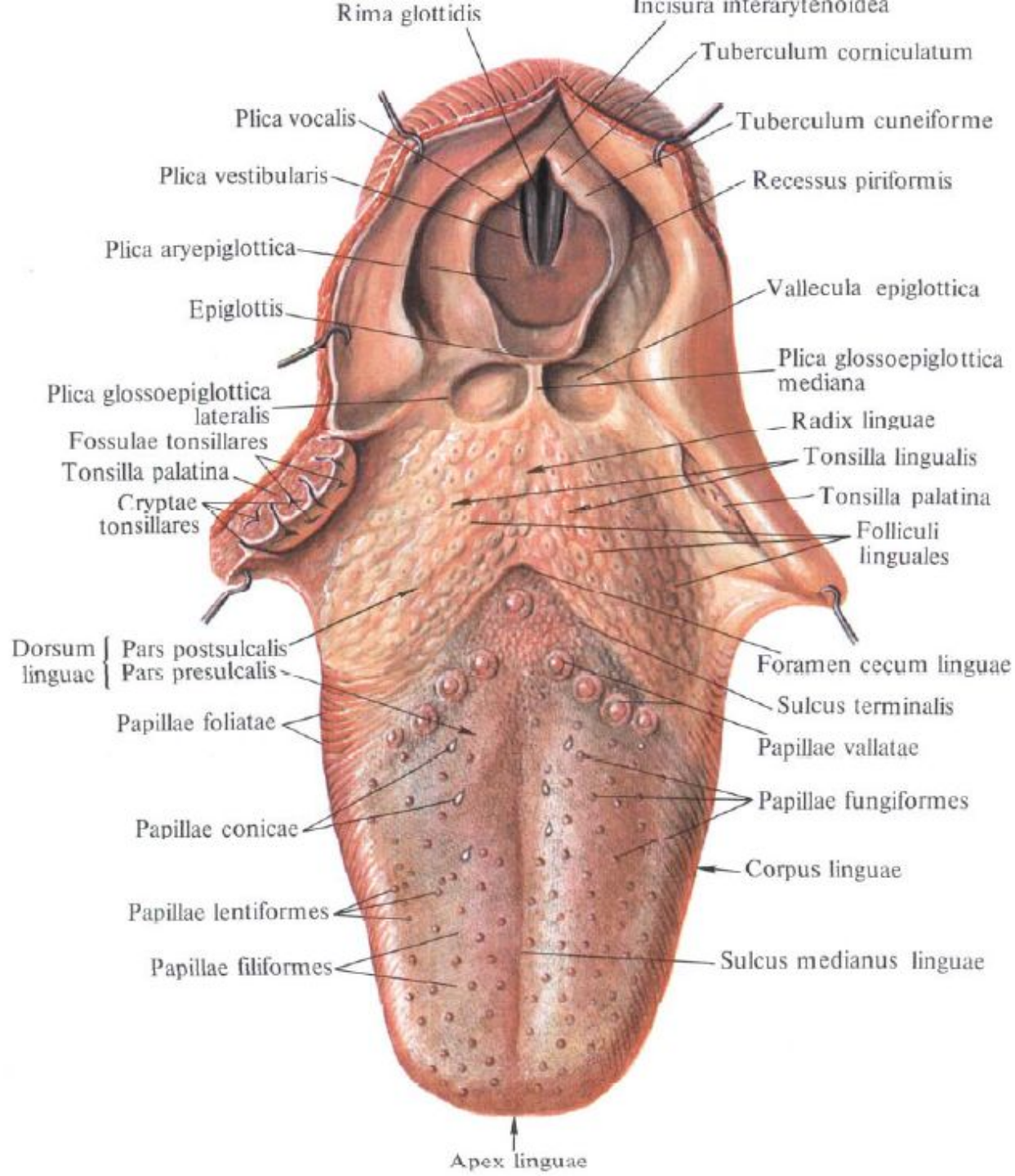

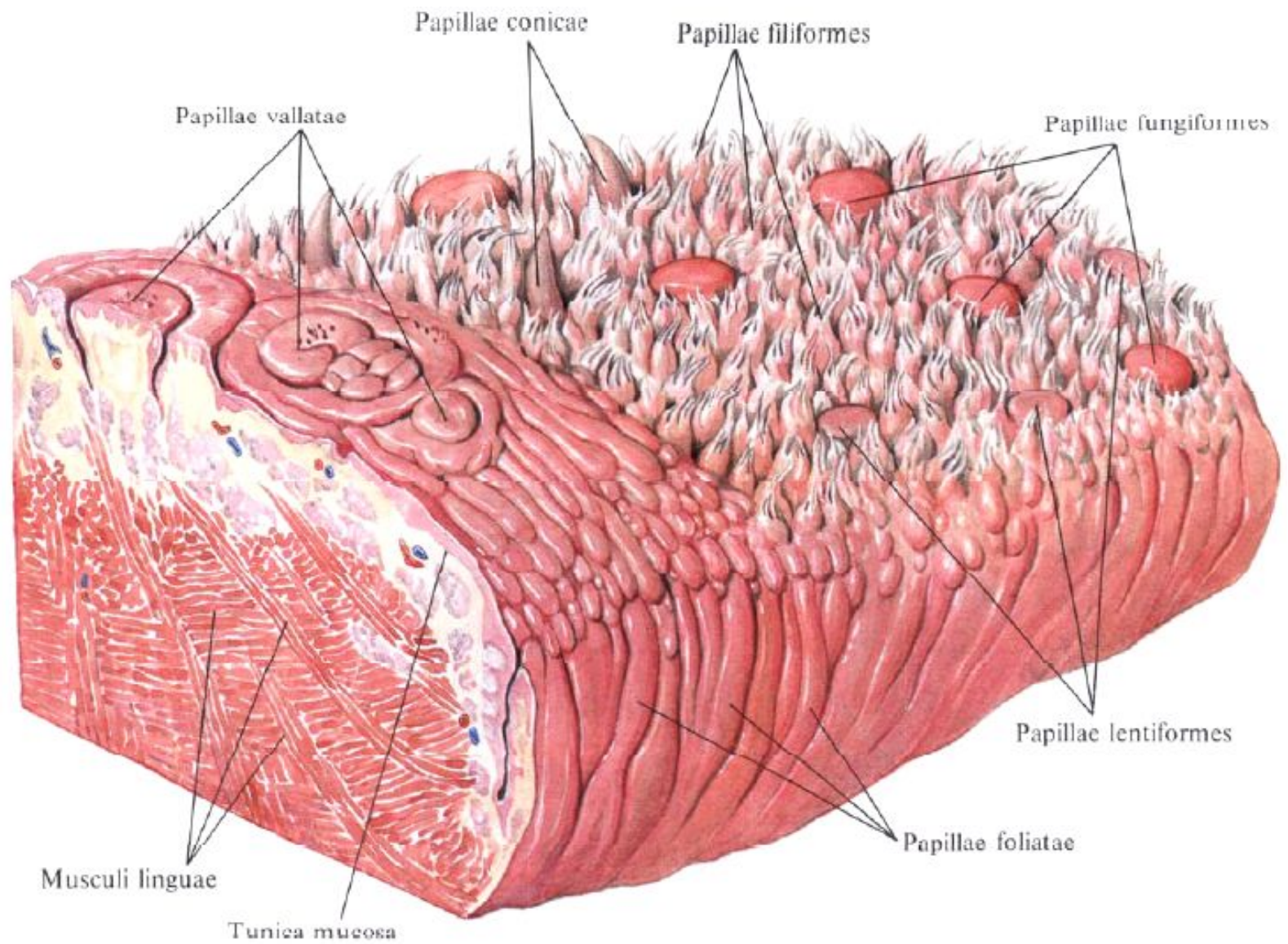

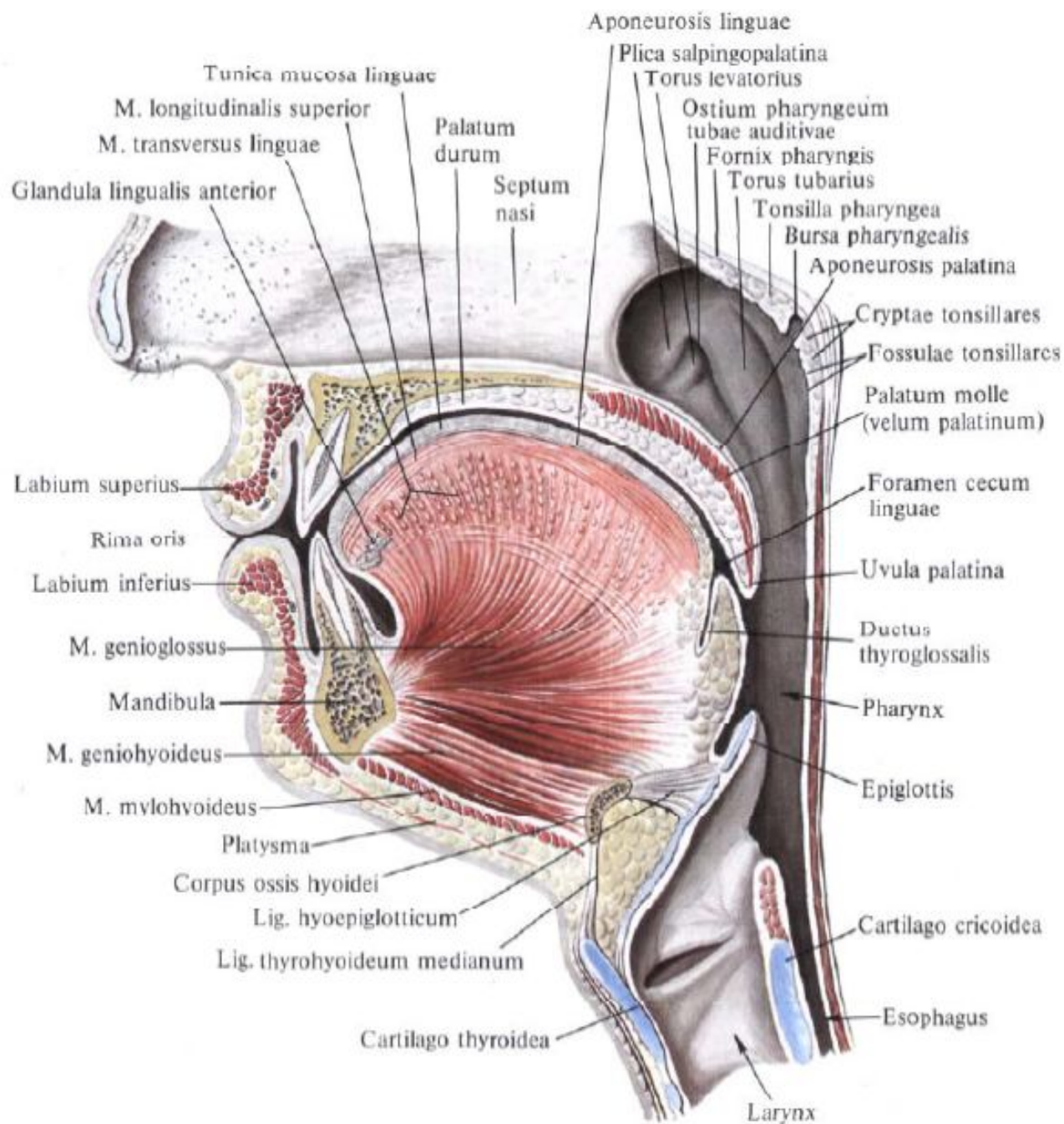

Занятие №2

Зубы, большие и малые слюнные железы.







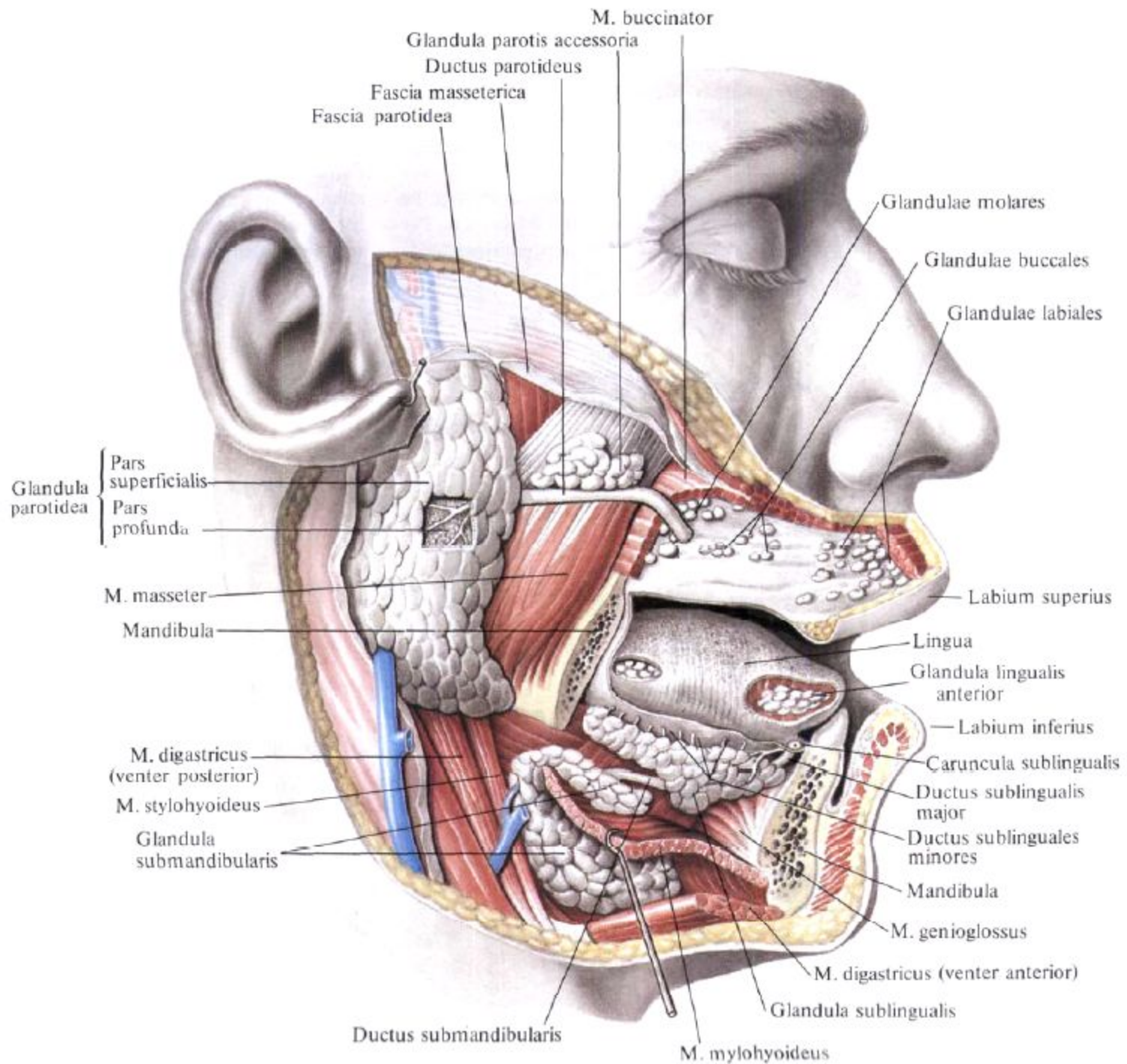

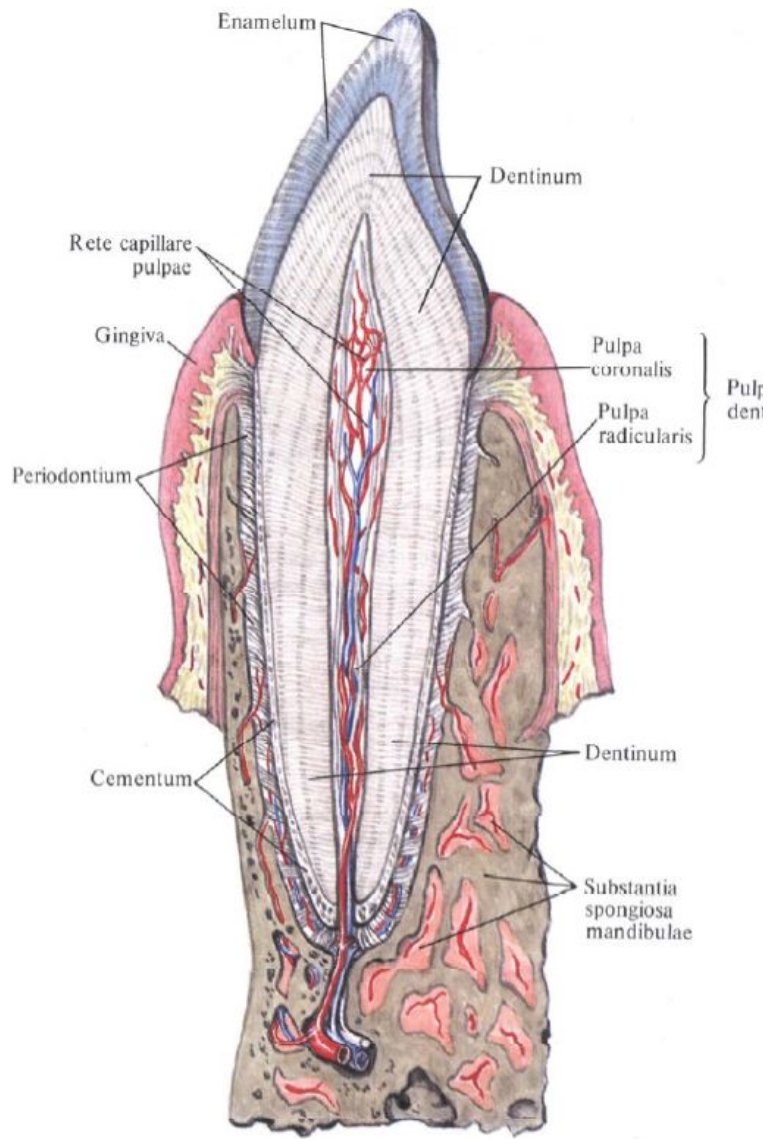

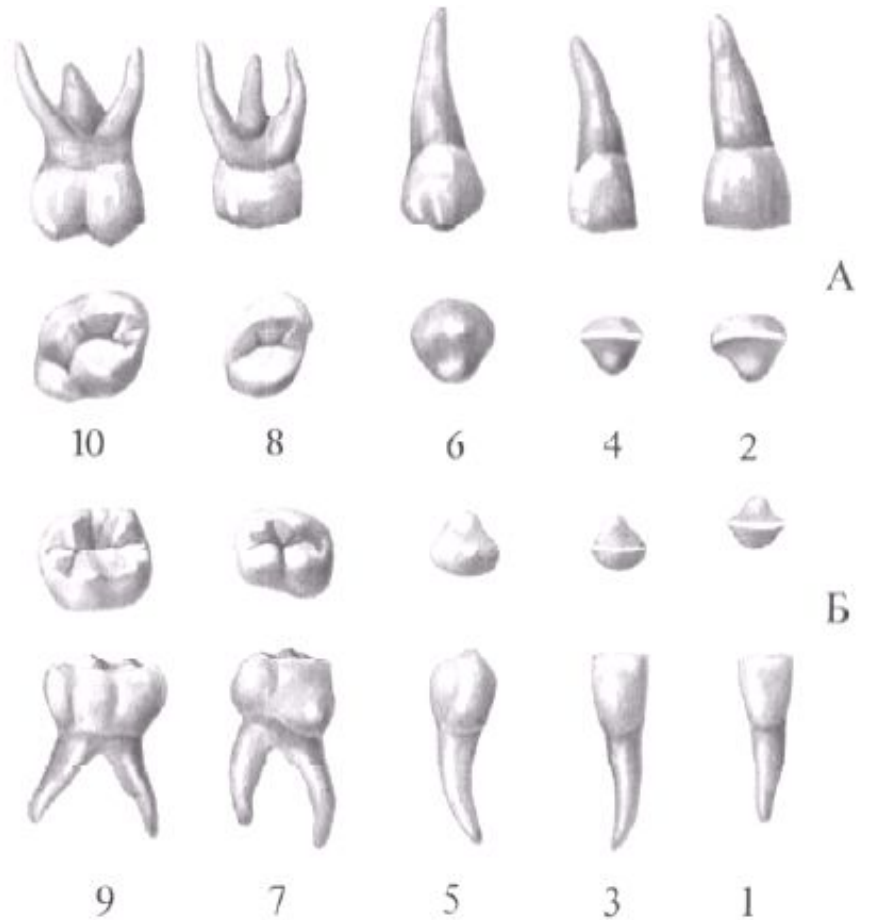

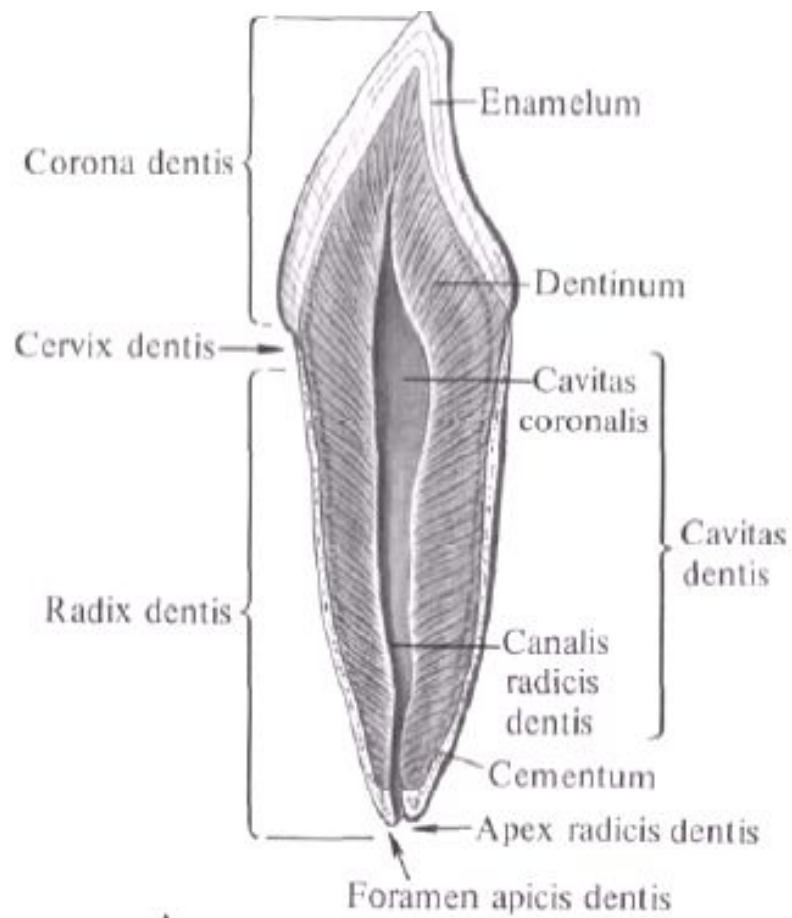

A

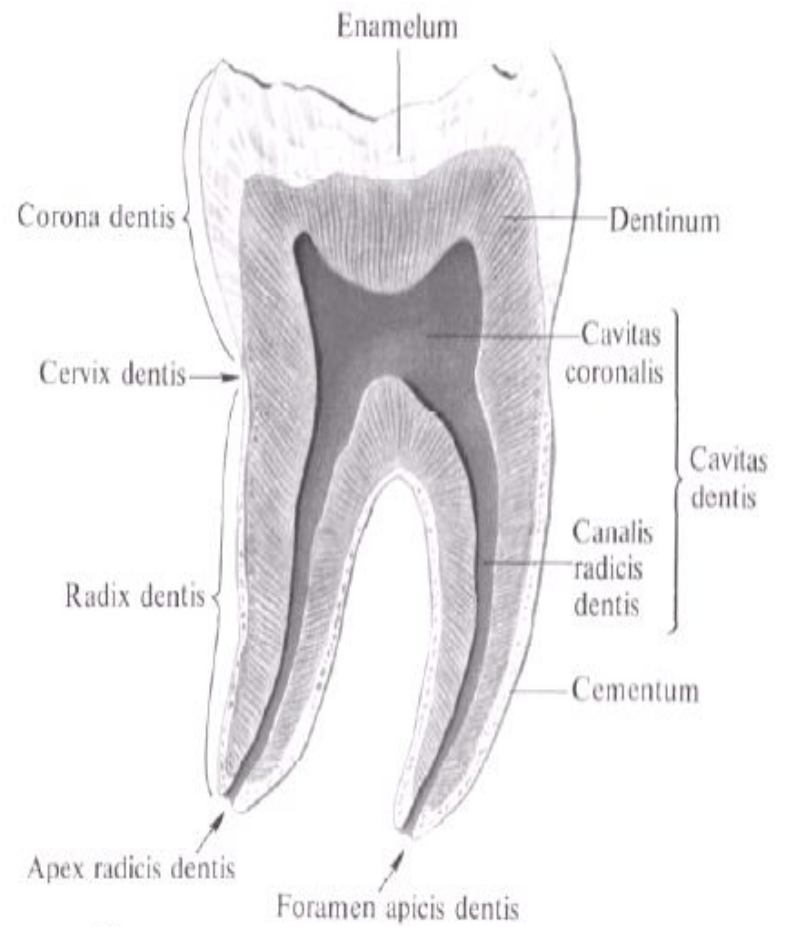

B

Занятие №3

Глотка, пищевод. Лимфоидное глоточное
кольцо. Анатомия желудка.

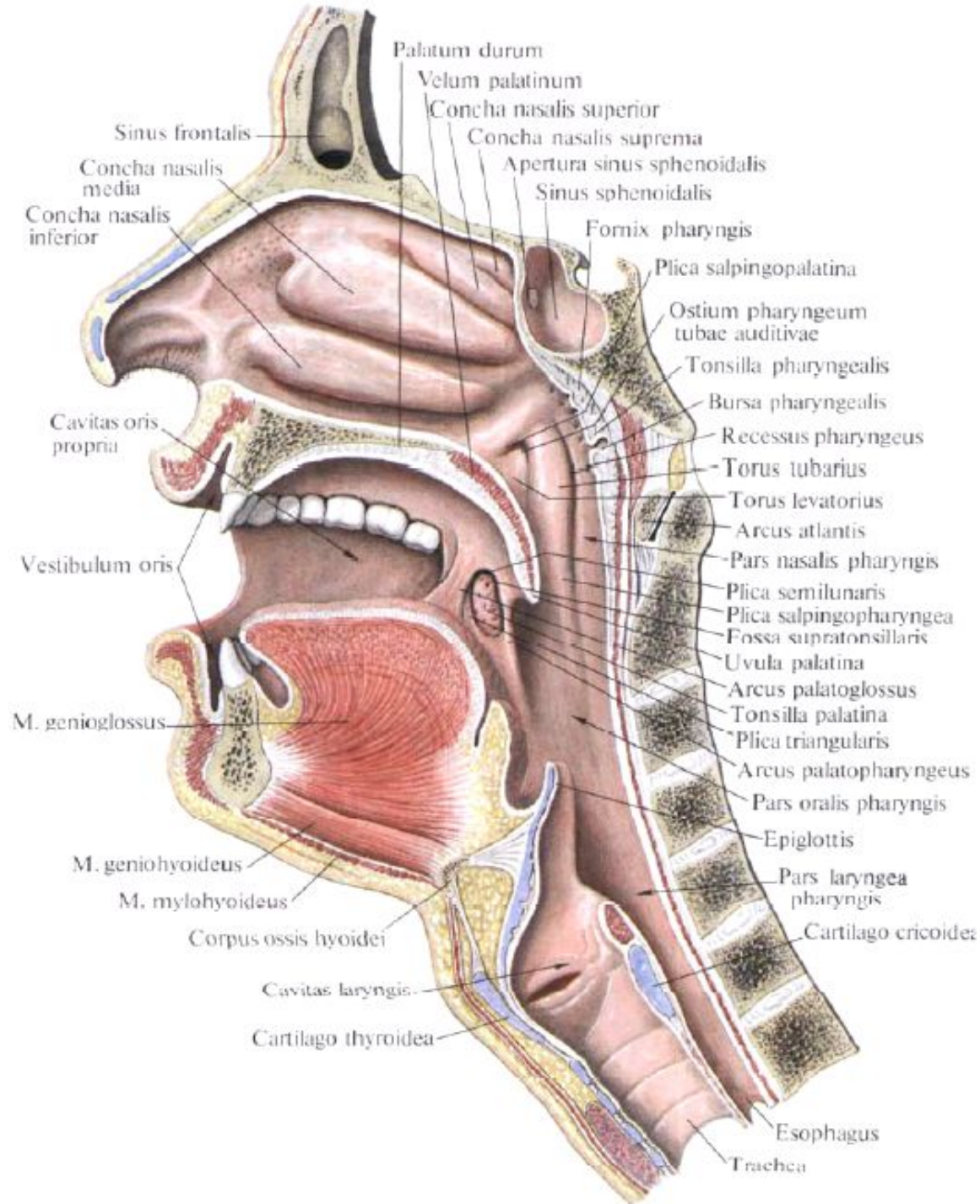

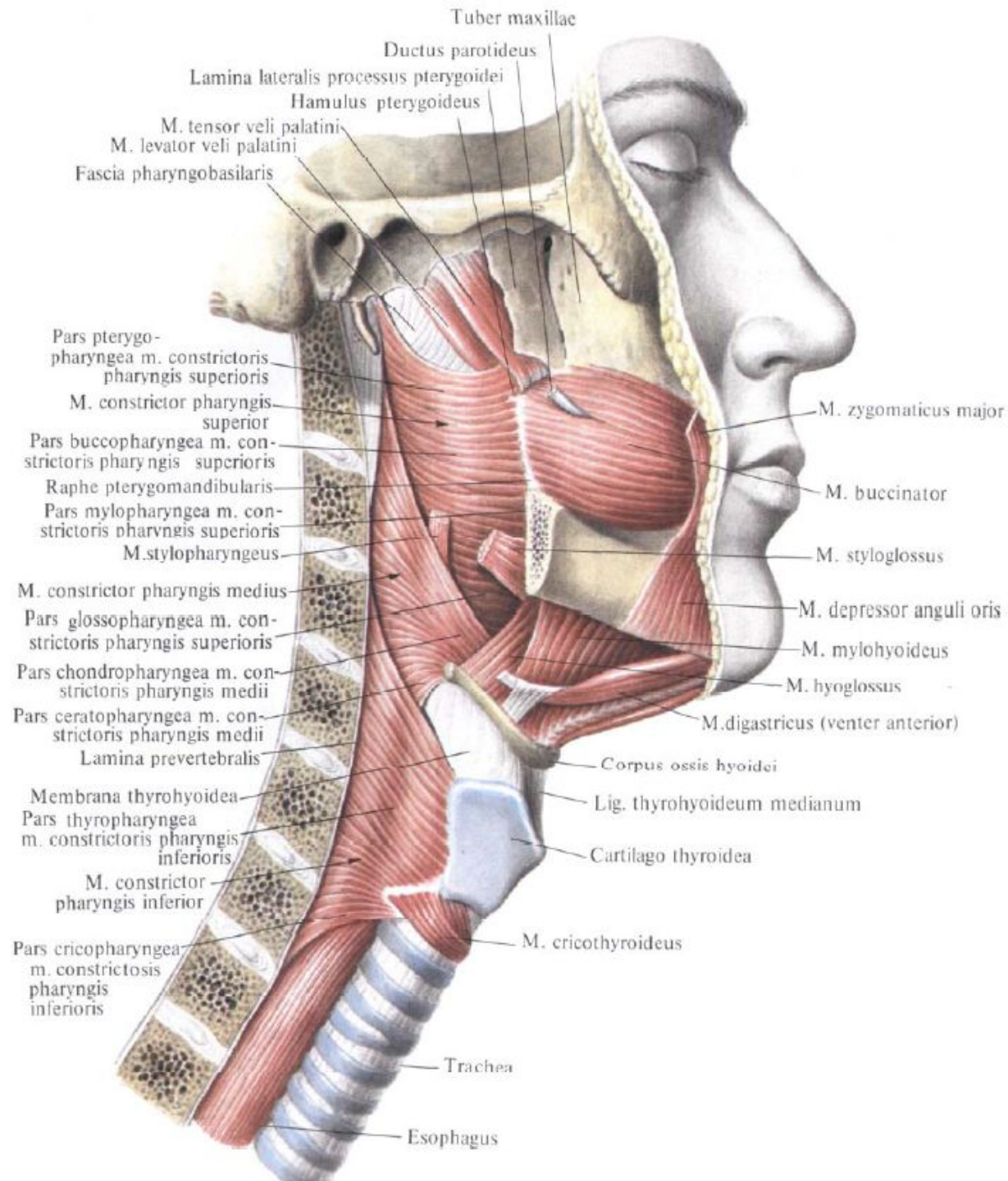

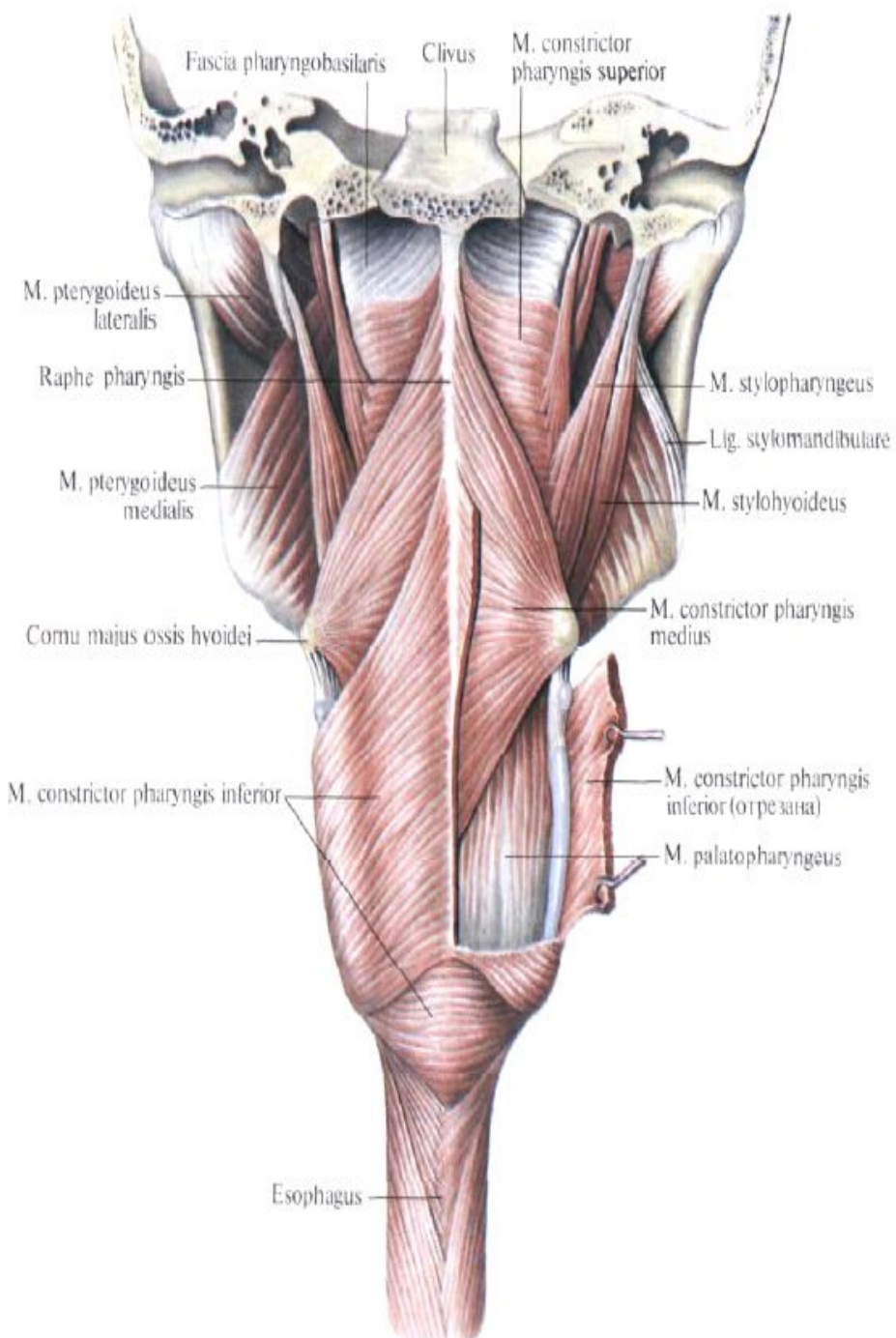

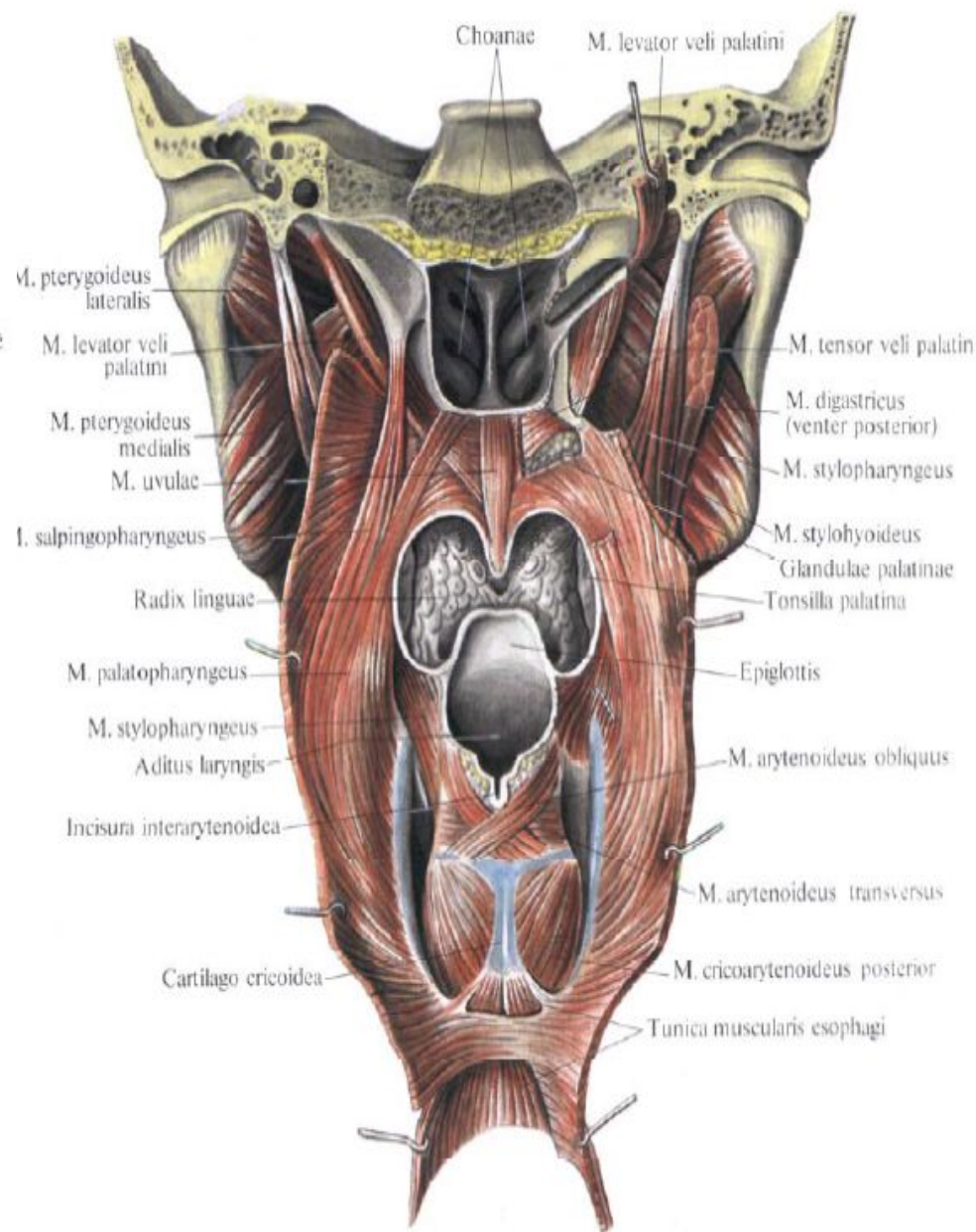

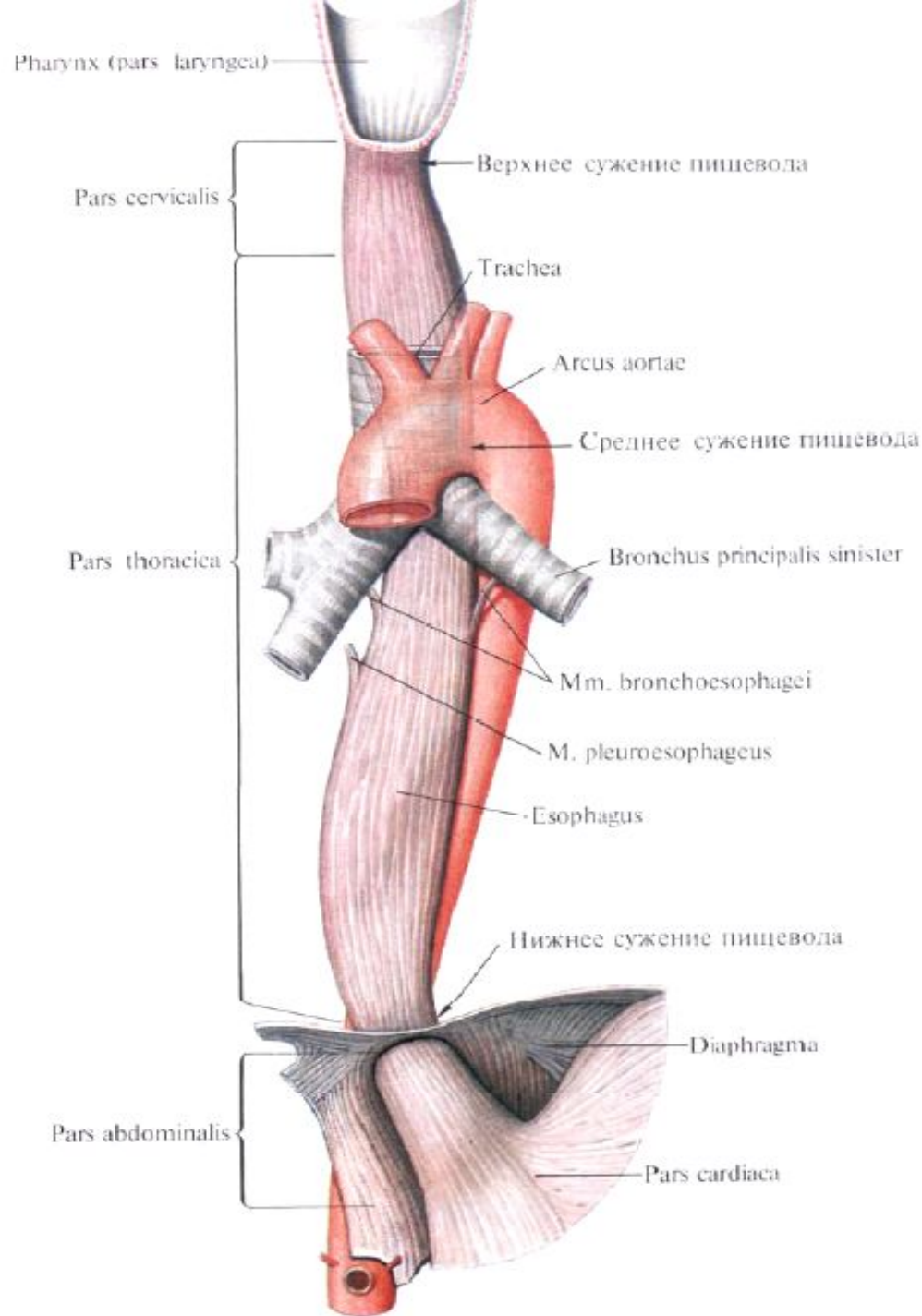

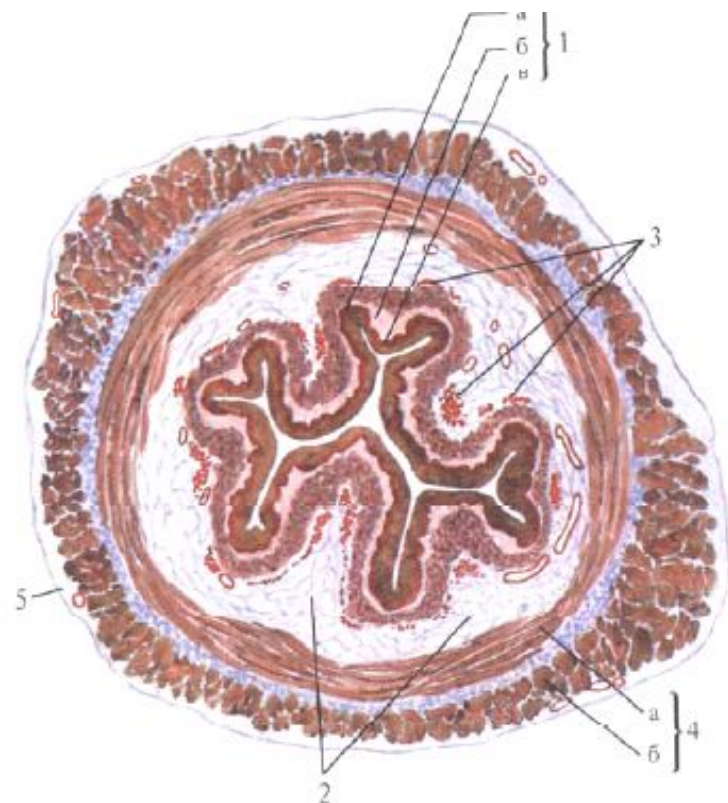

1 – tunica mucosa (a – epithelium, б – lamina muscularis mucosae, в – lamina propria mucosae);
 2 – tela submucosa; 3 – glandulae esophageae; 4 – tunica muscularis (a – stratum circulare tunicae muscularis, б – stratum longitudinale tunica muscularis); 5 – tunica adventitia.

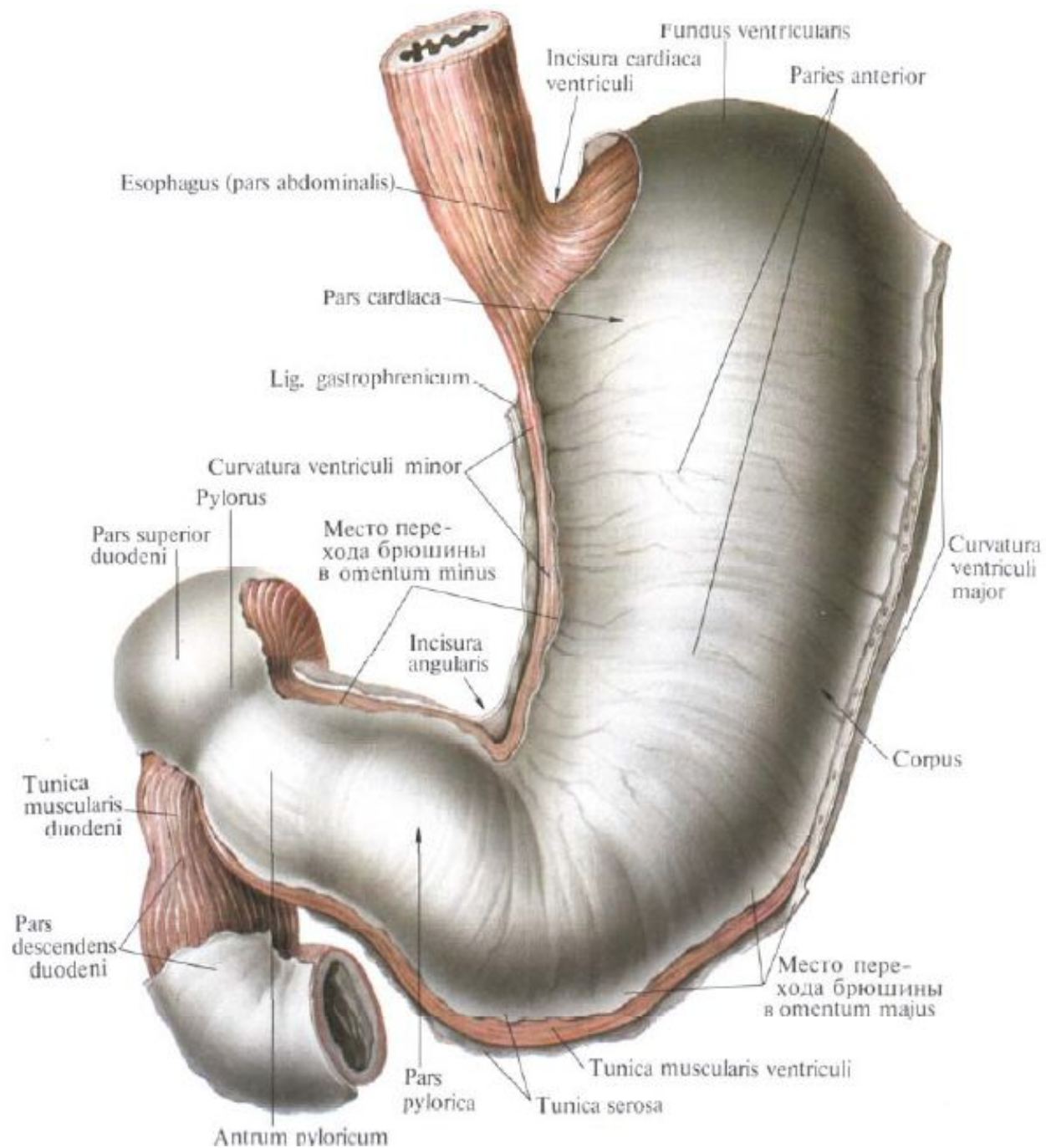

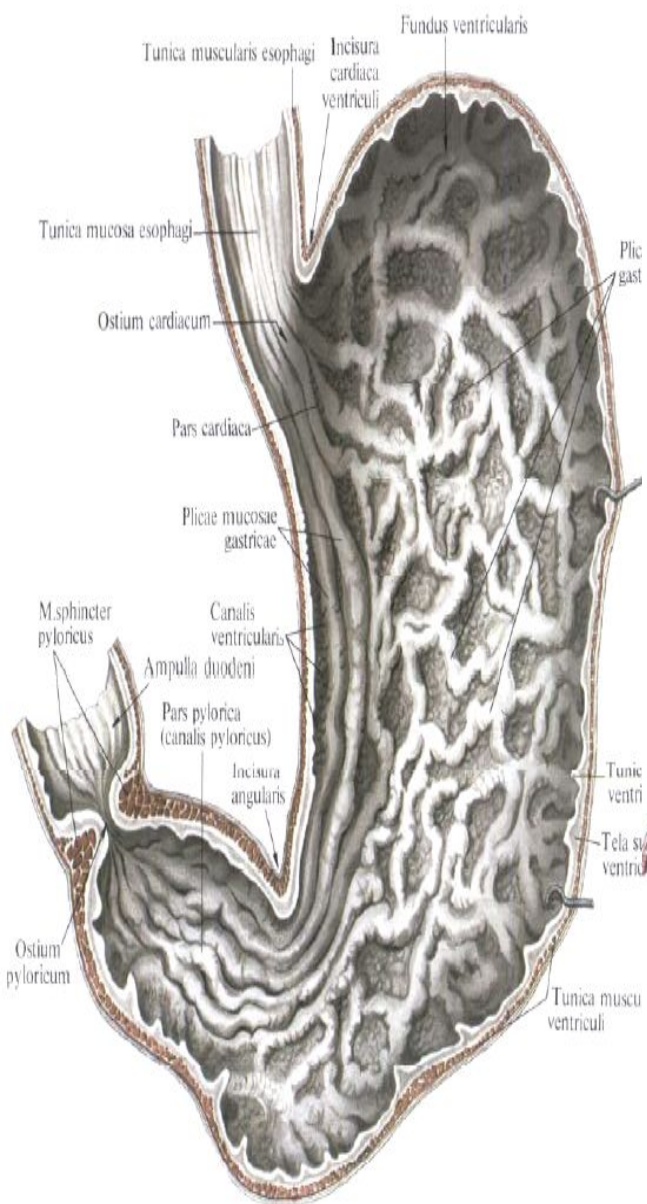

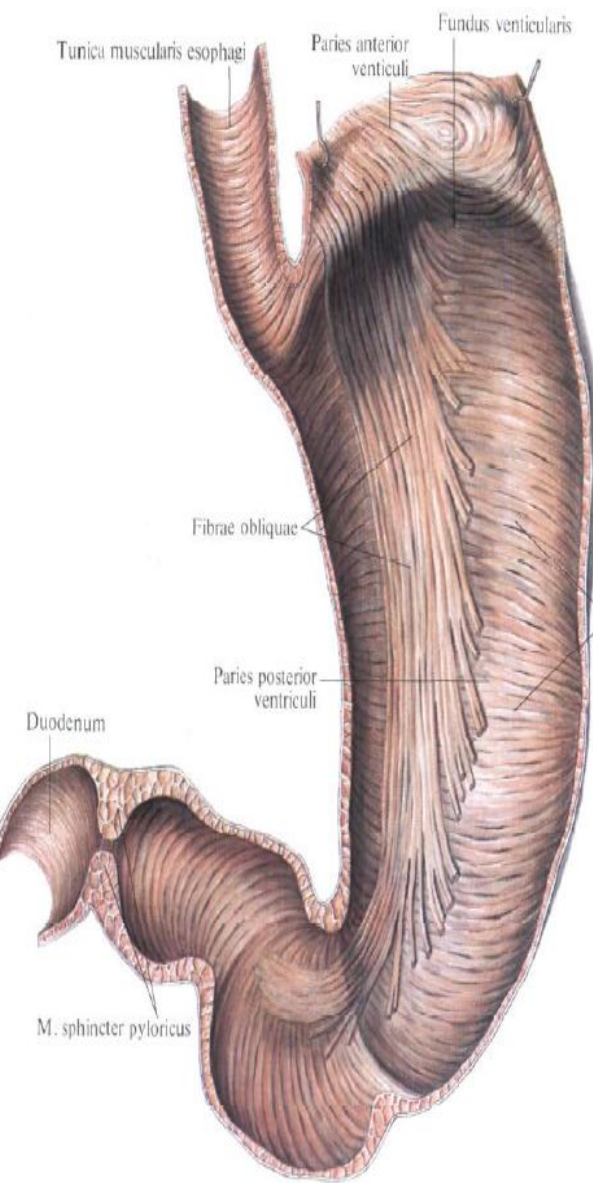

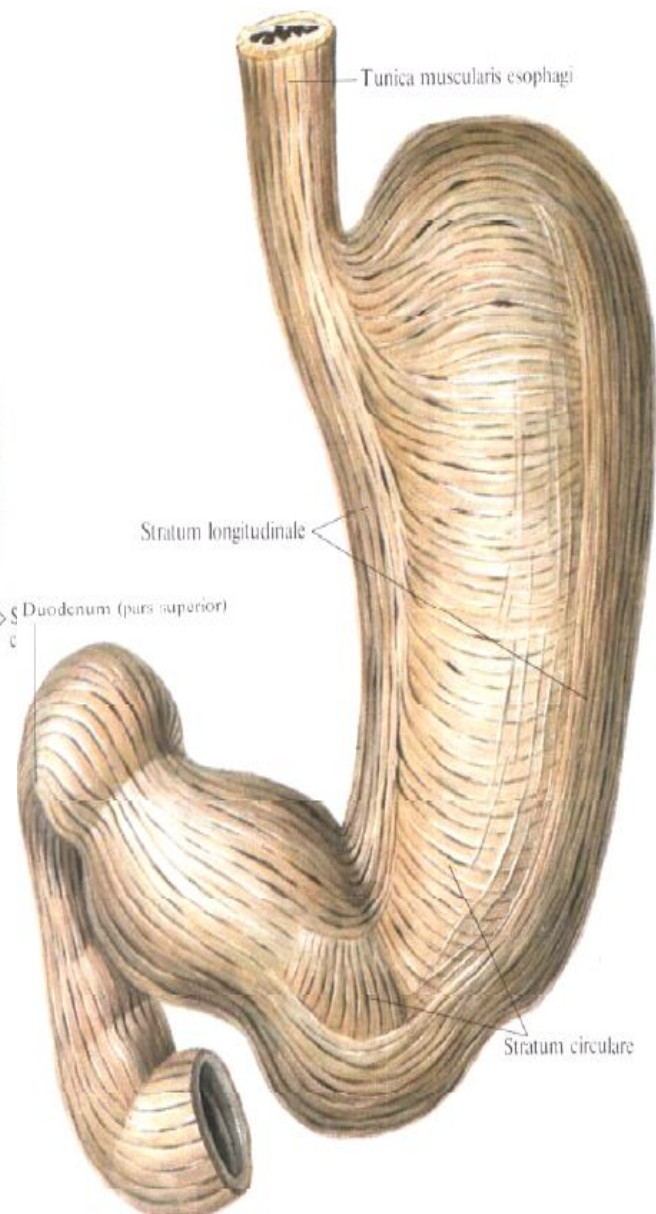

Занятие №4

Анатомия тонкой и толстой кишки.

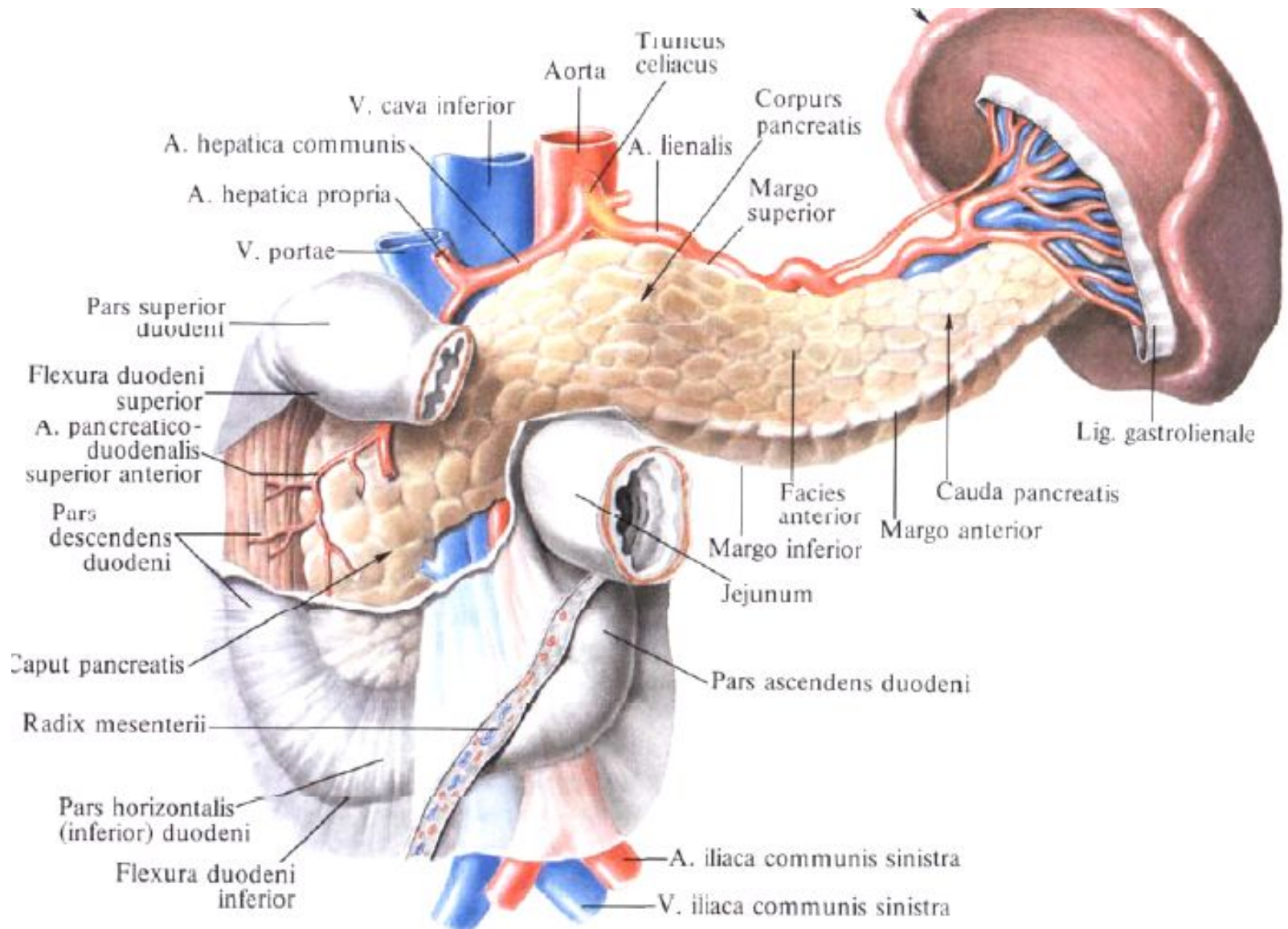

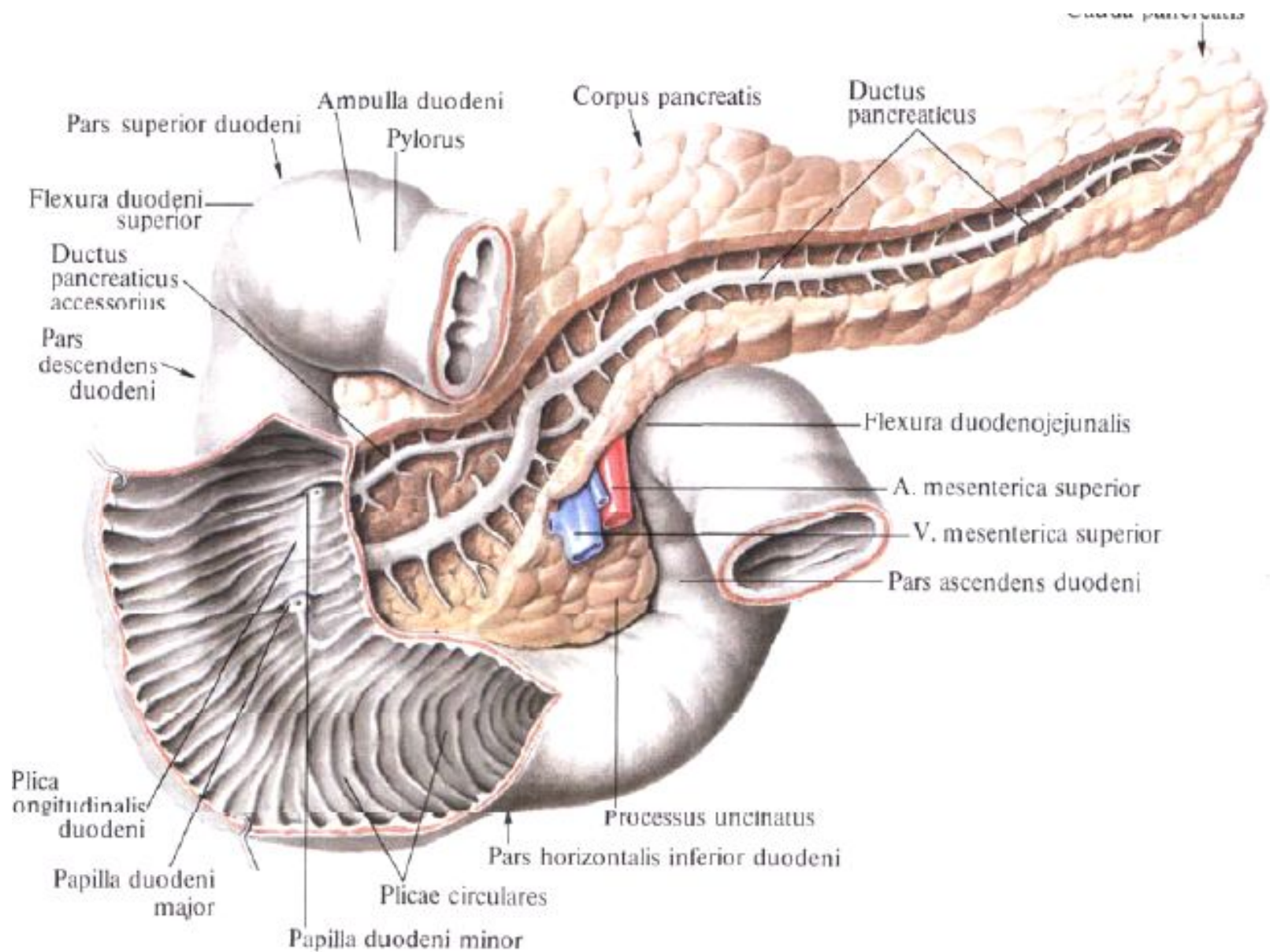

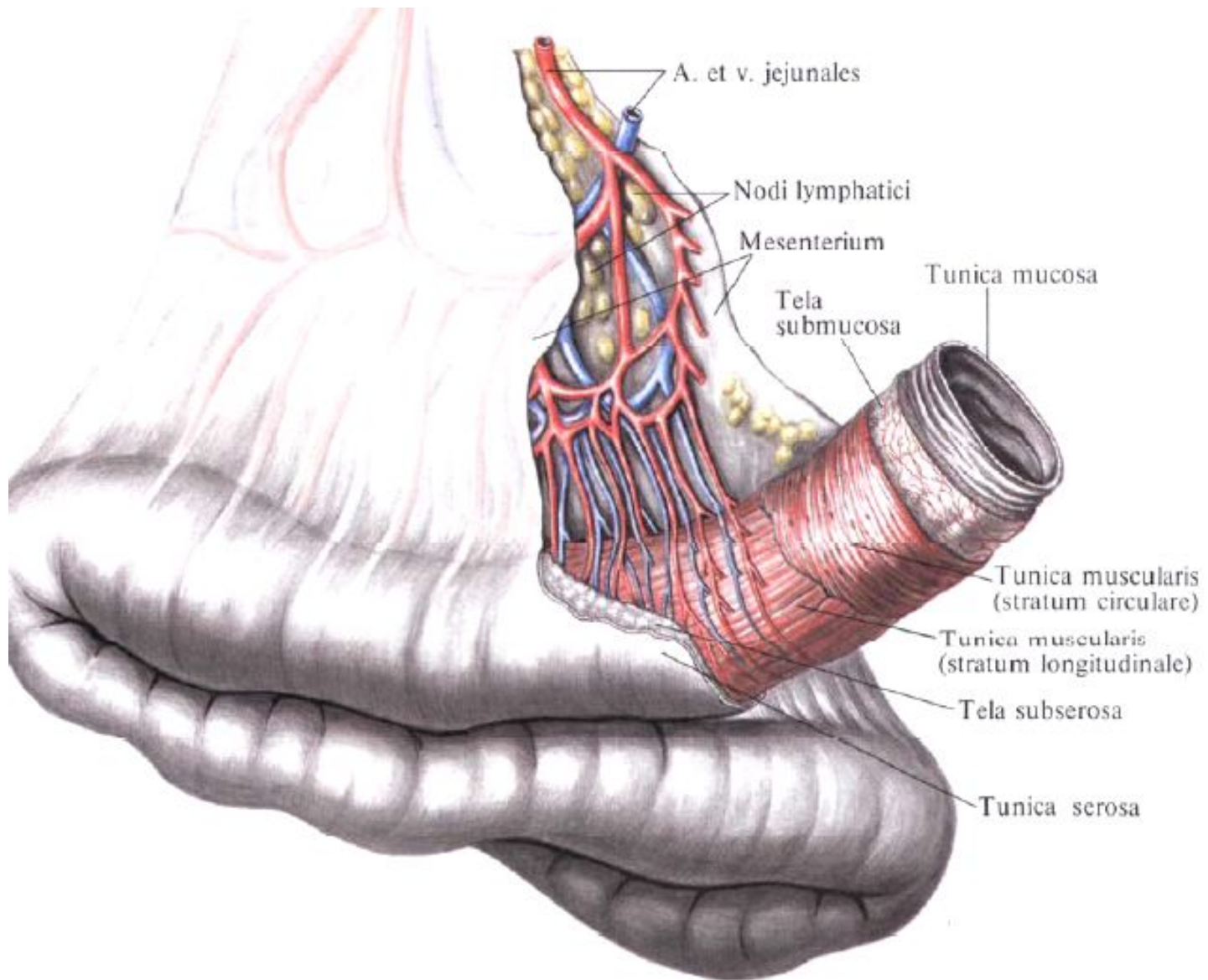

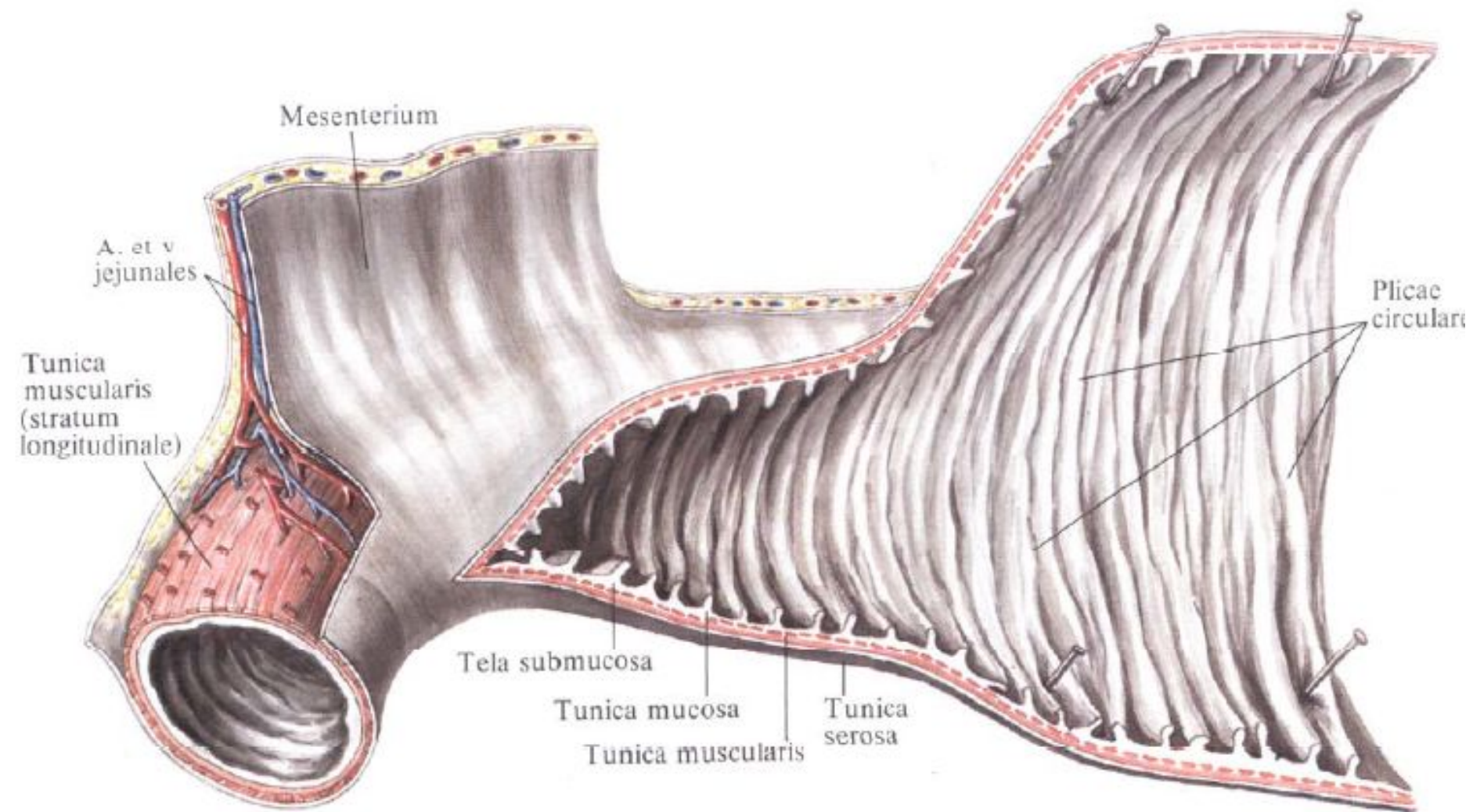

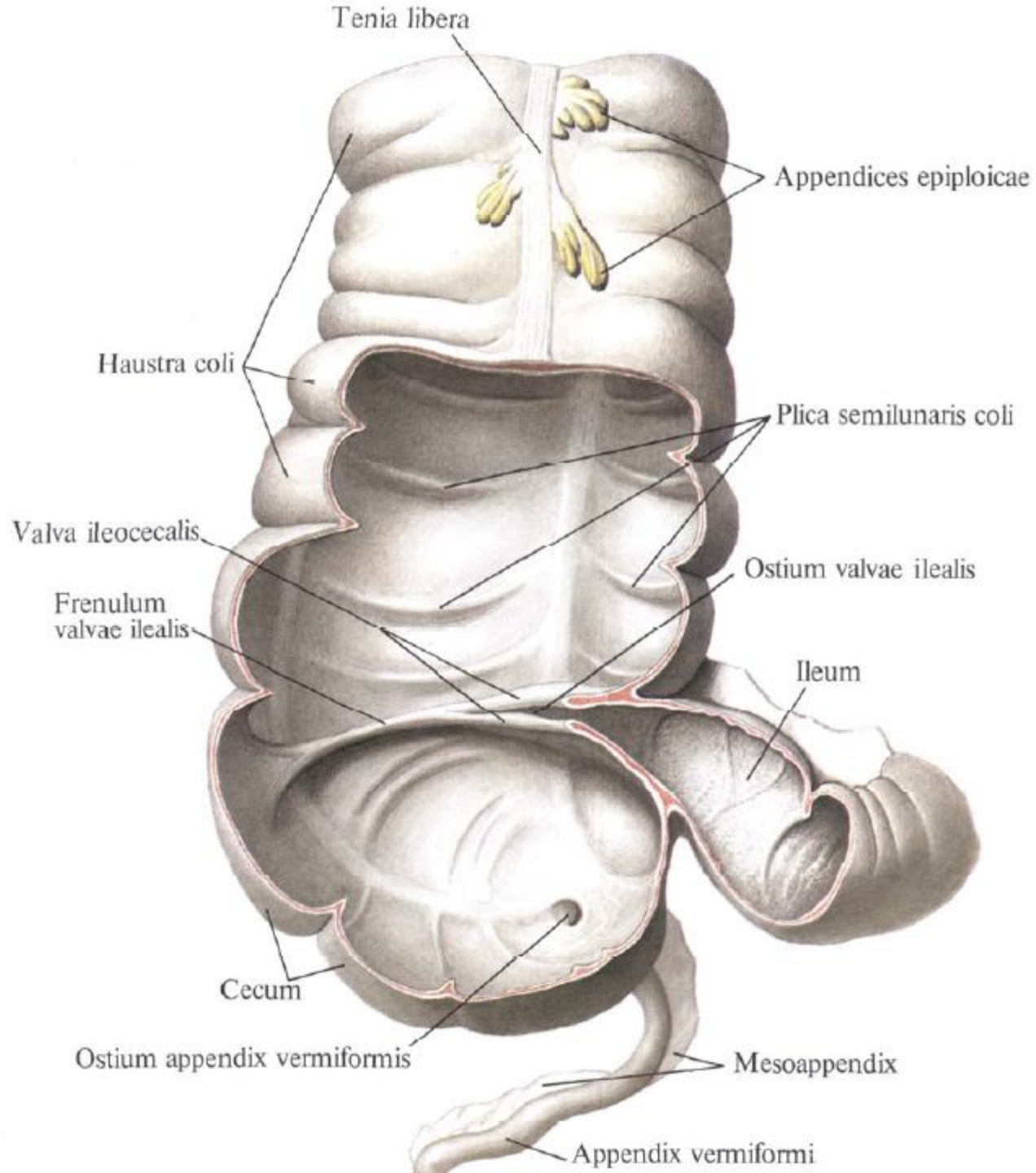

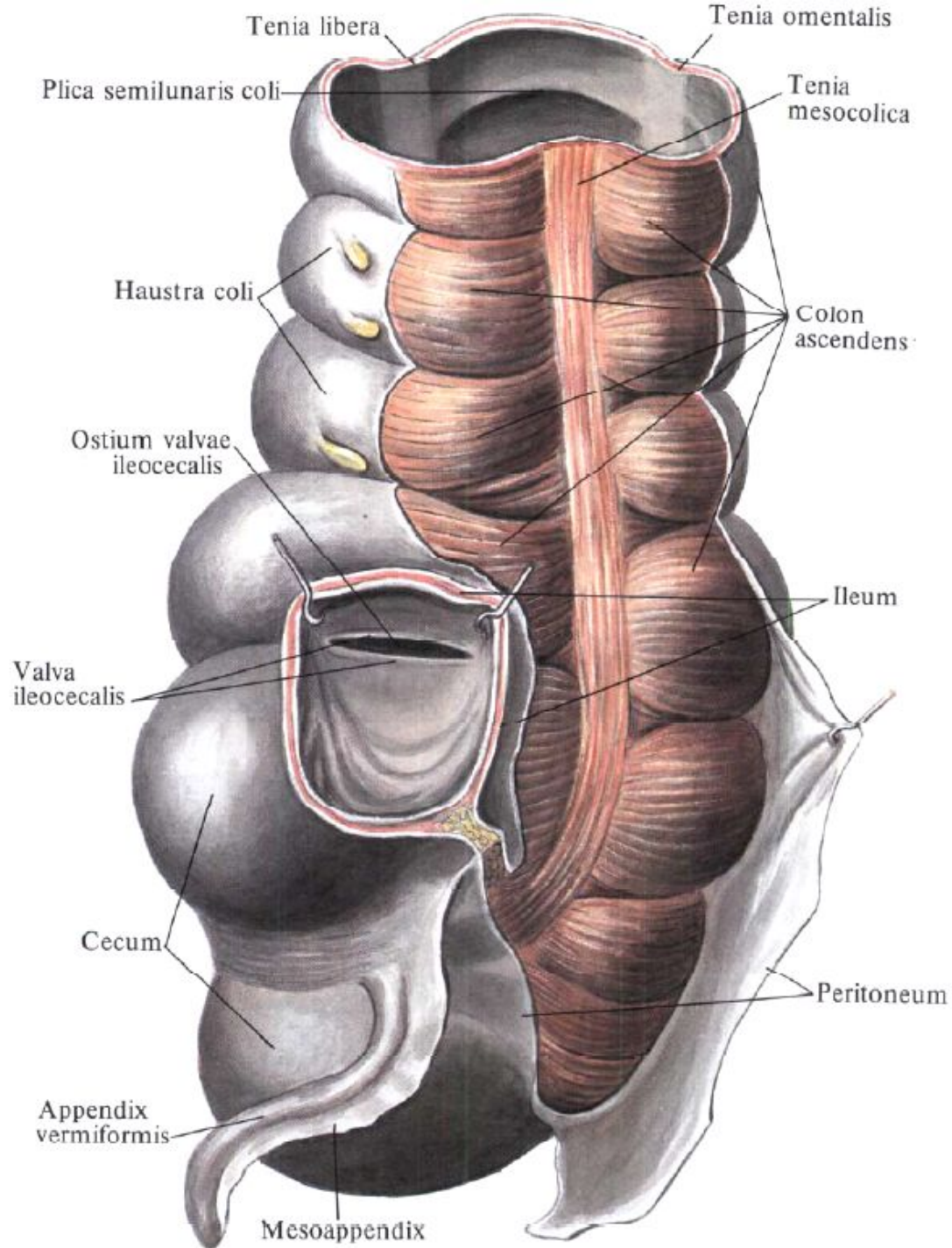

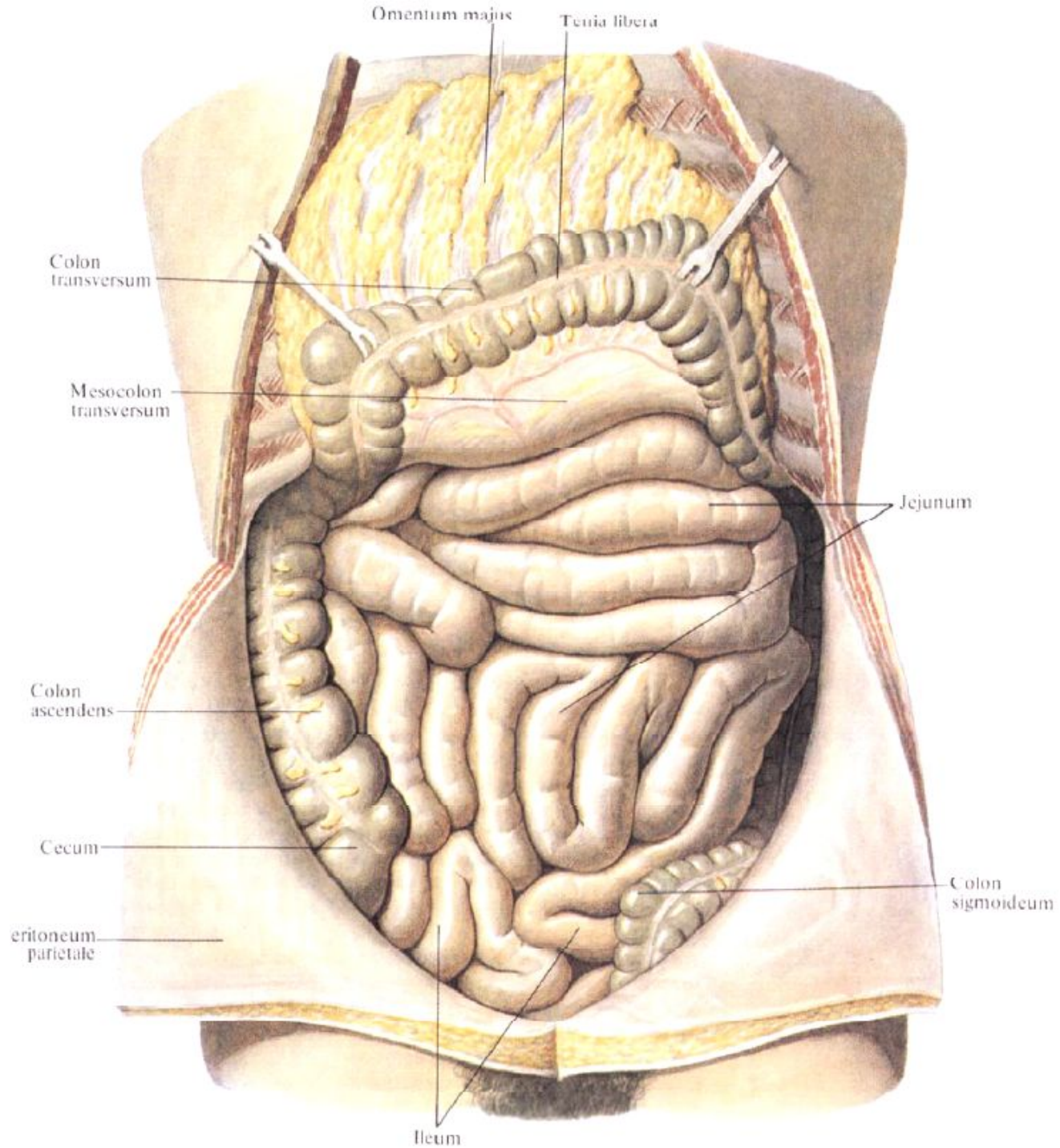

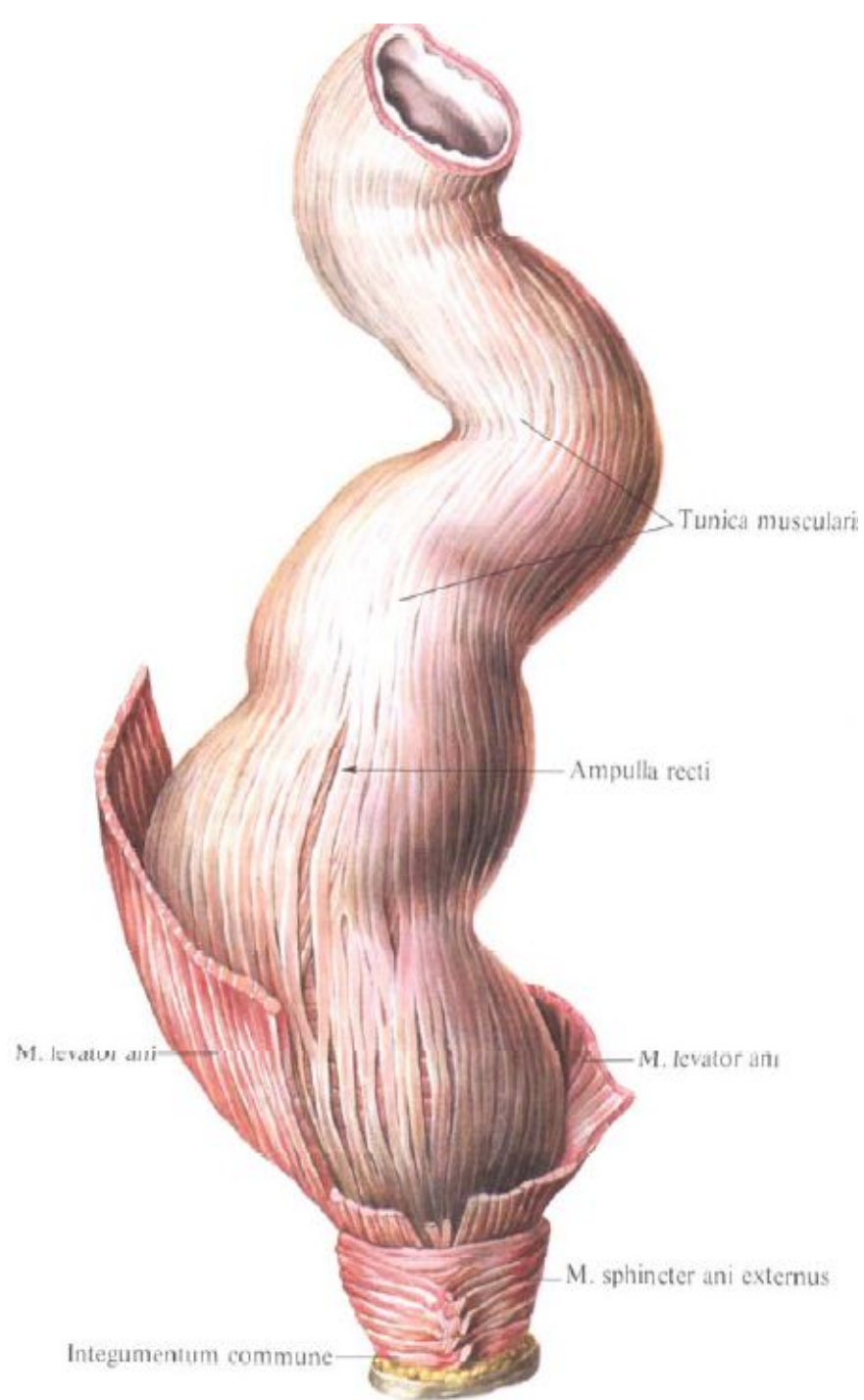

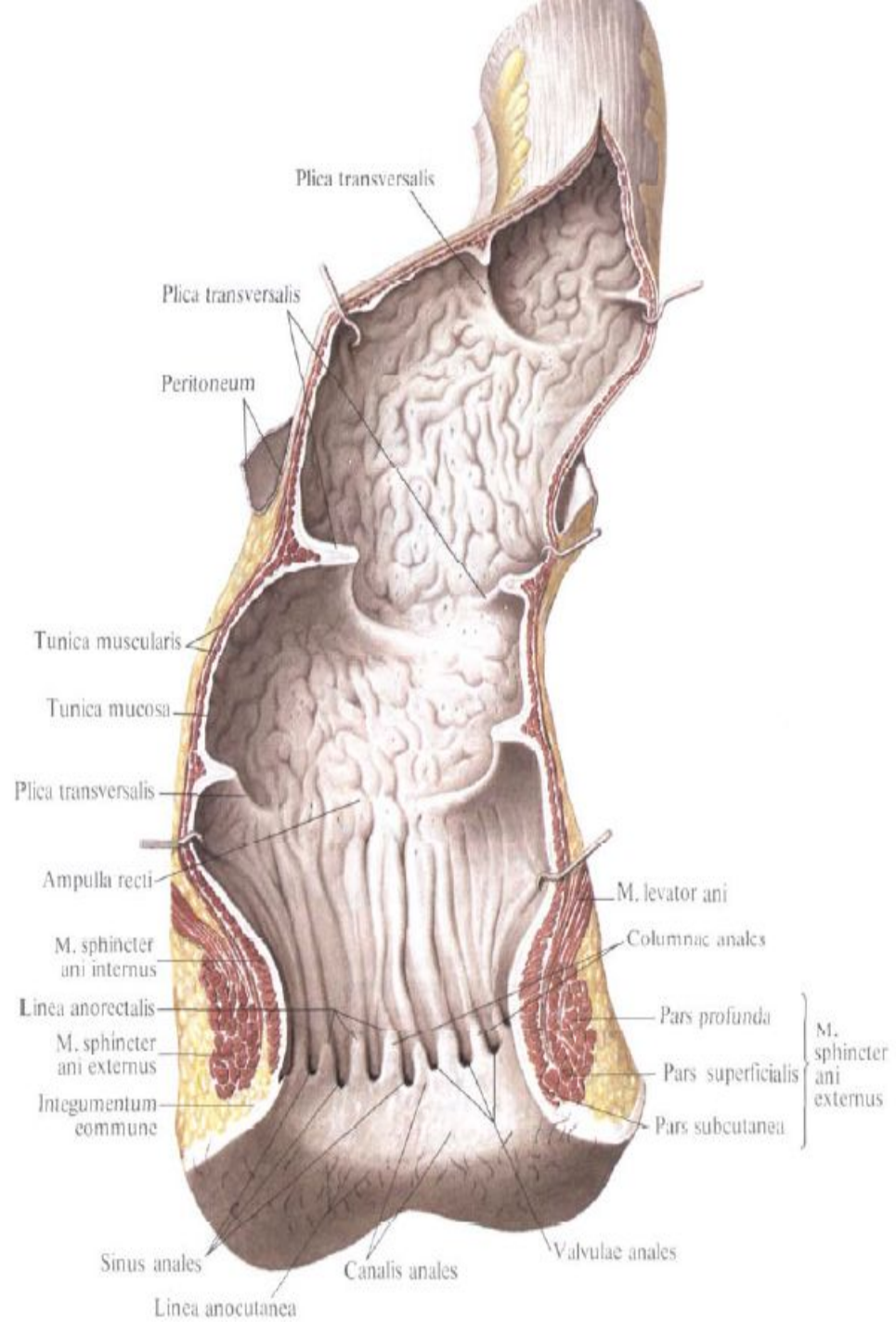

Занятие №5

Функциональная анатомия печени и
поджелудочной железы.

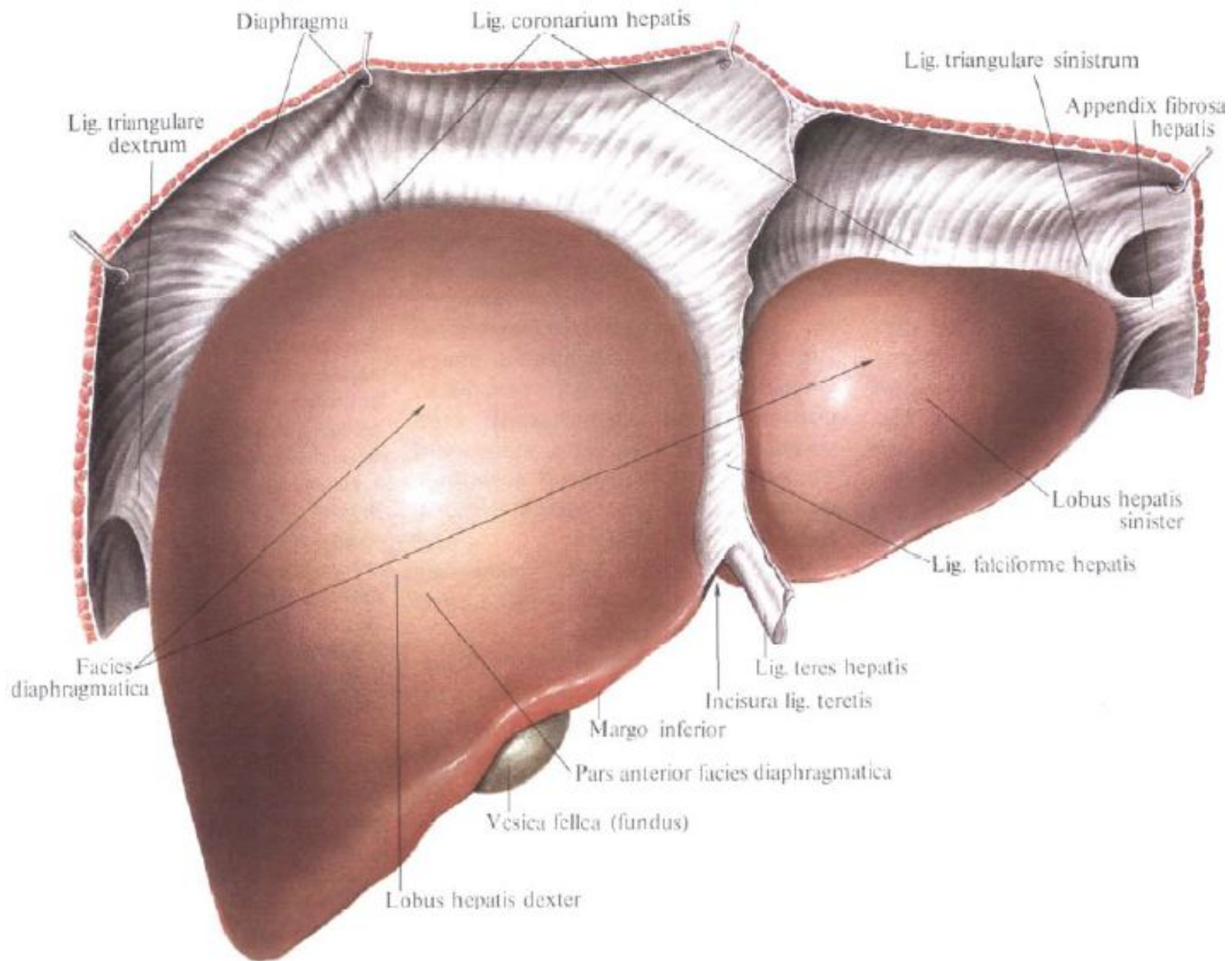

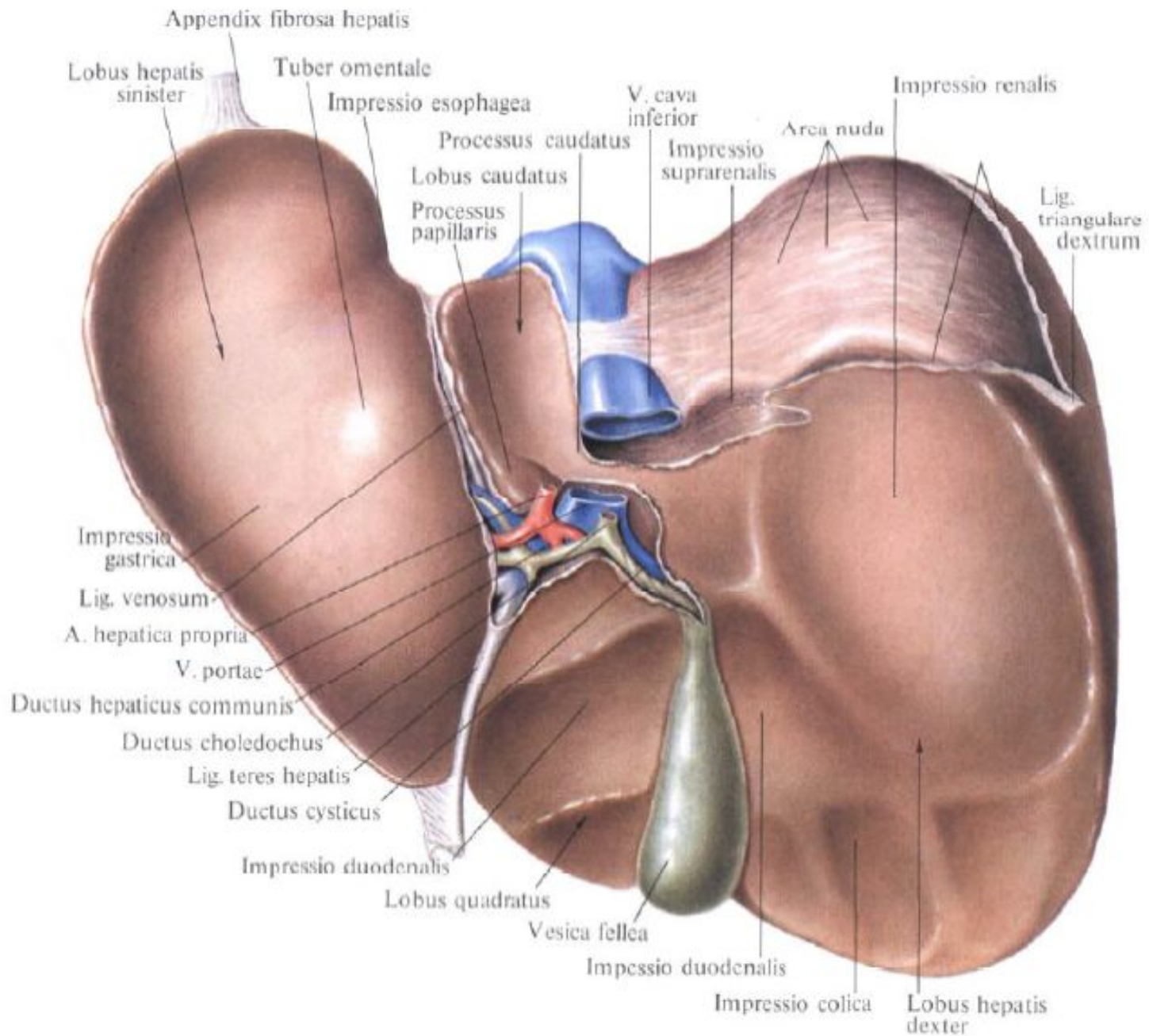

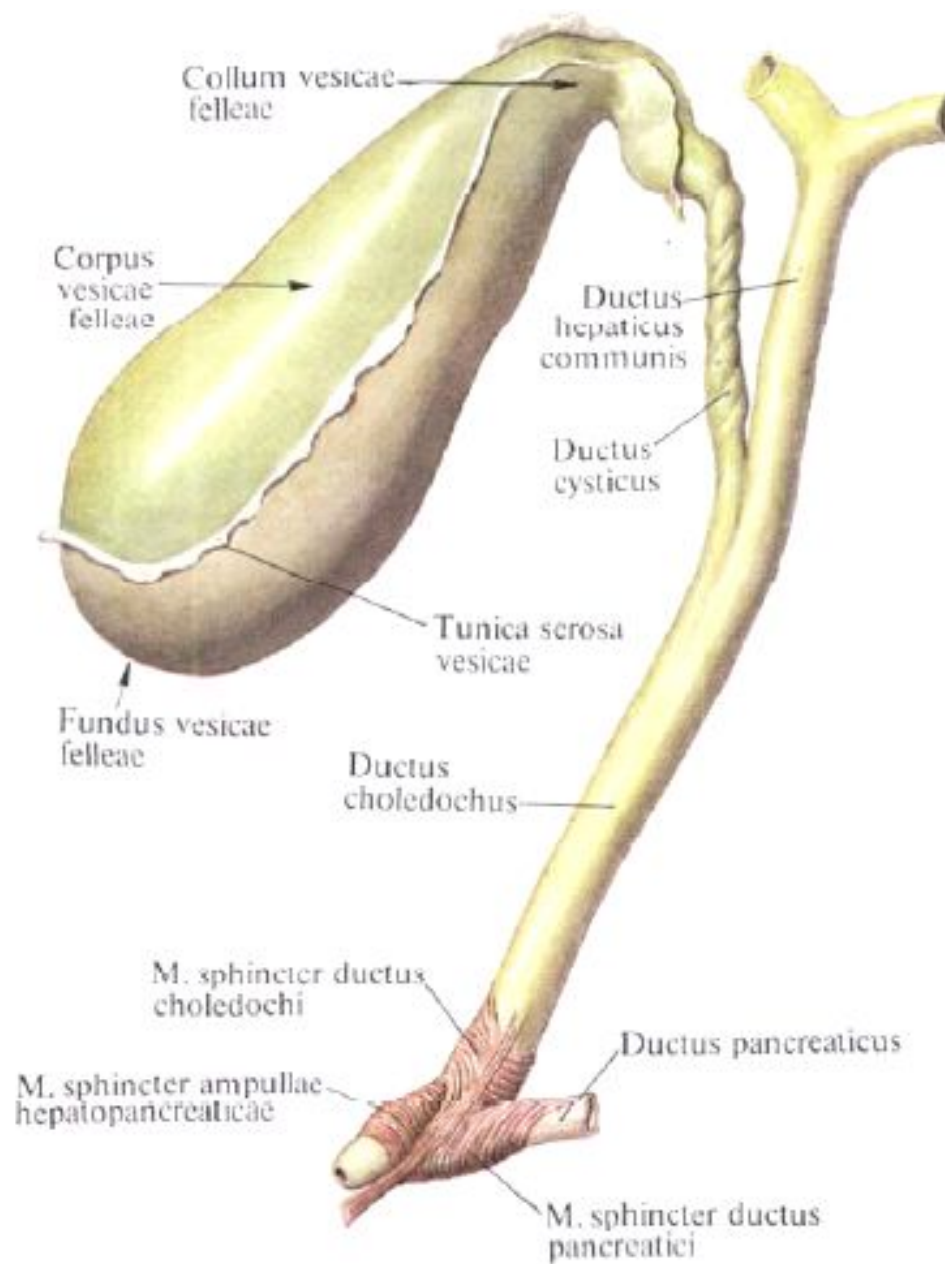

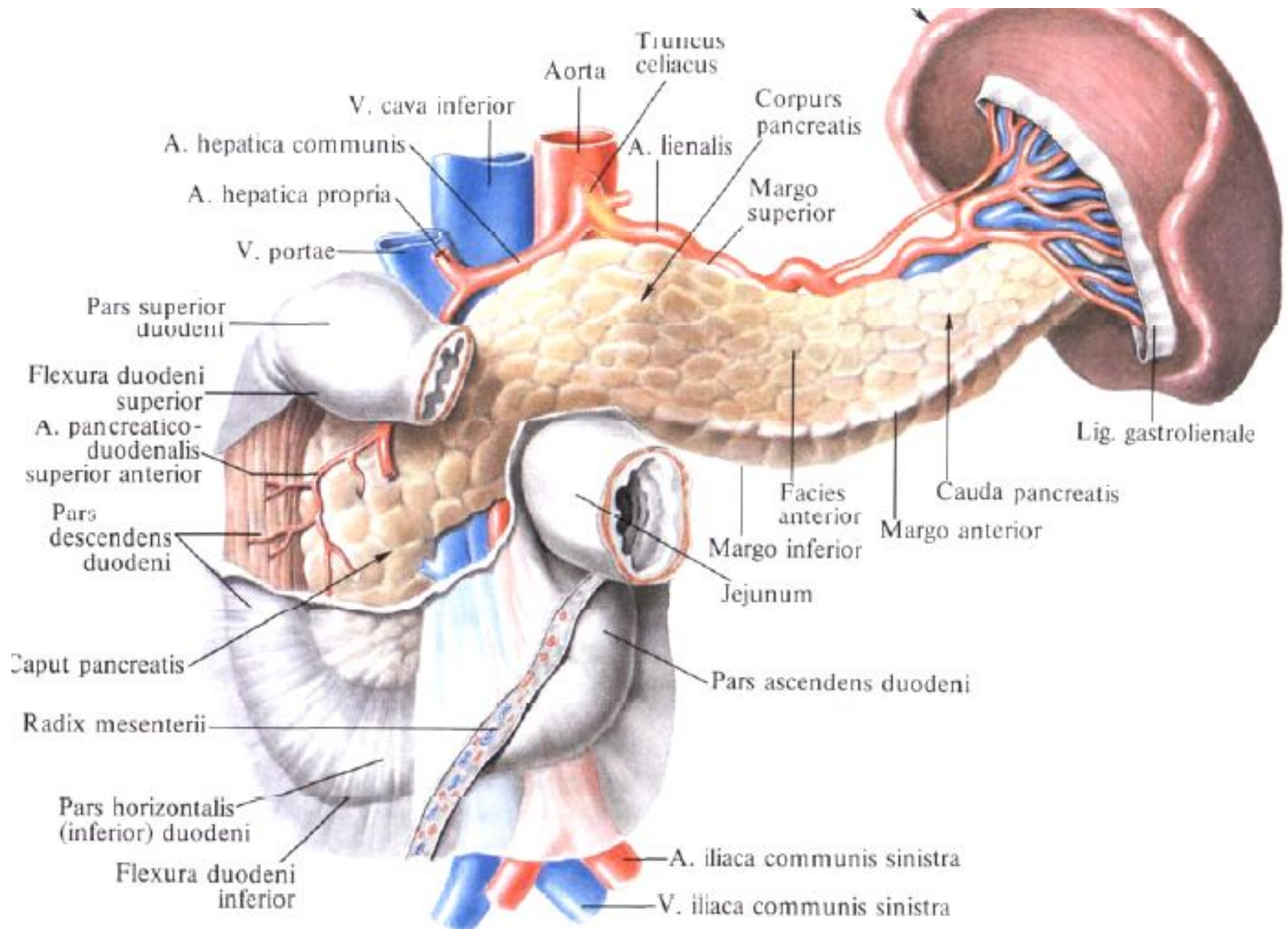

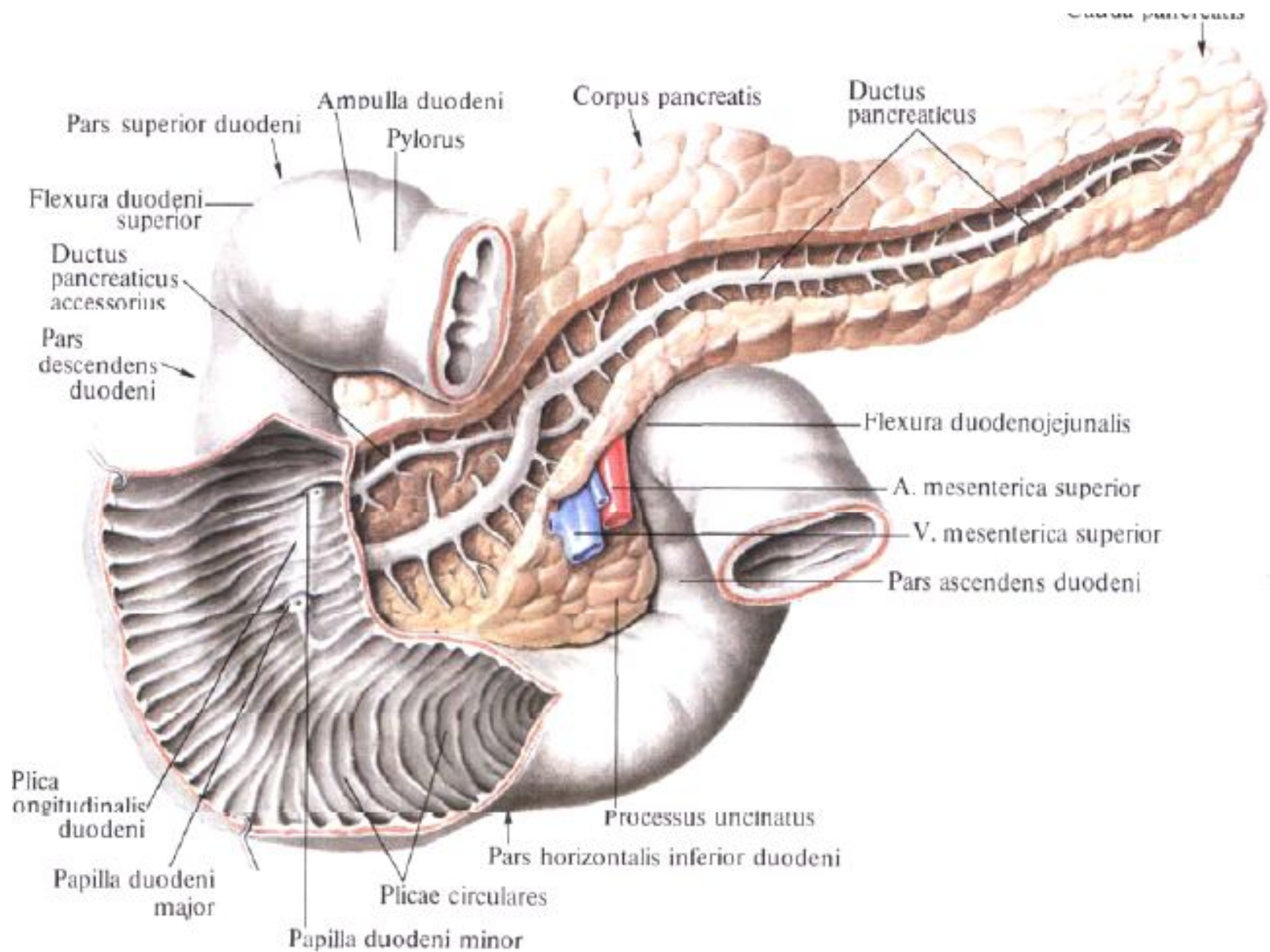

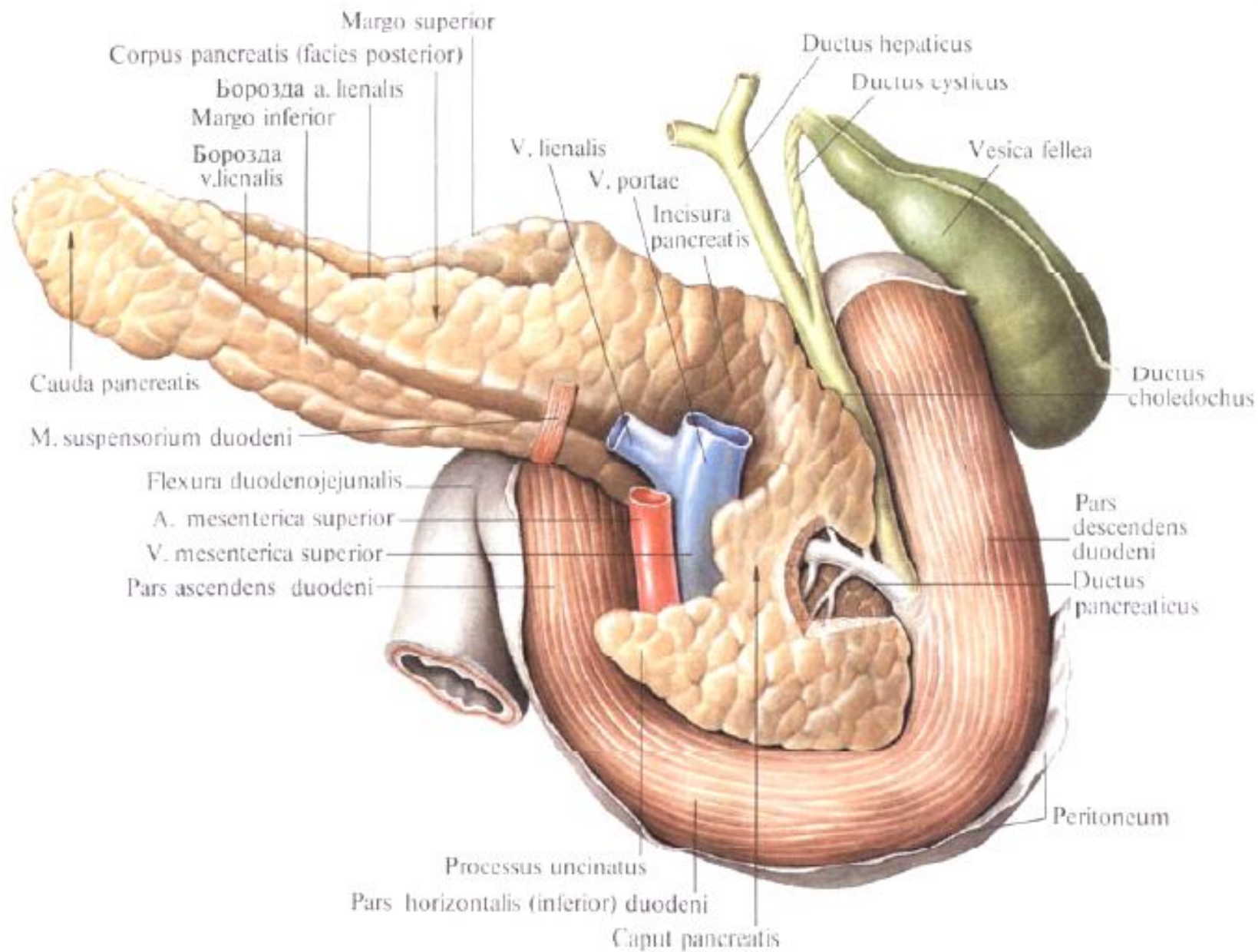

Занятие №6

Брюшина. Производные брюшины.
Топография брюшины верхнего этажа
брюшной полости.





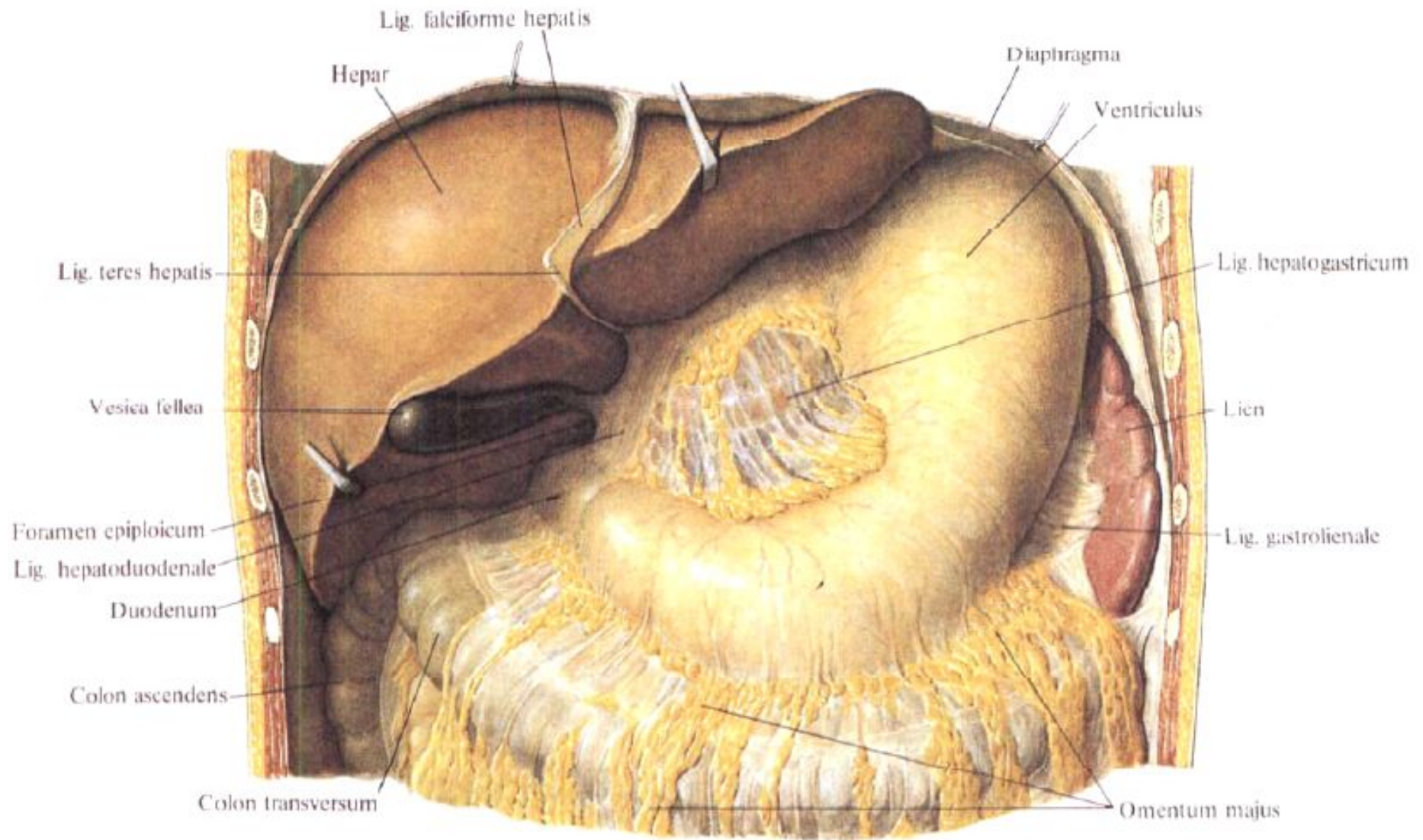

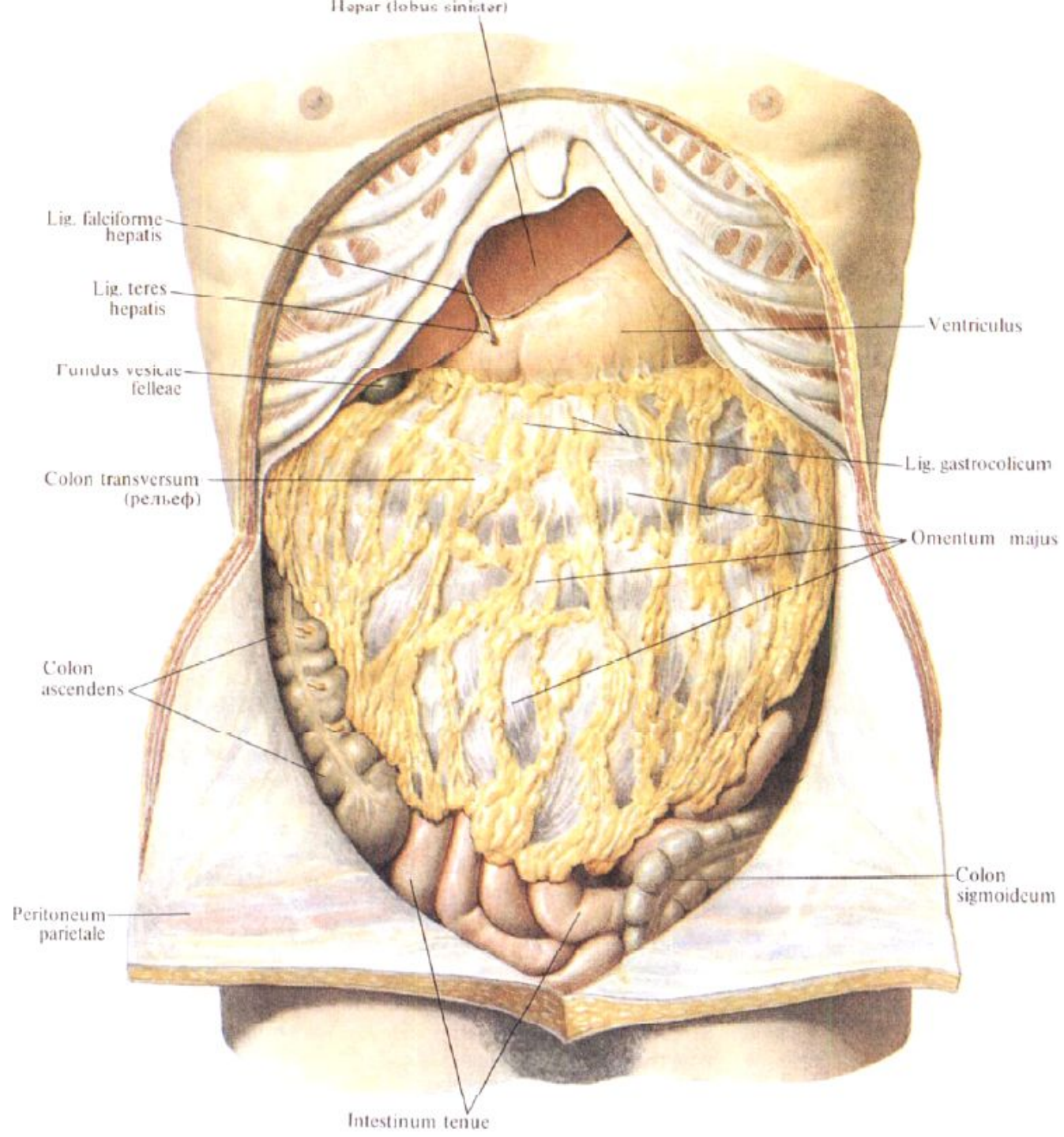

Занятие №7

Топография брюшины среднего и нижнего
этажа брюшной полости.

