

Остеология

Занятие №1

Анатомическая номенклатура.

Плоскости, оси тела.

Позвоночный столб, его отделы.

Строение позвонка. Особенности
отдельных позвонков.



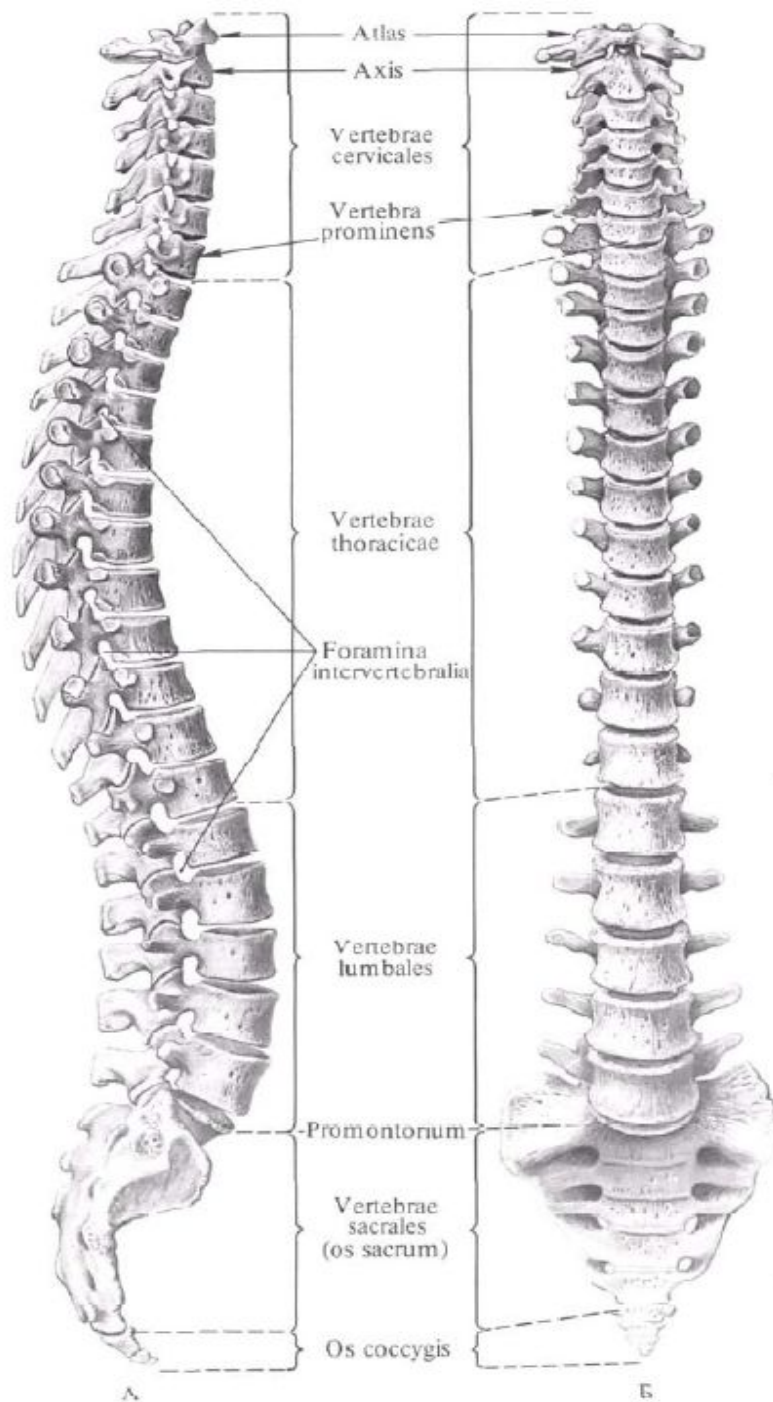

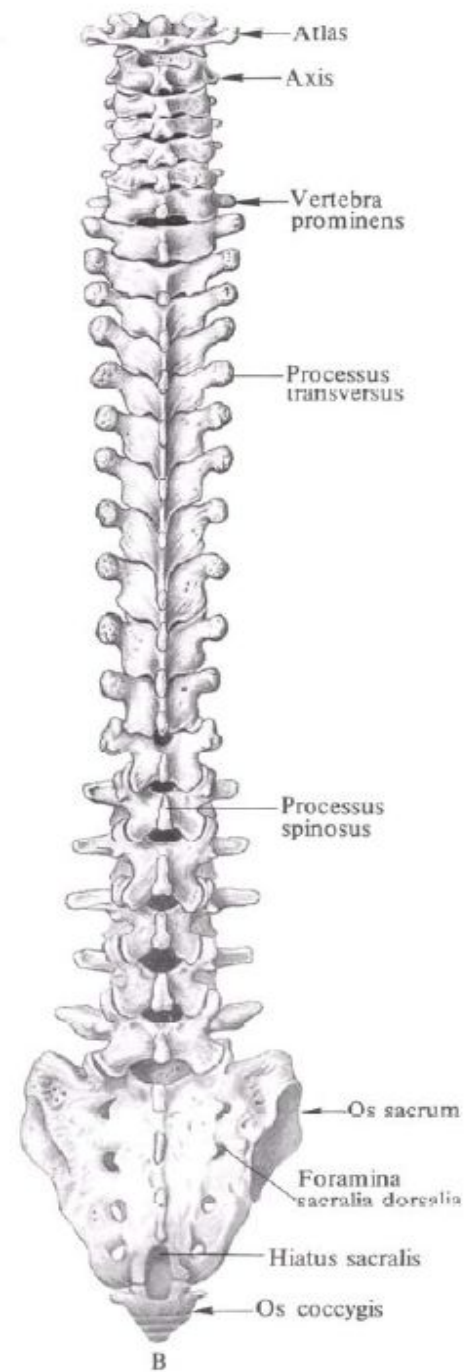

9

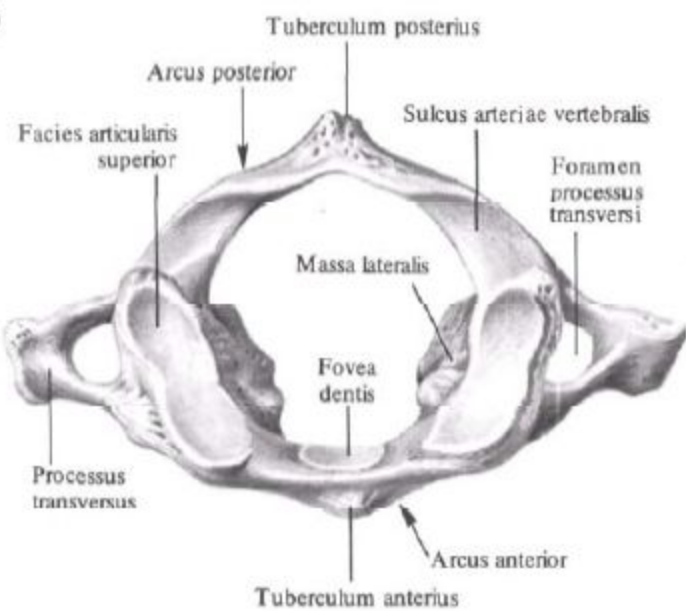

10

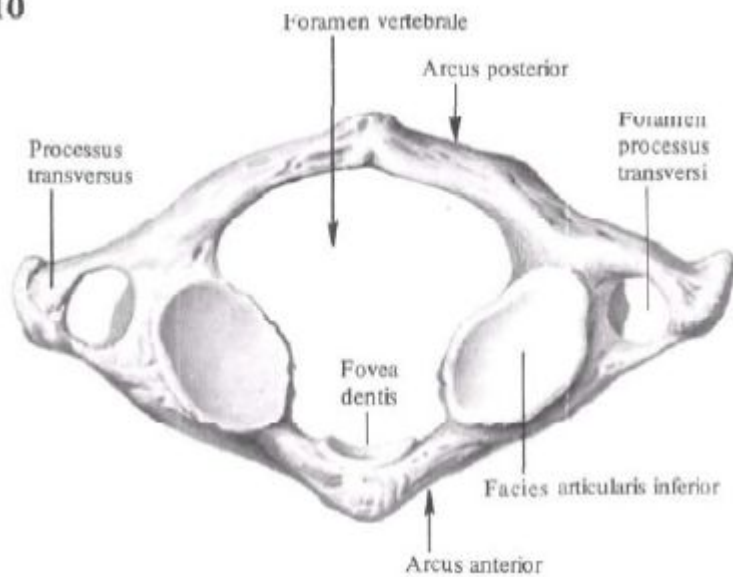

3

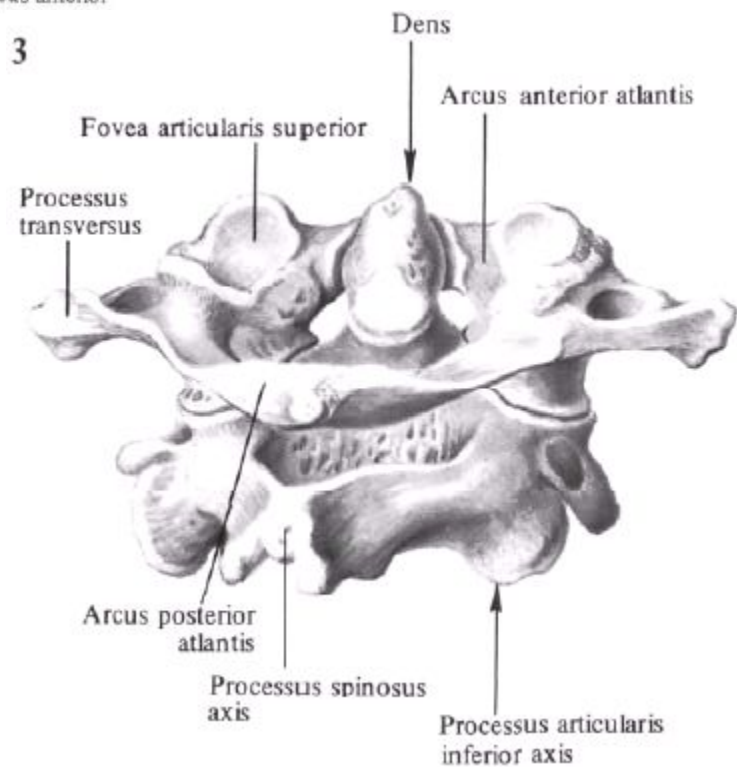

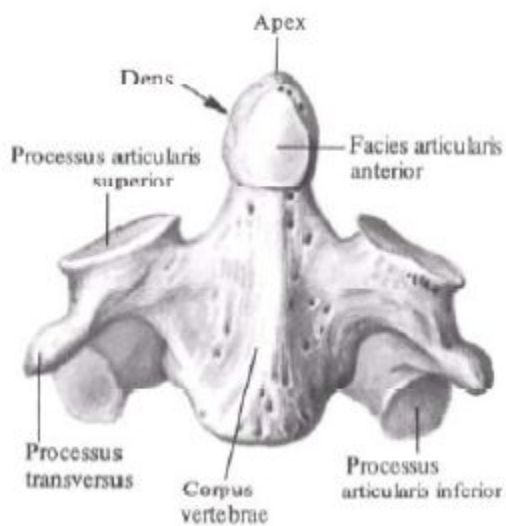

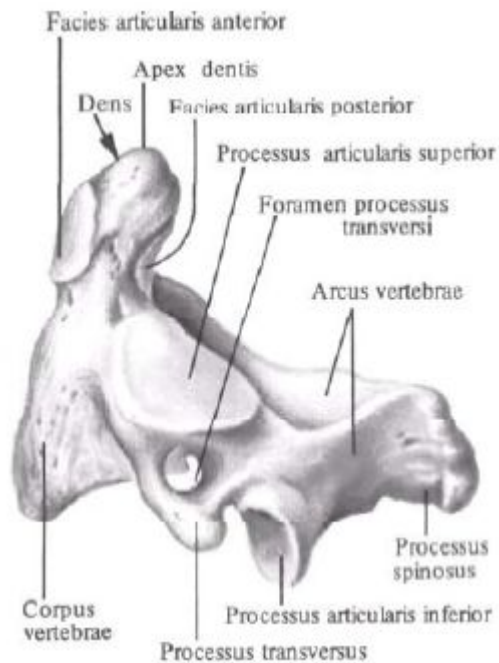

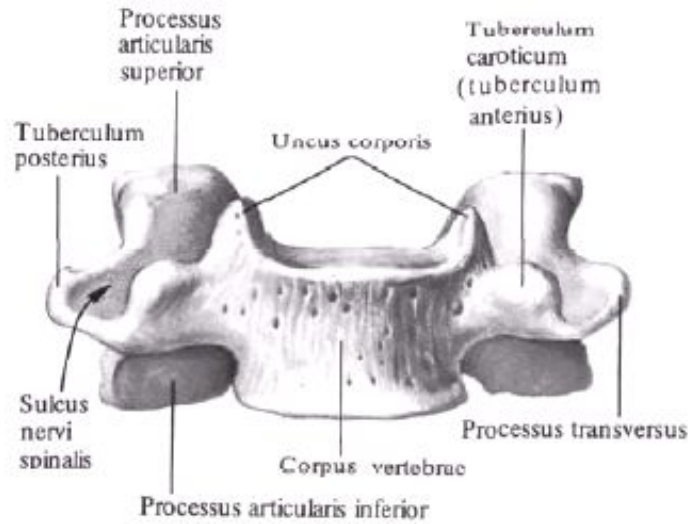

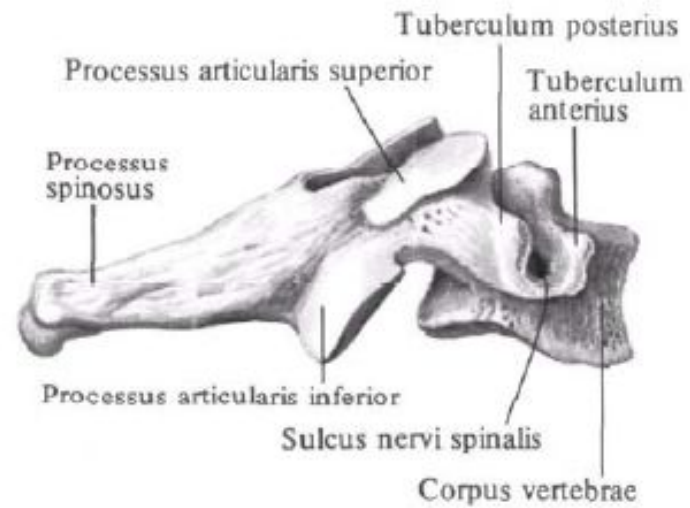

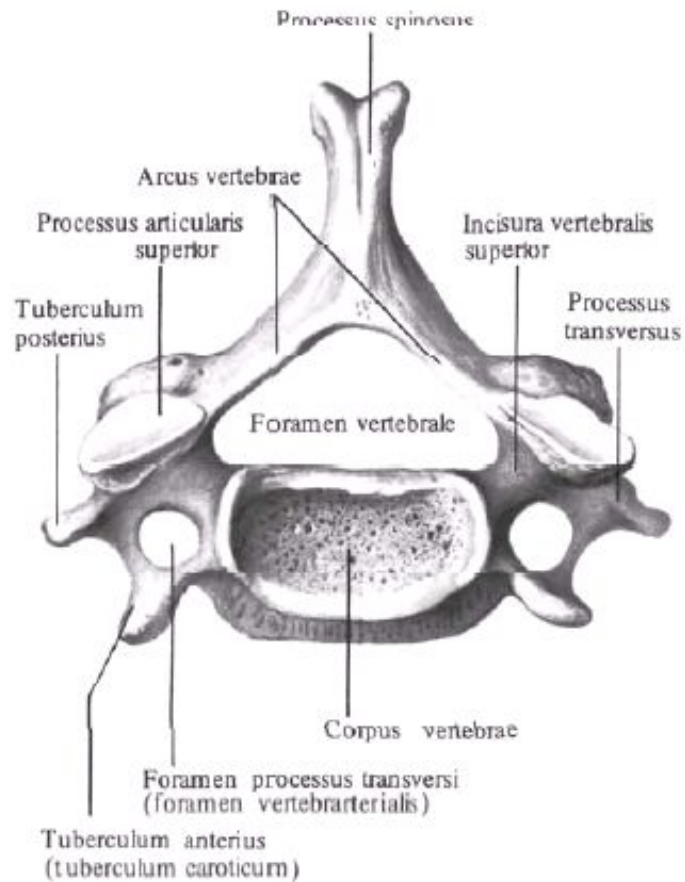

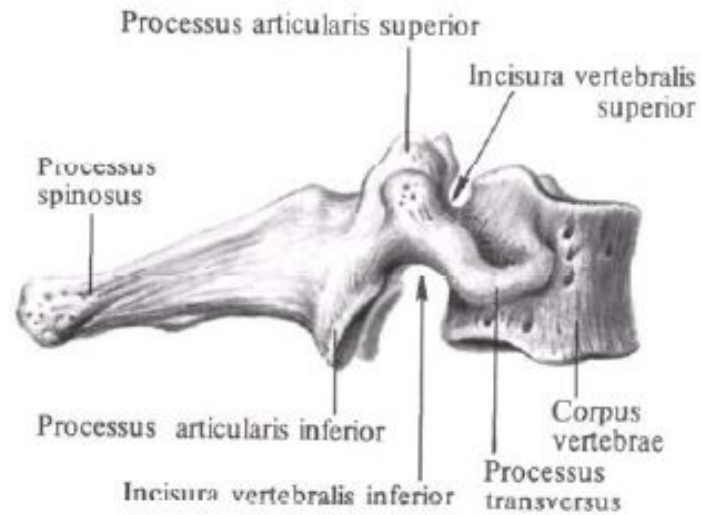

8

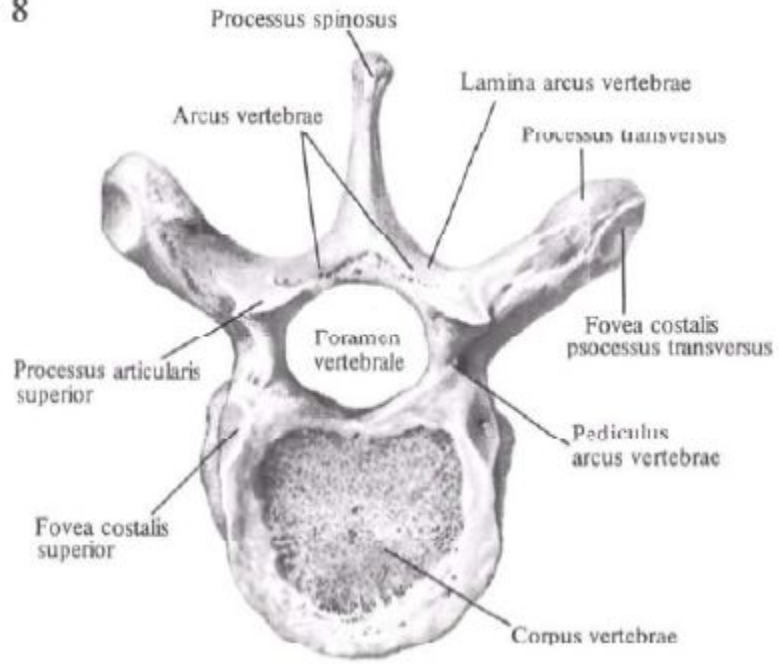

21



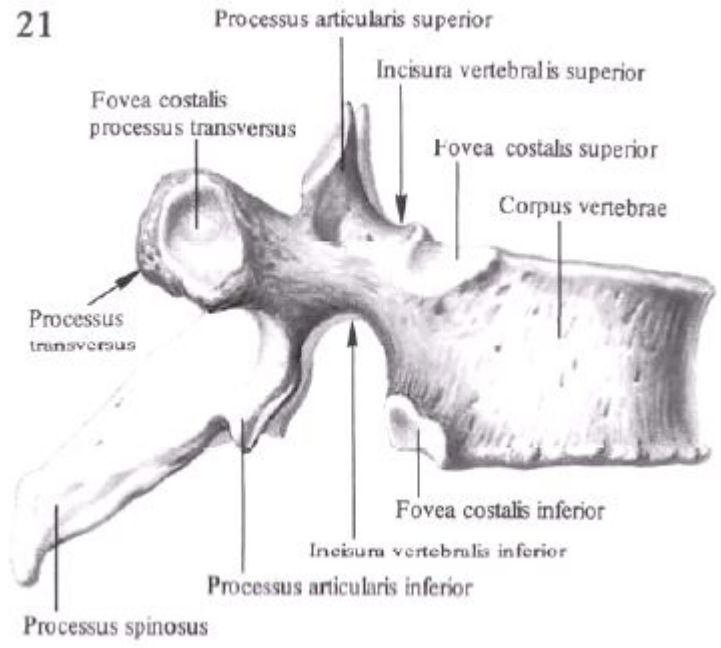

2

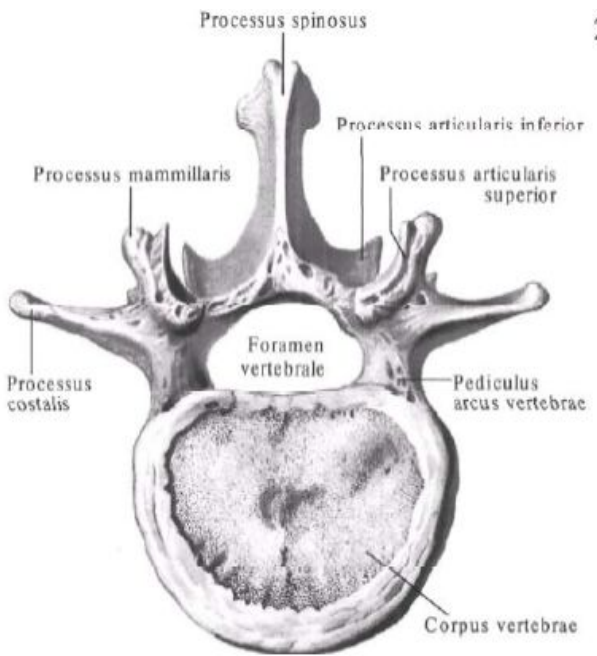

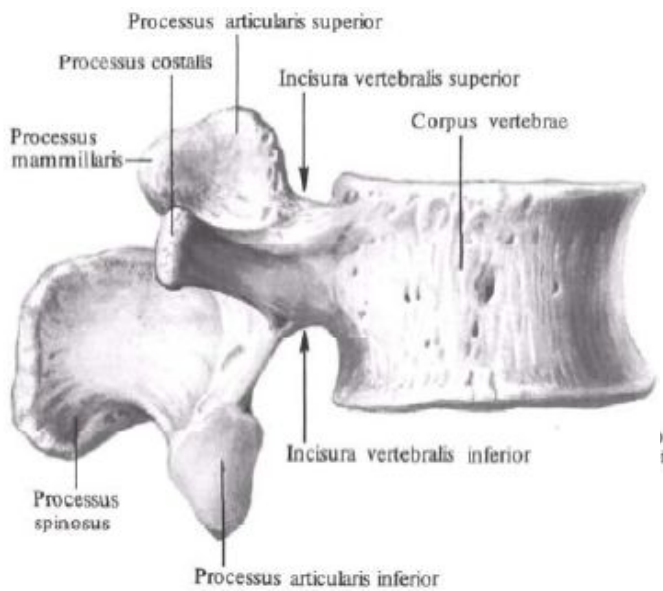

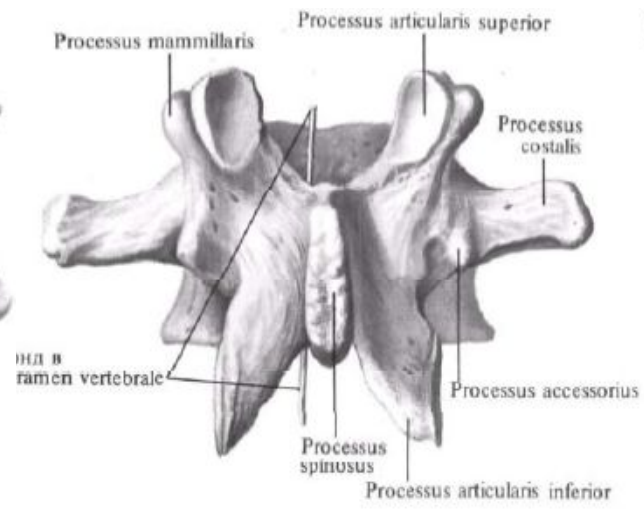

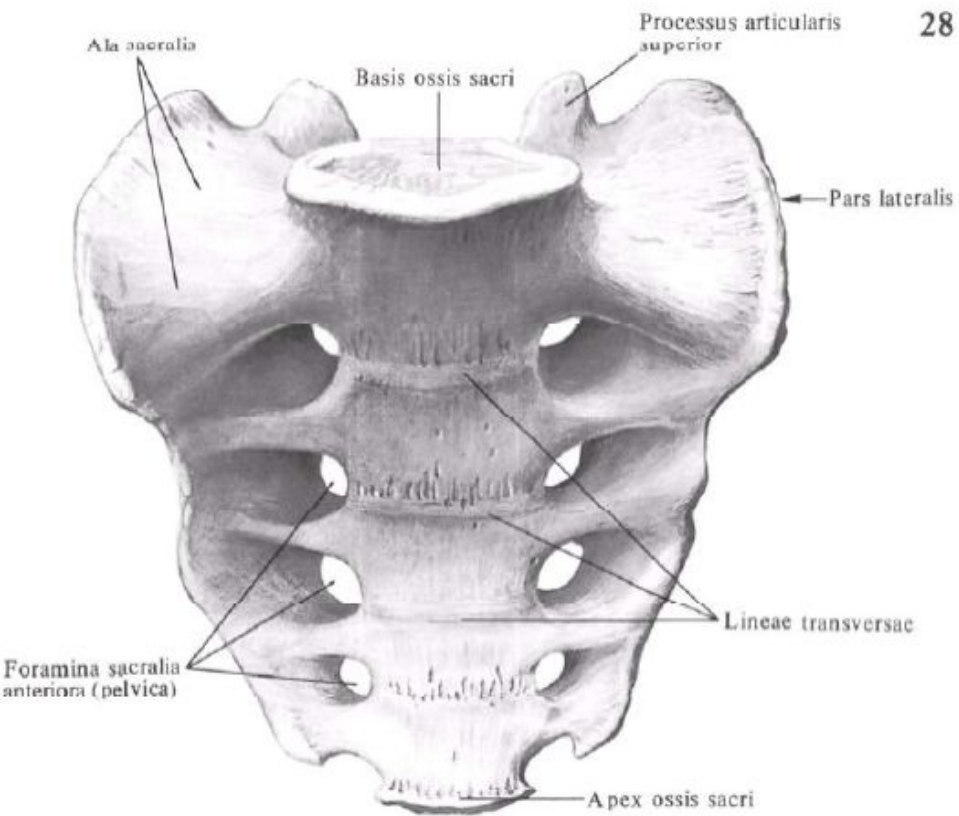

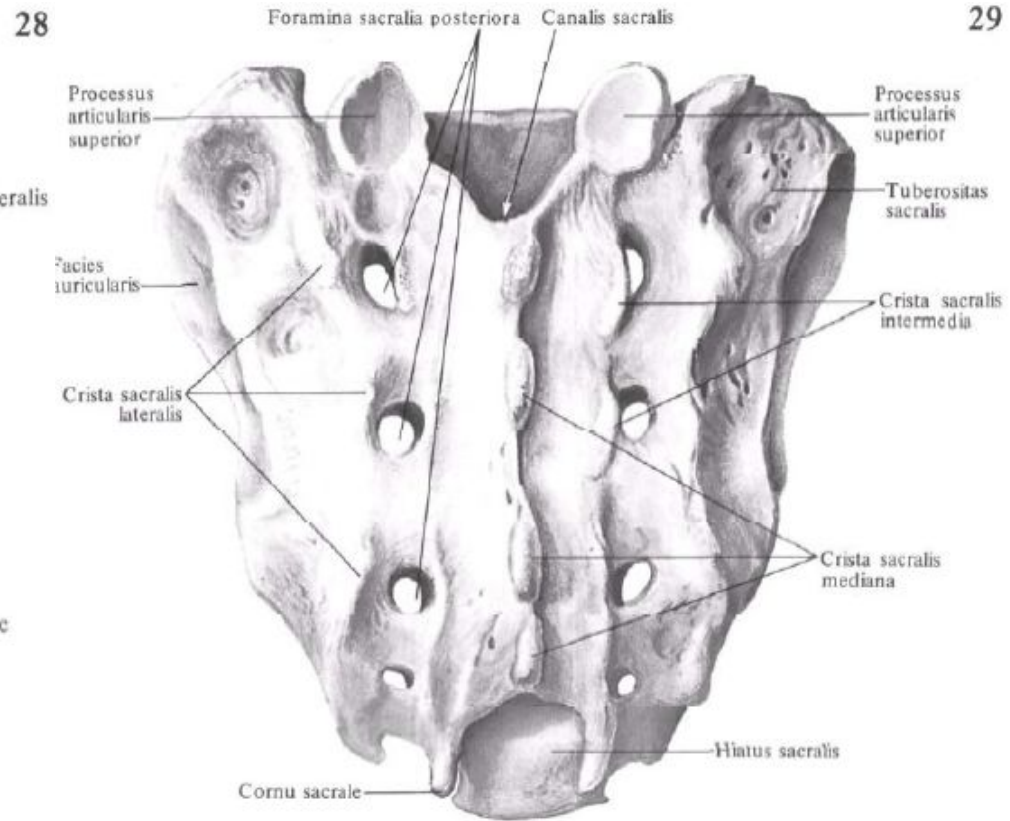

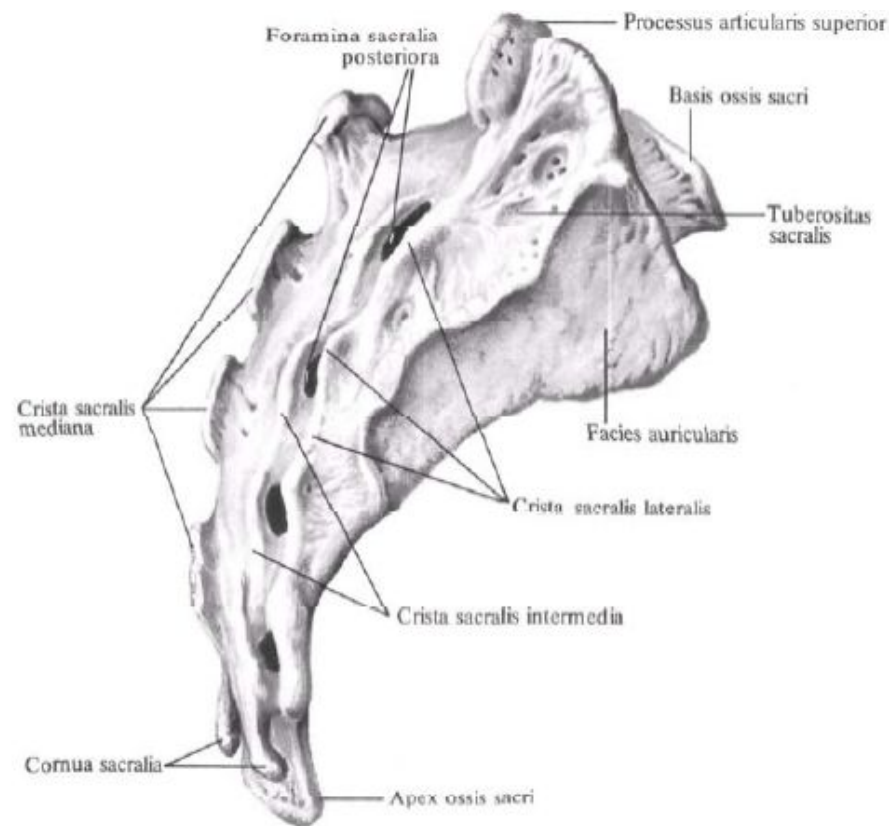

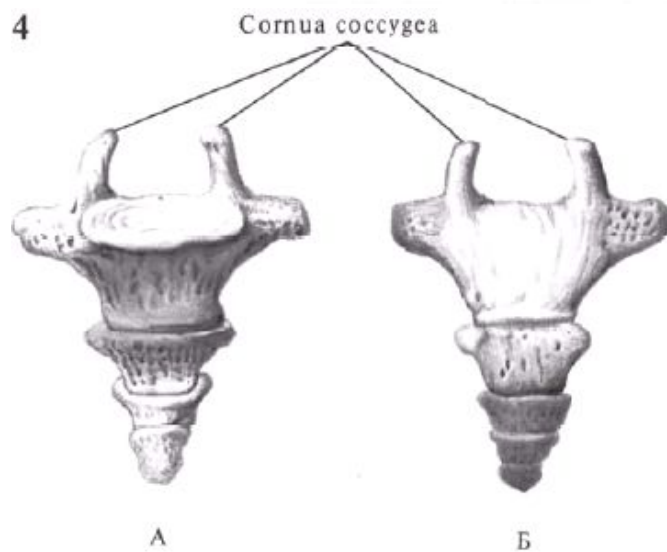

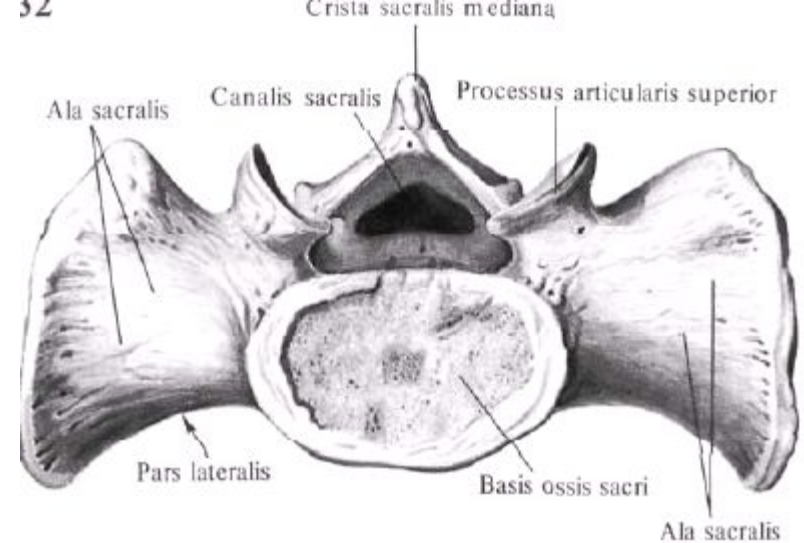

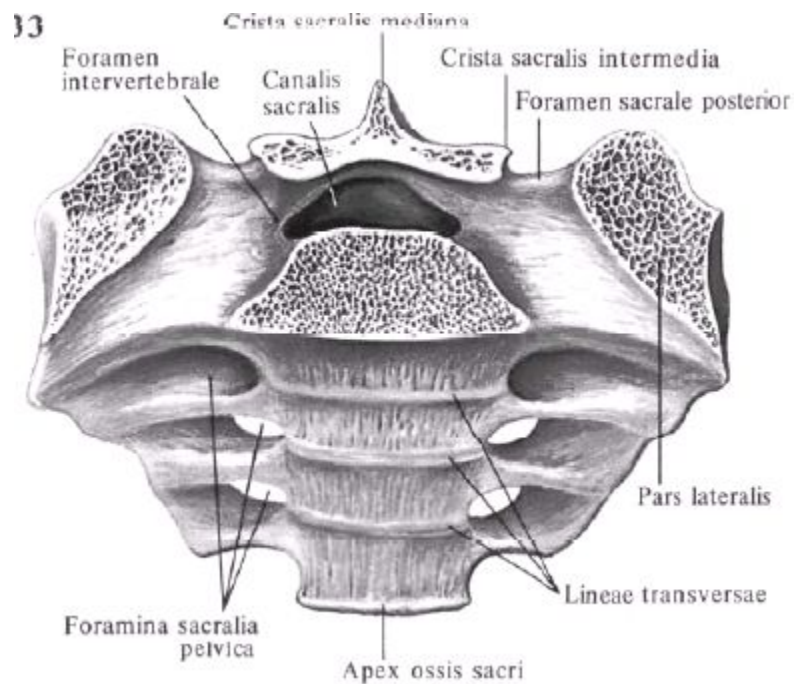

Занятие №2

Строение ребра. Грудная кость. Формы грудной клетки. Кости плечевого пояса ключицы, лопатки.

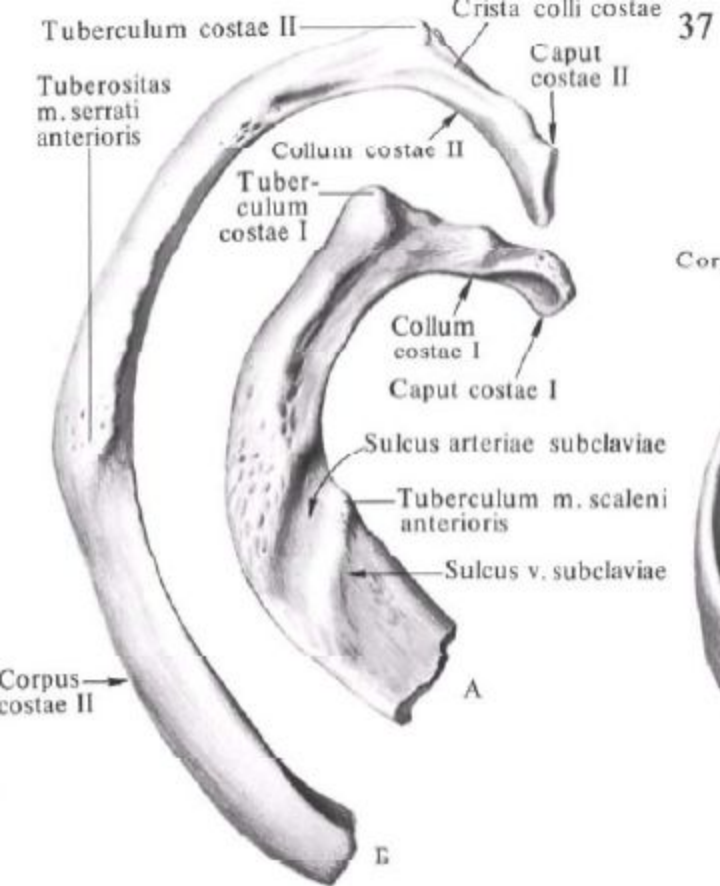

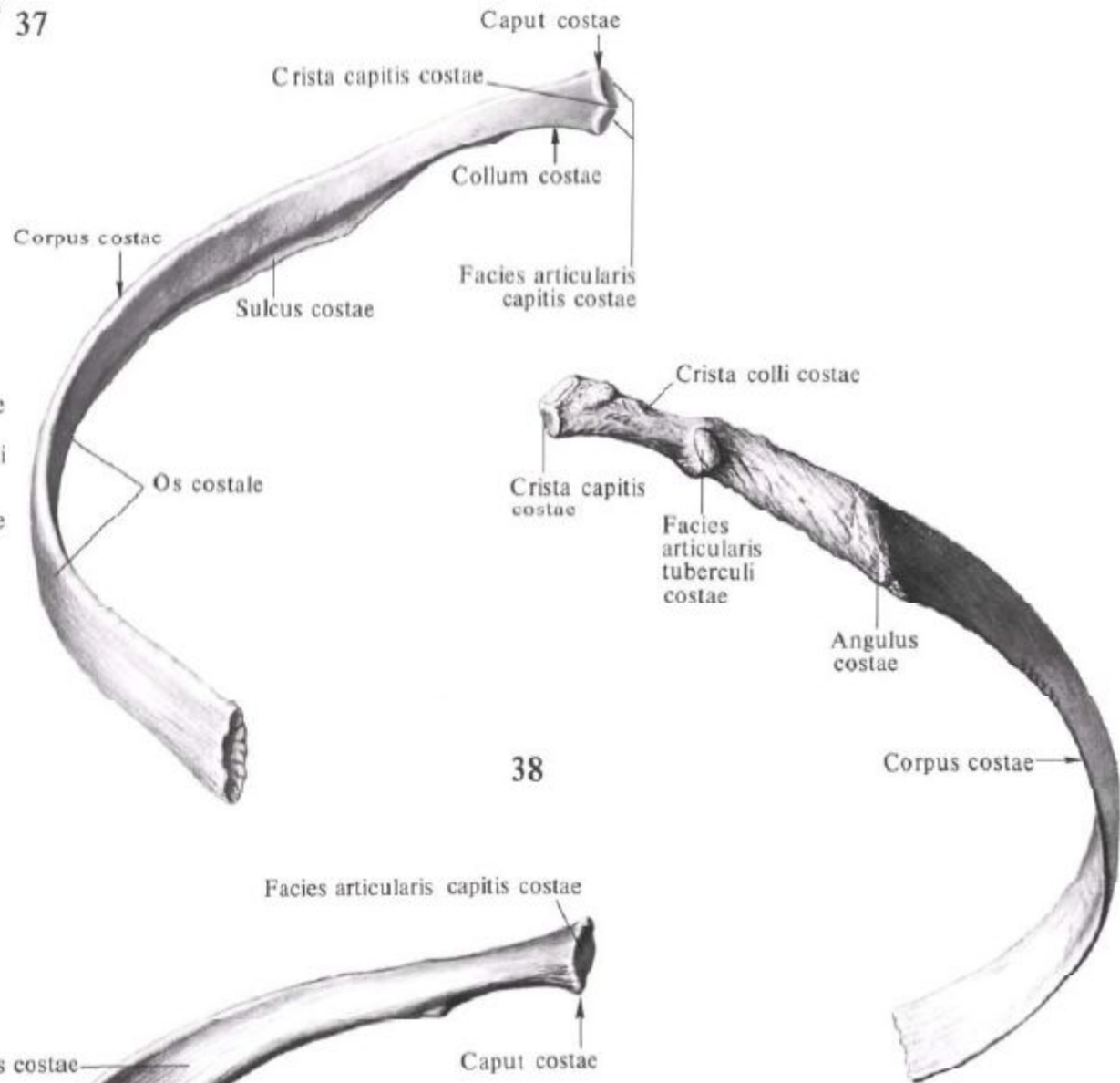

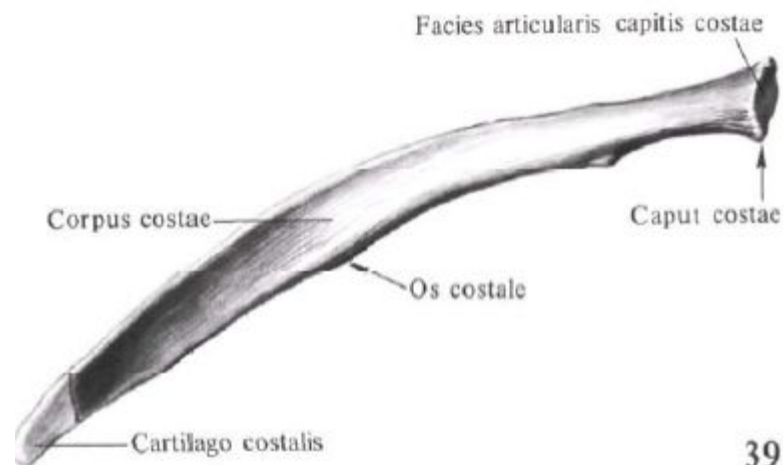

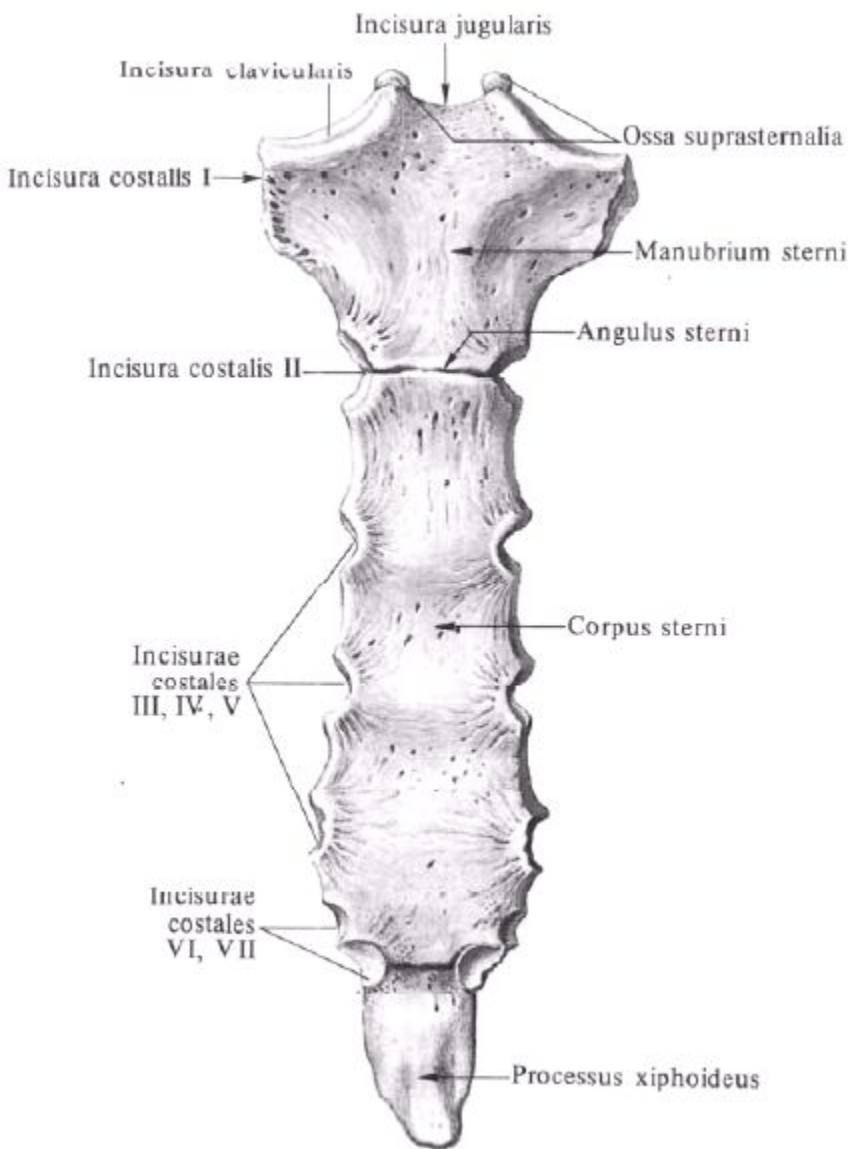

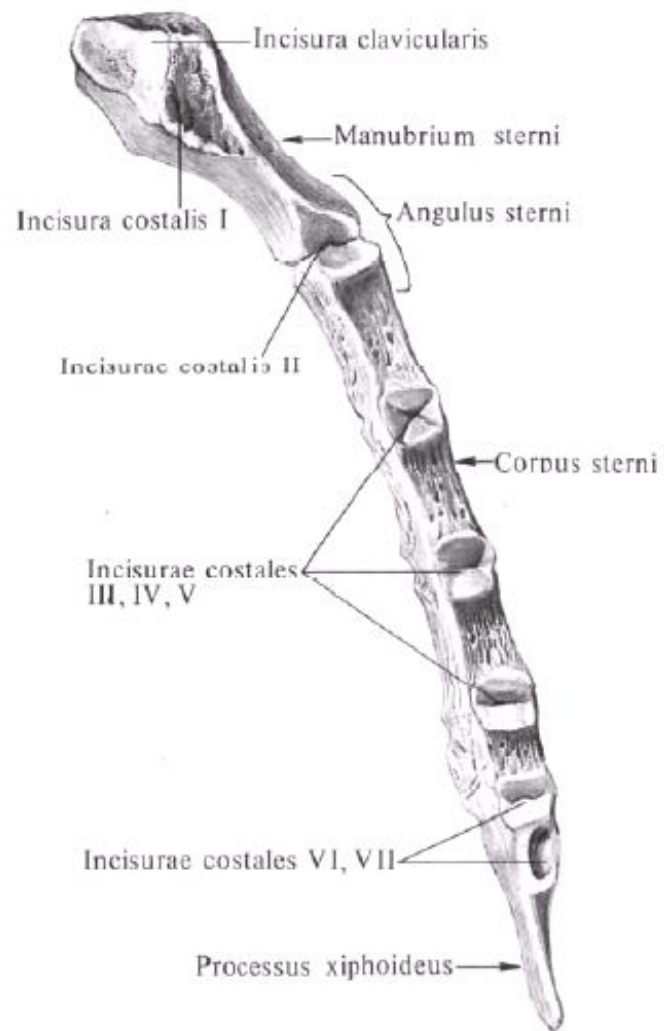

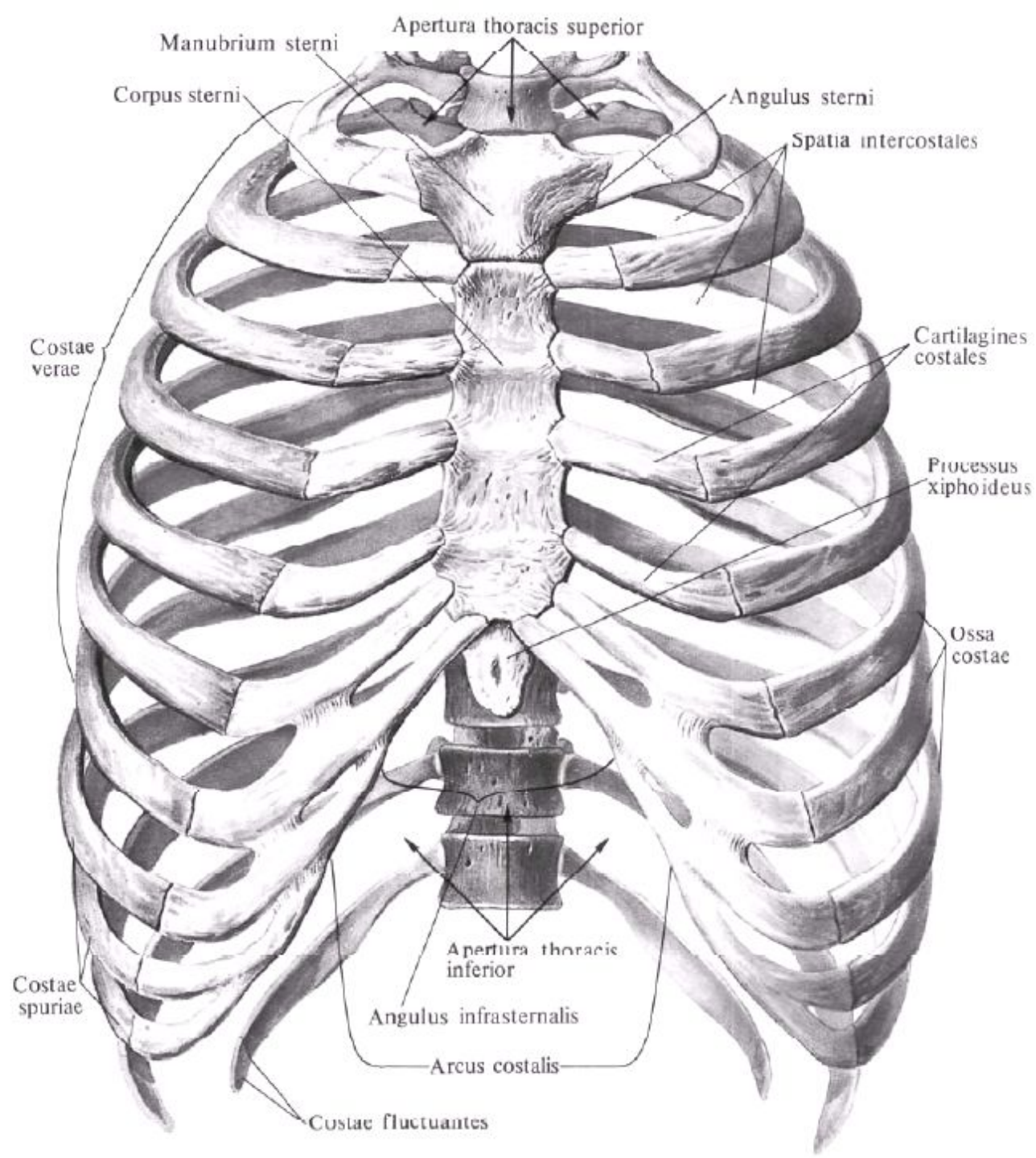

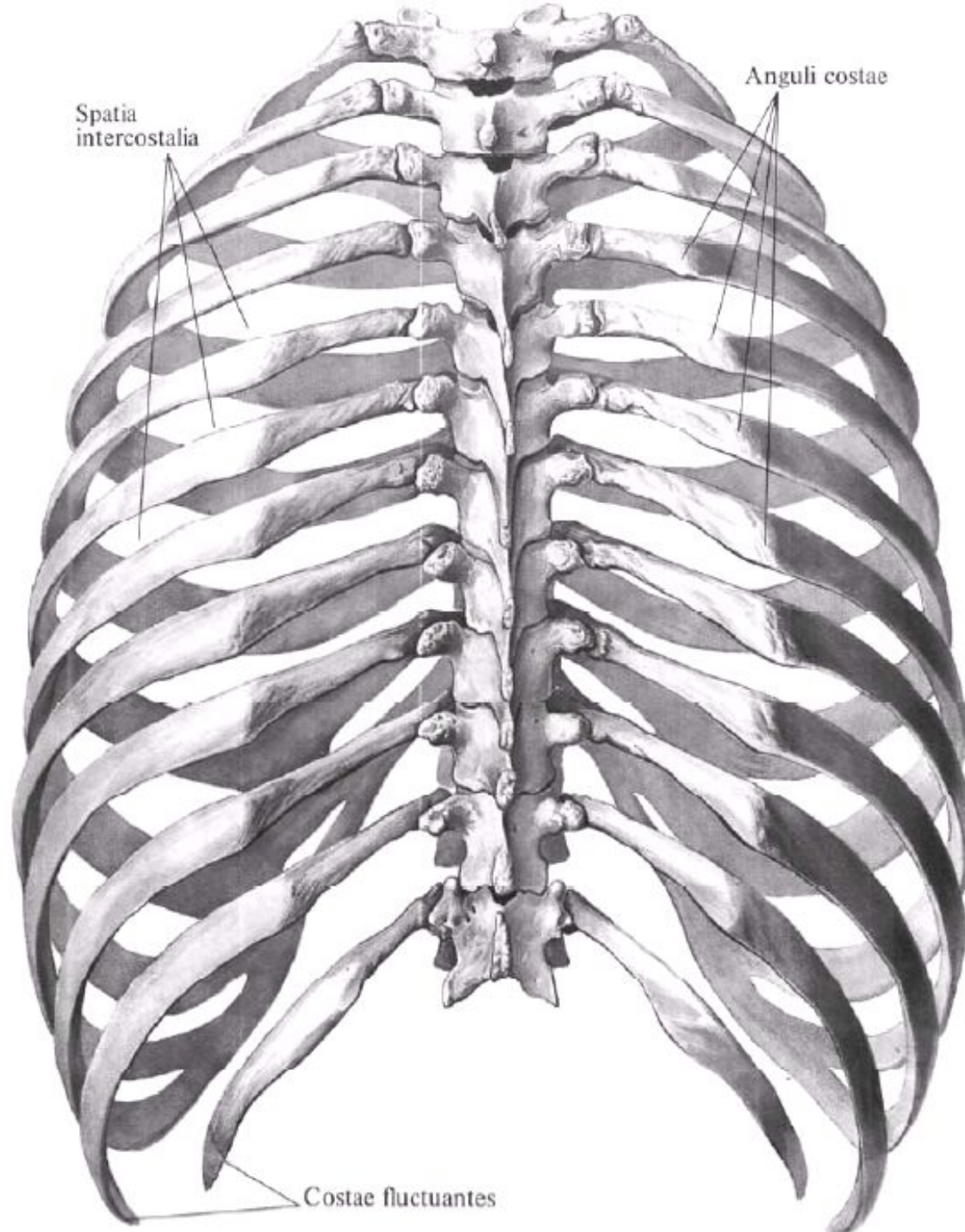

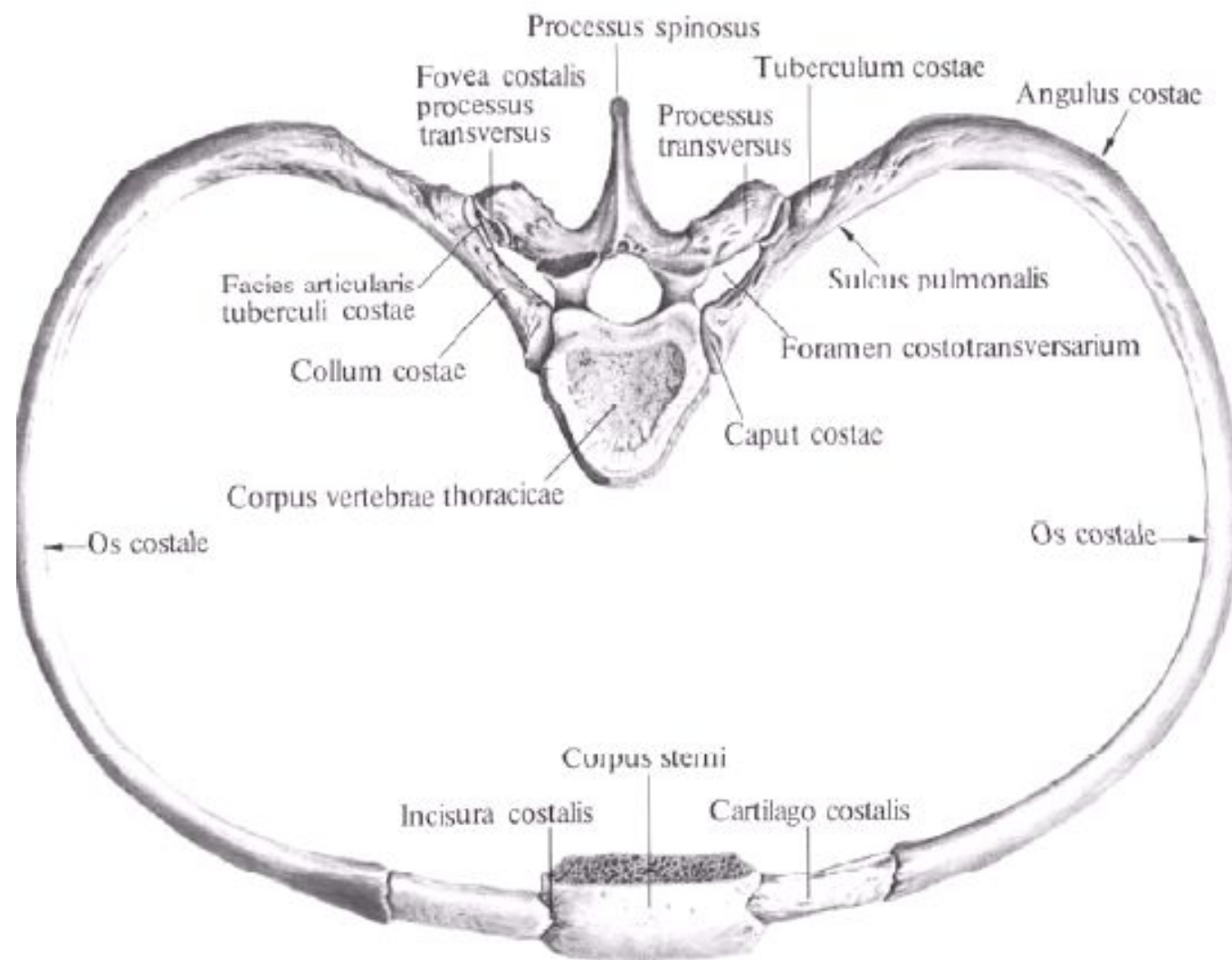

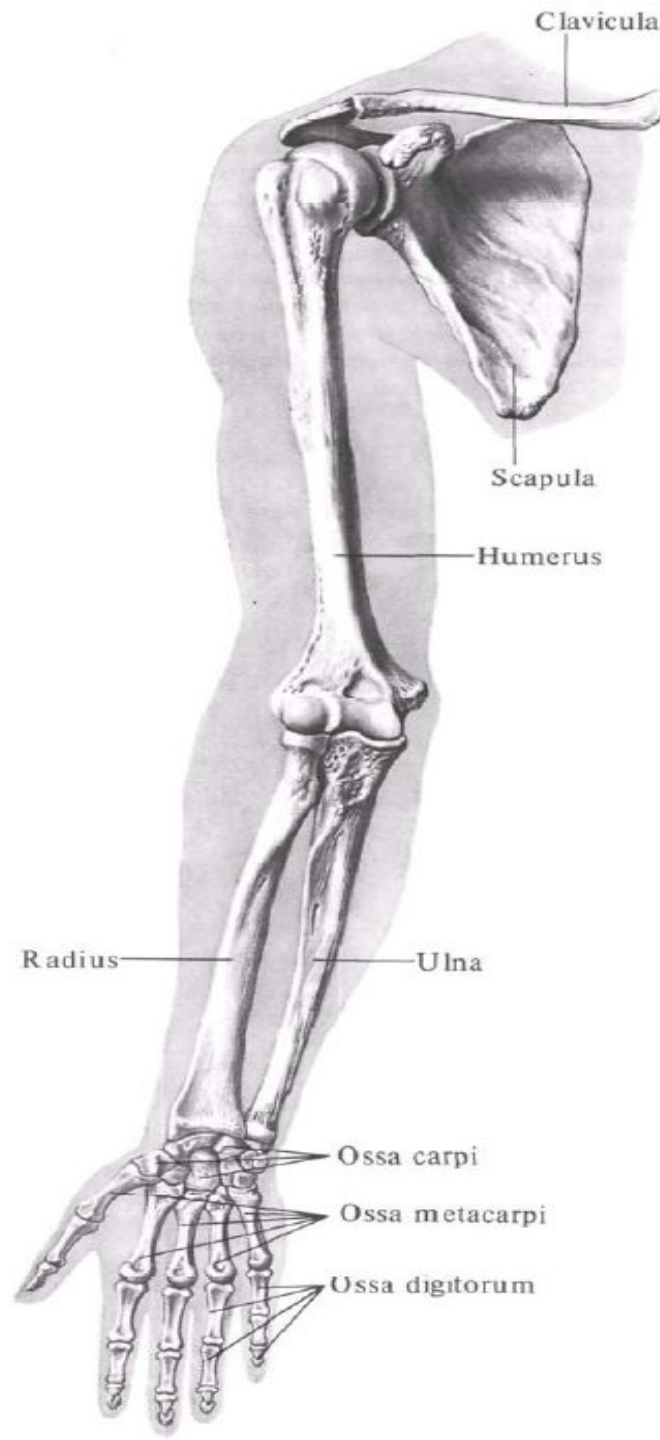

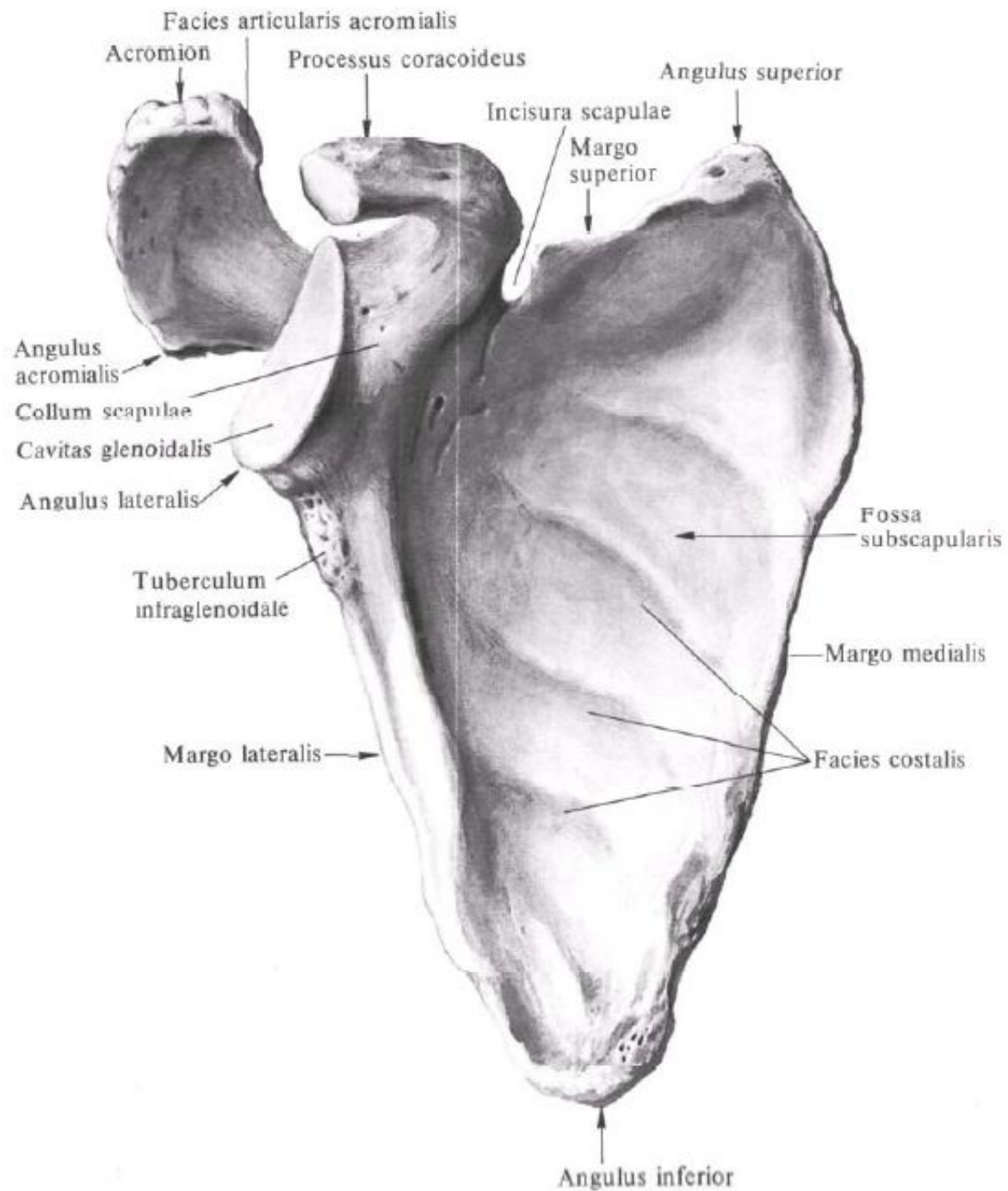

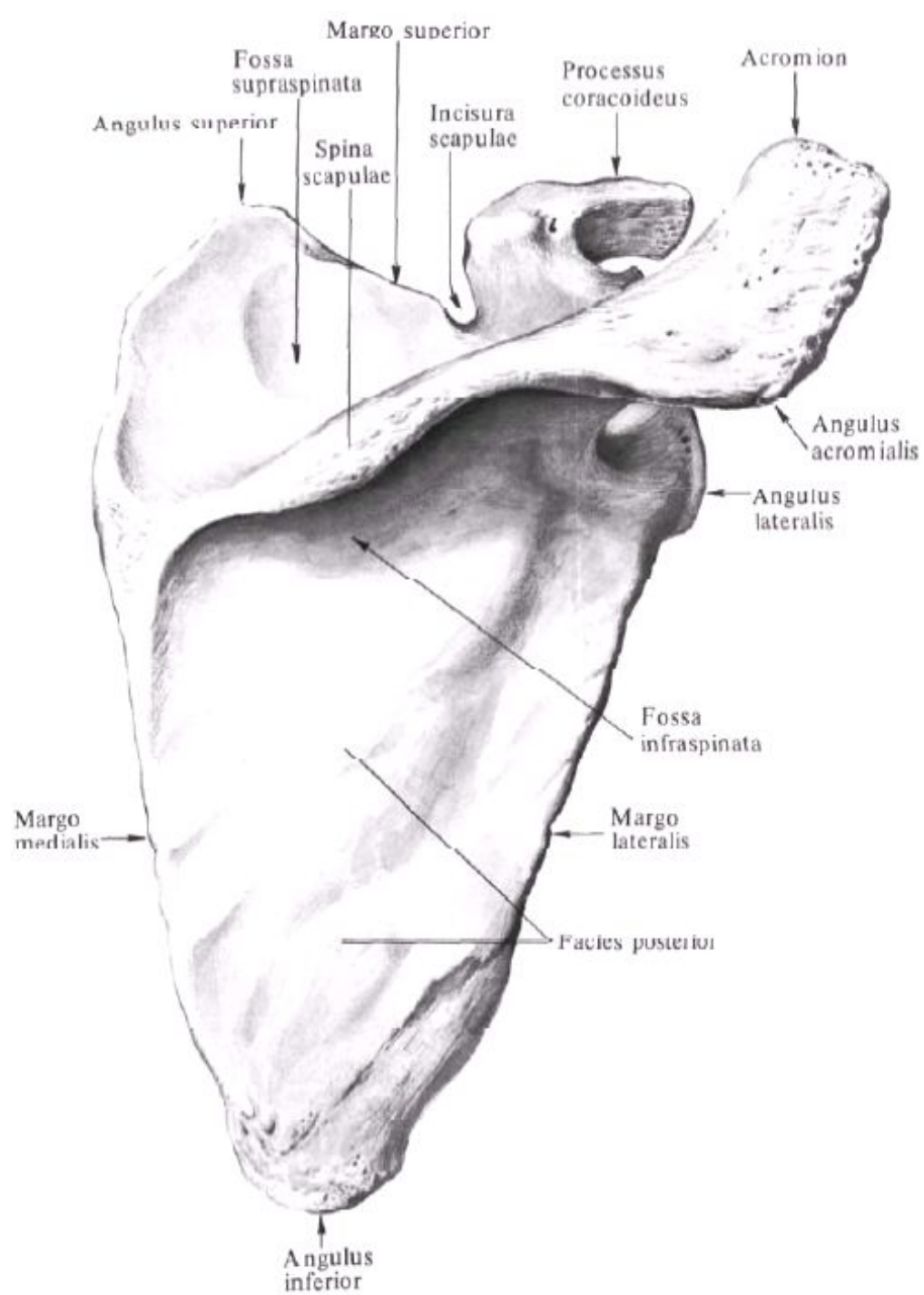

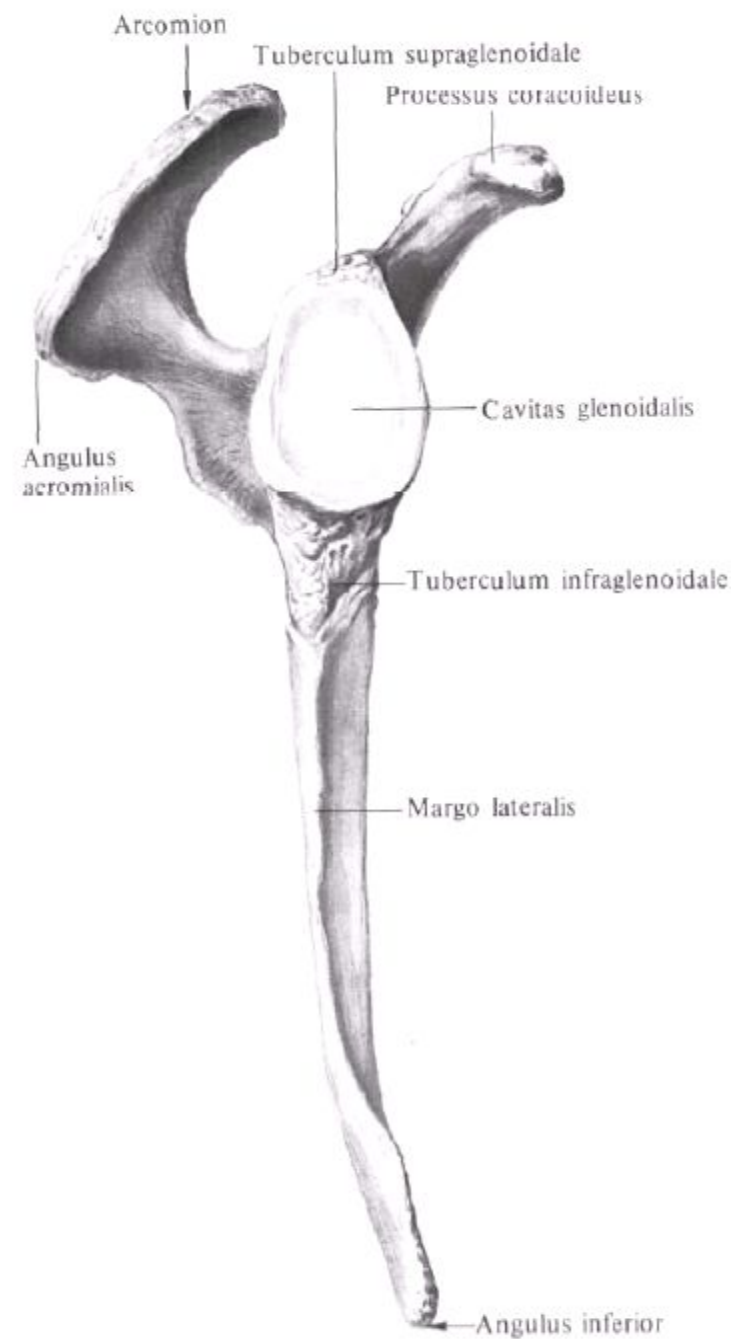

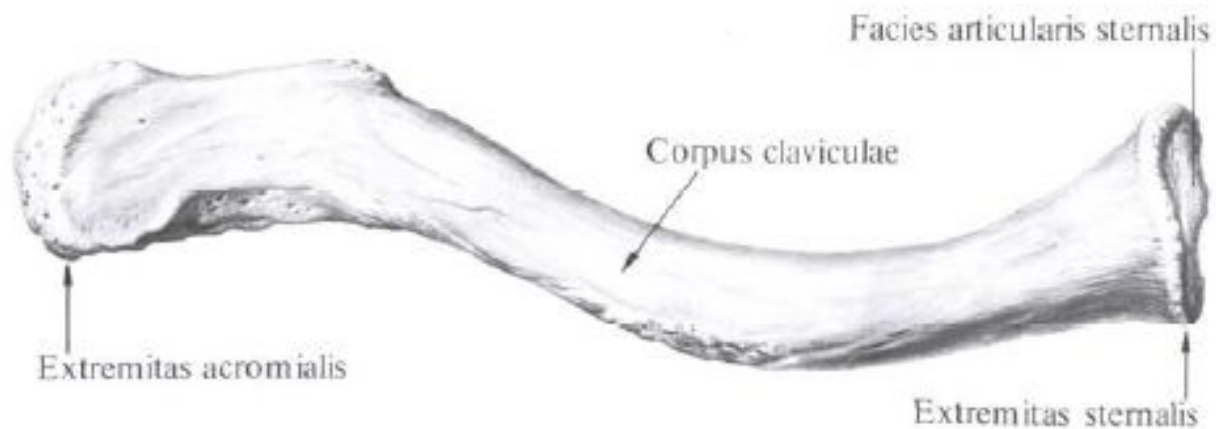

**Ключица, clavicula, правая;
вид сверху.**

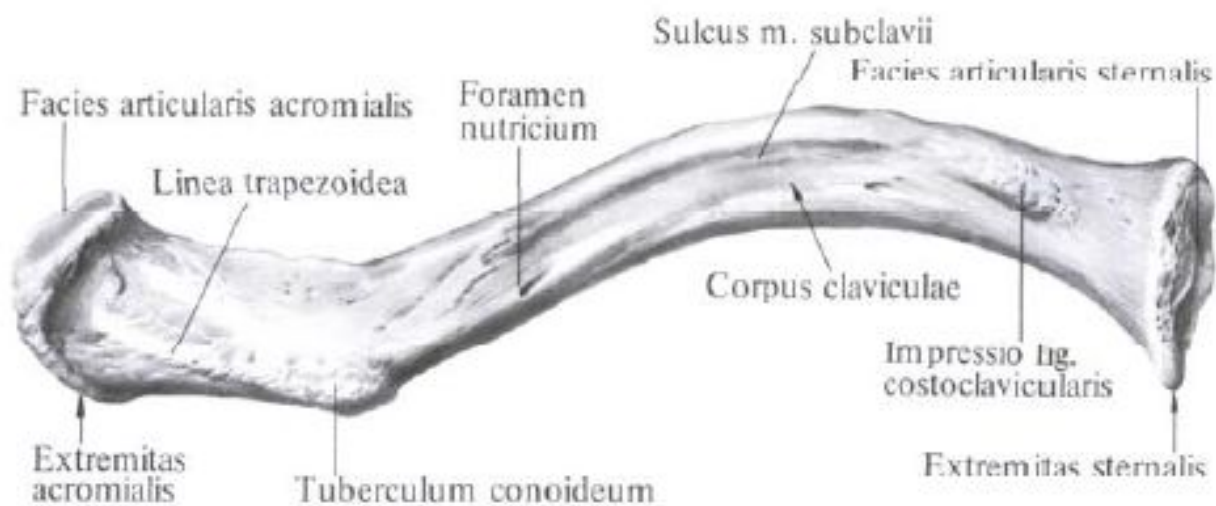

**Ключица, clavicula, правая;
вид снизу.**

Занятие №3

Кости свободной верхней конечности: плечевая кость, кости предплечья и кисти.

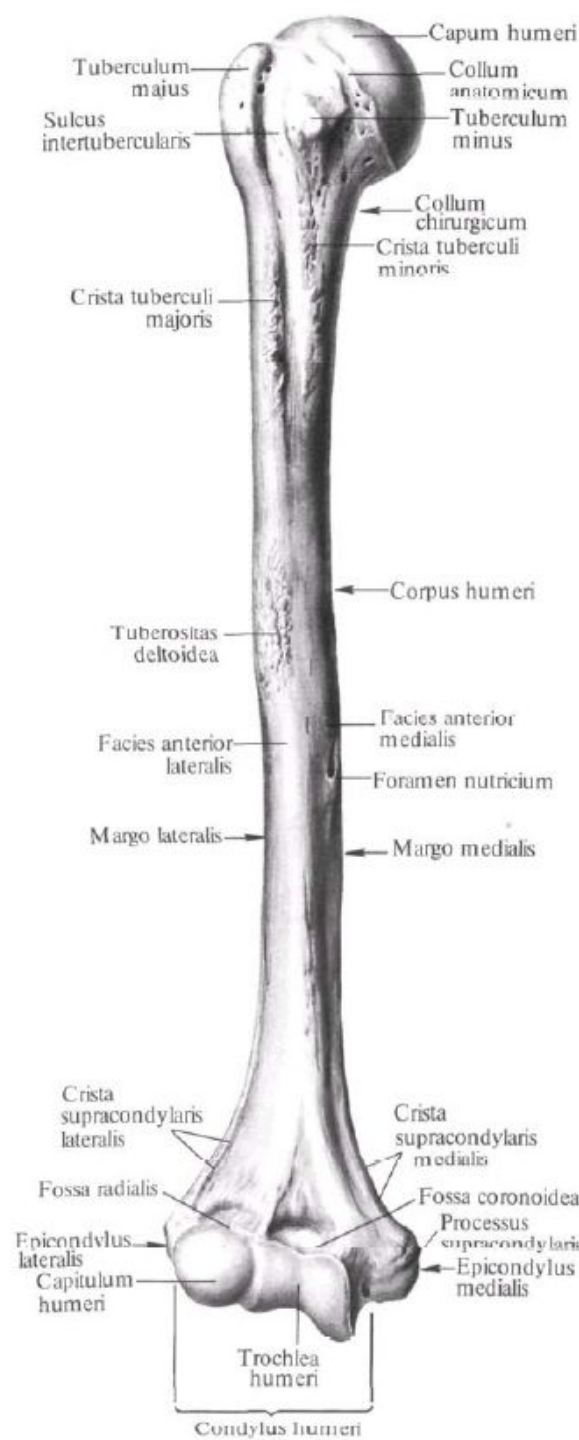

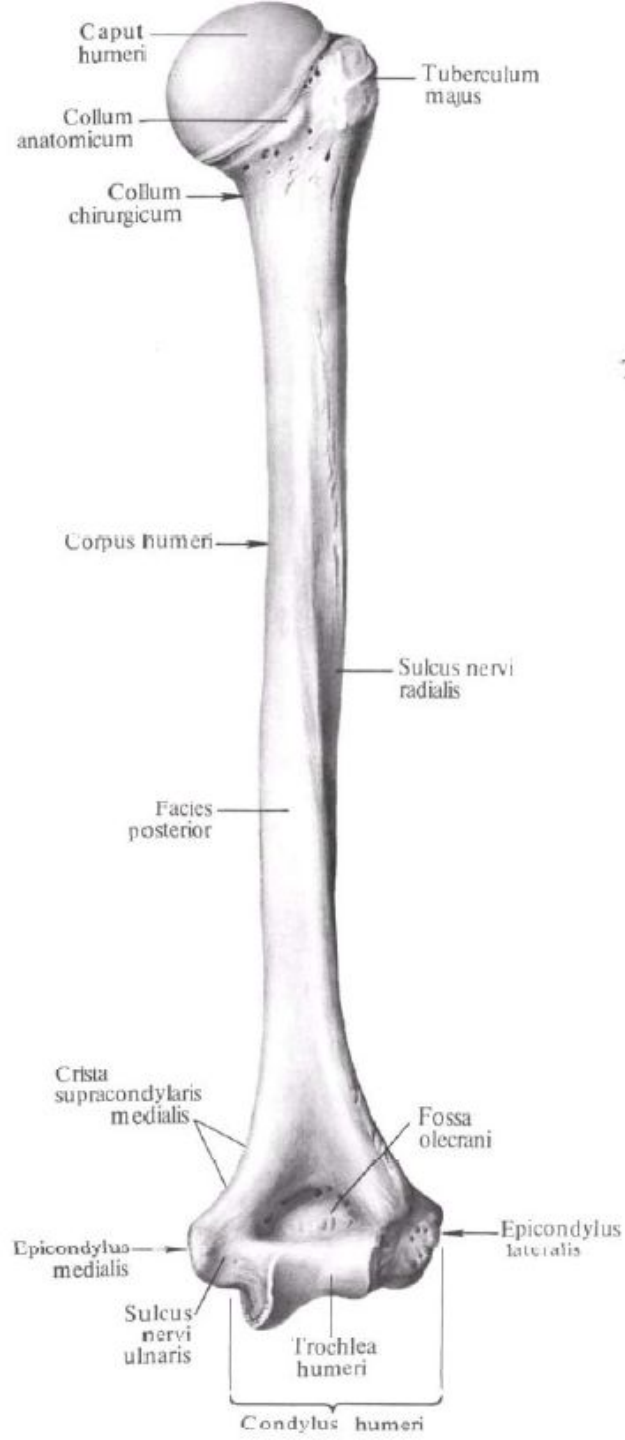

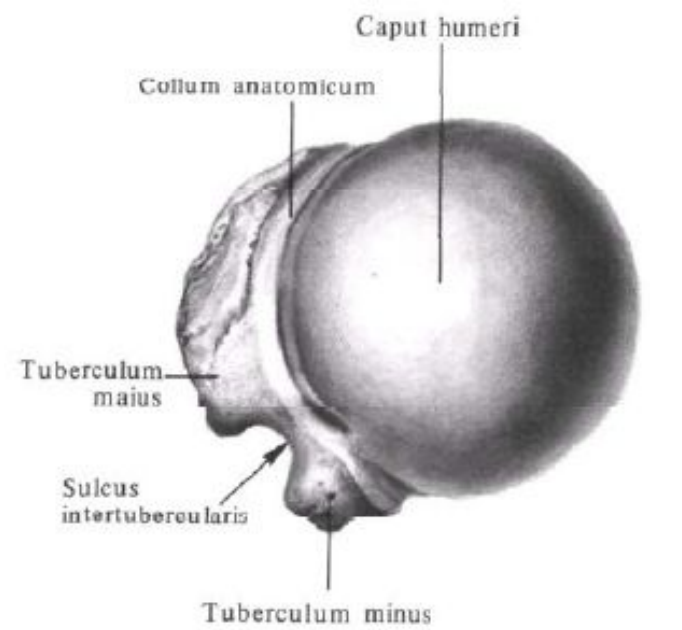

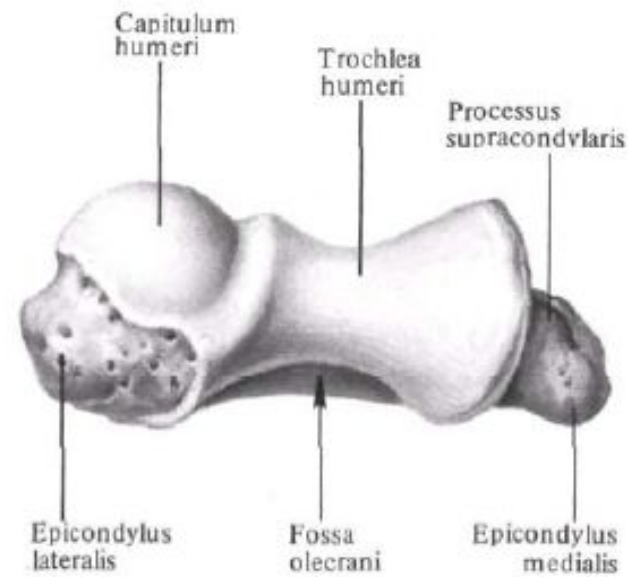

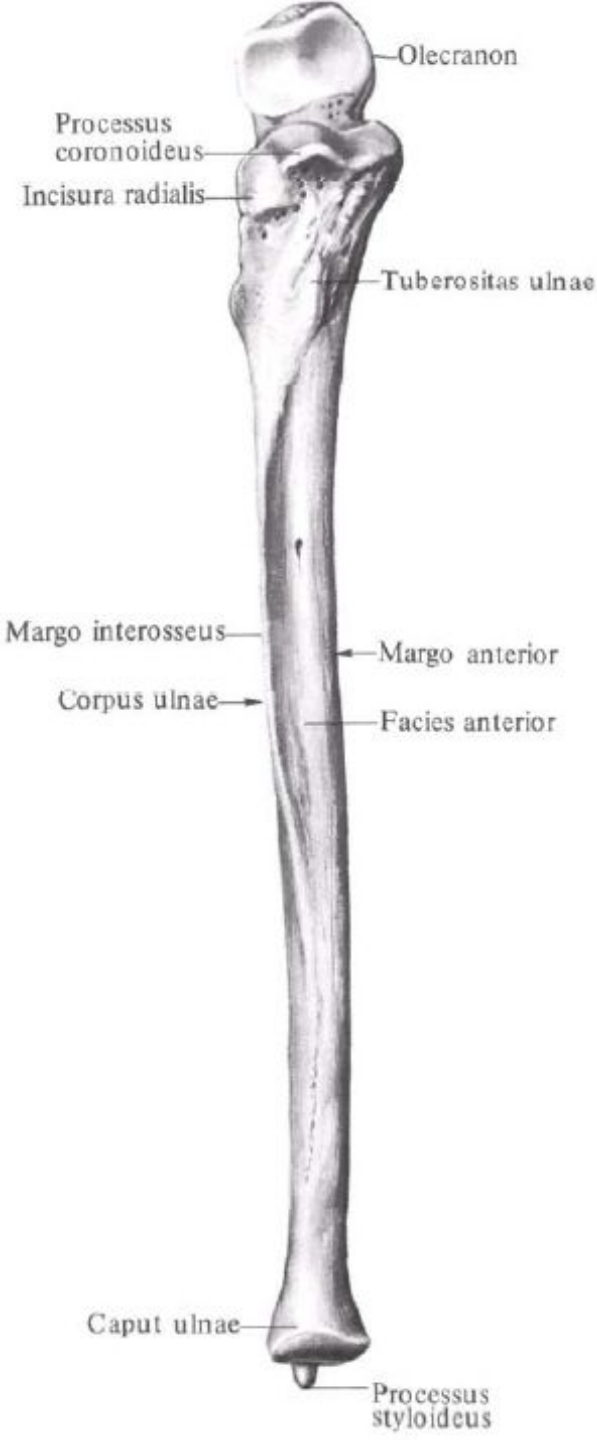

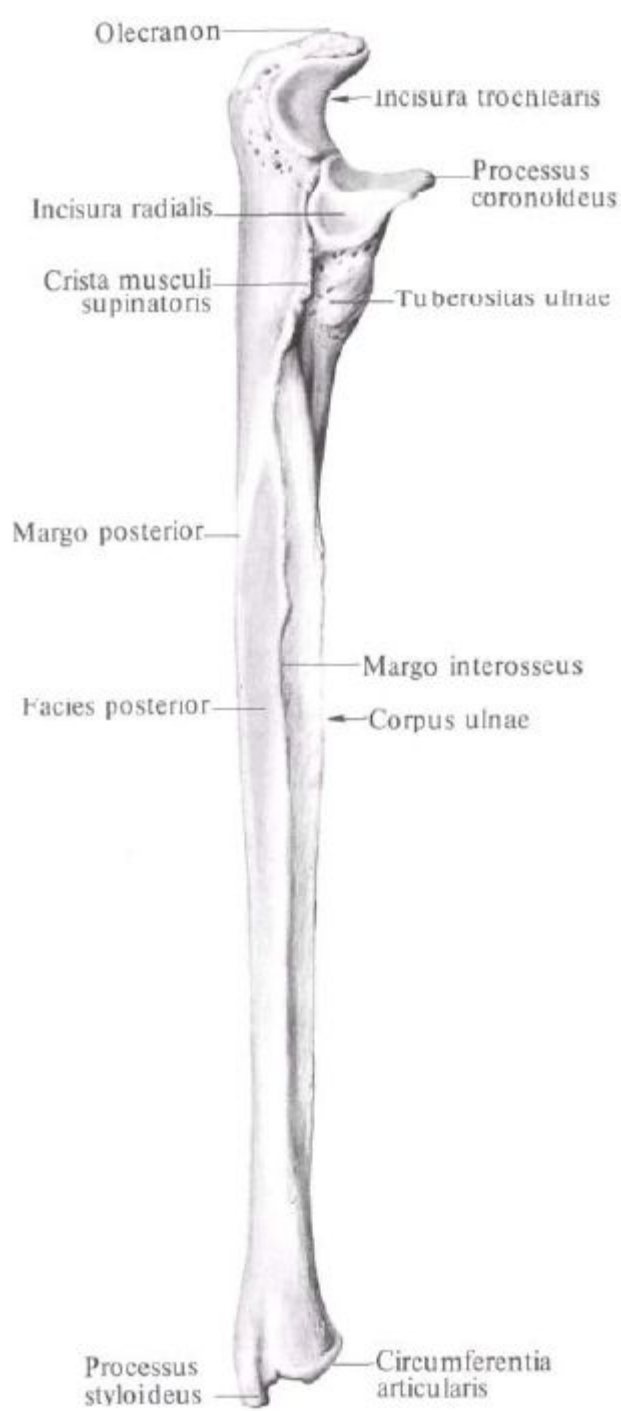

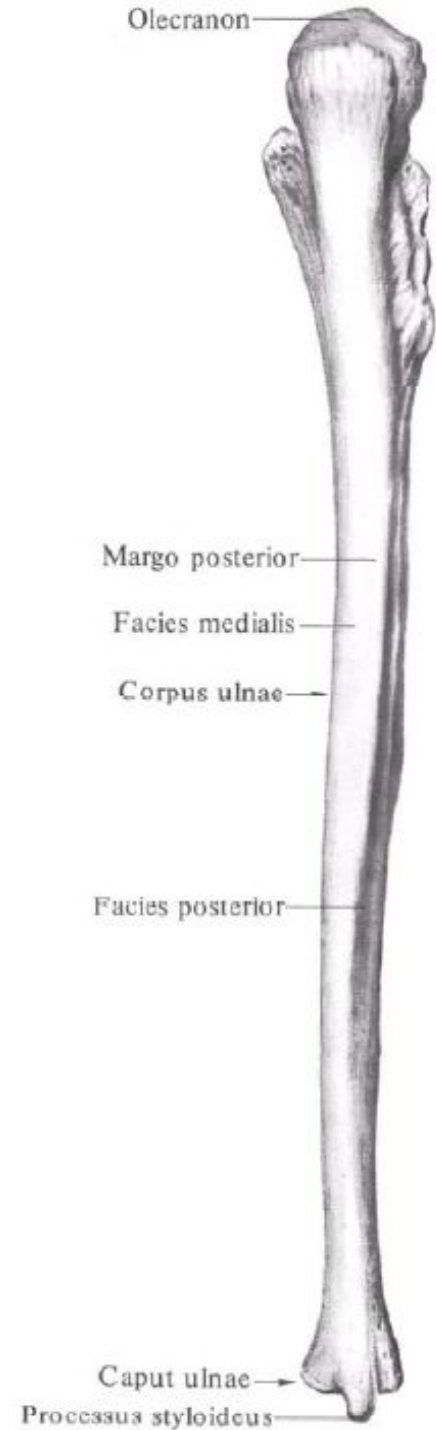

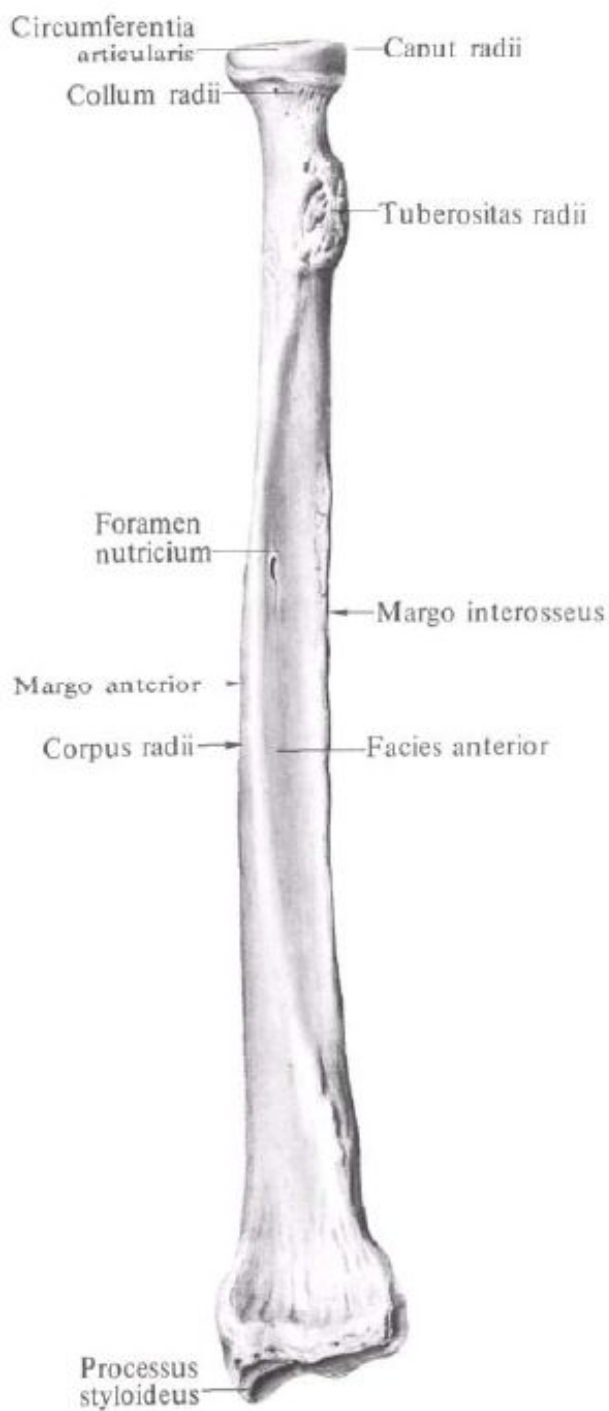

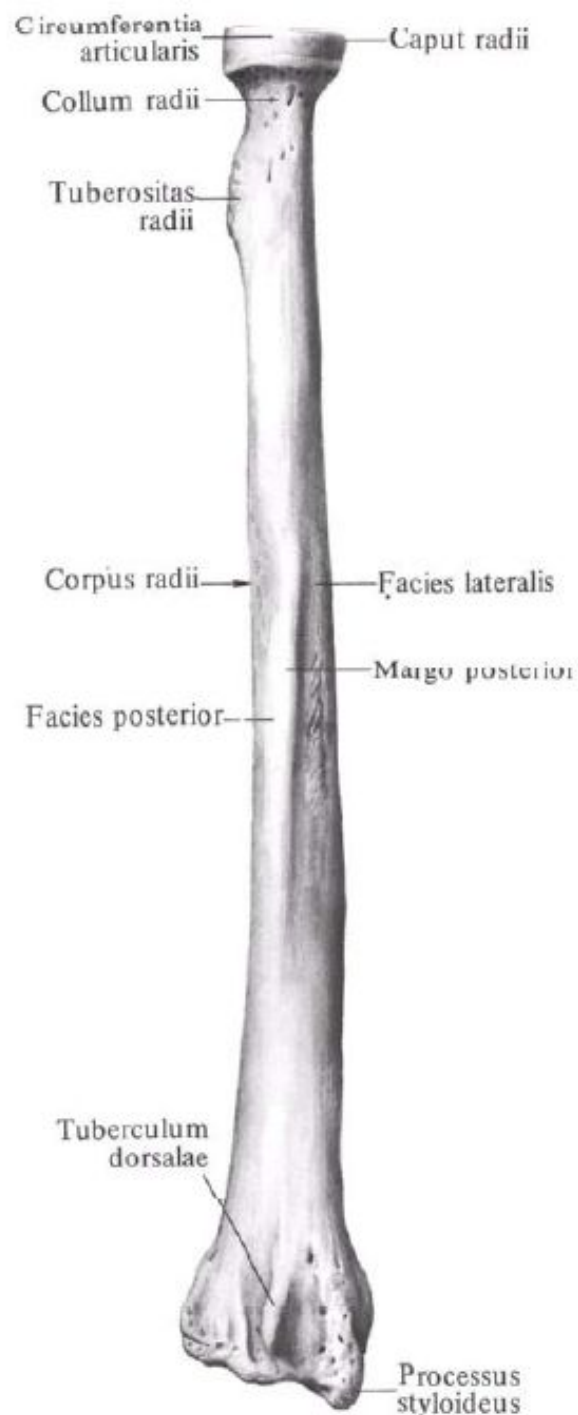

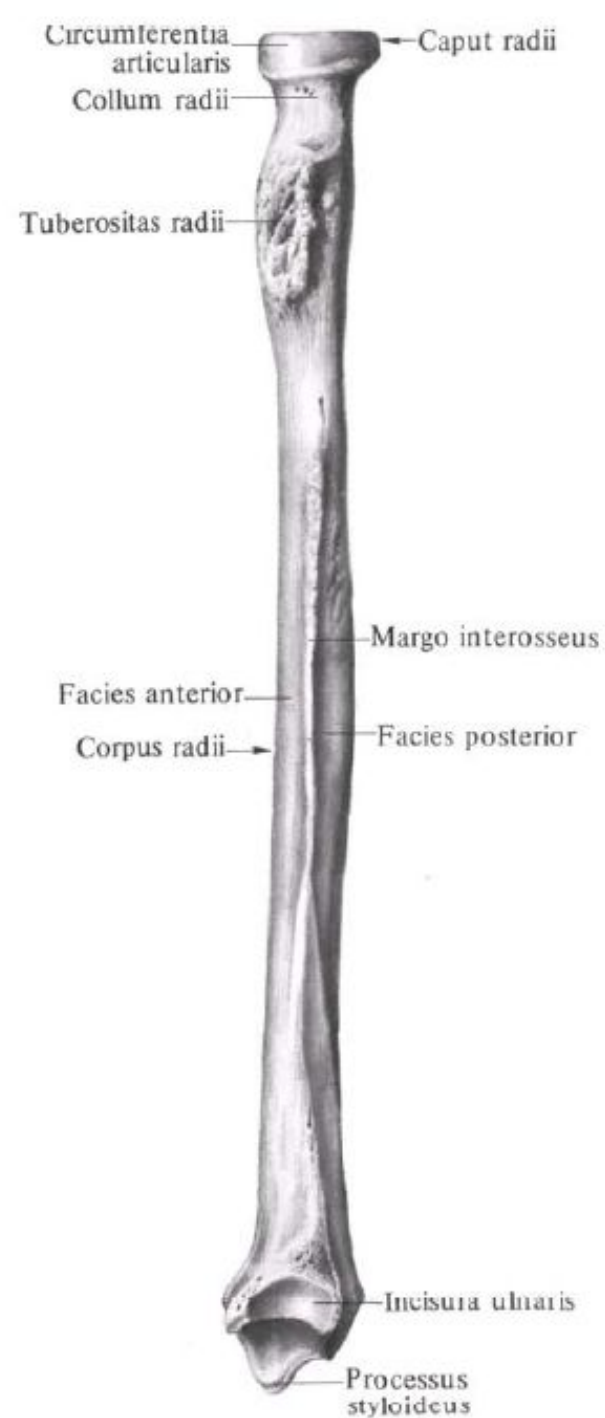

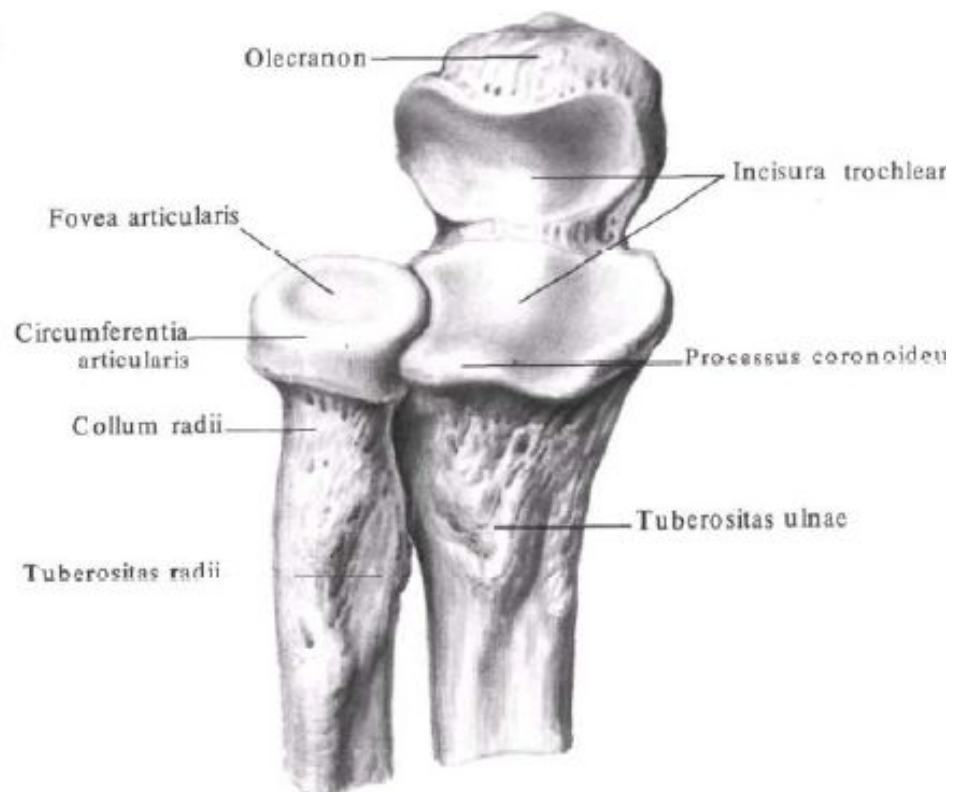

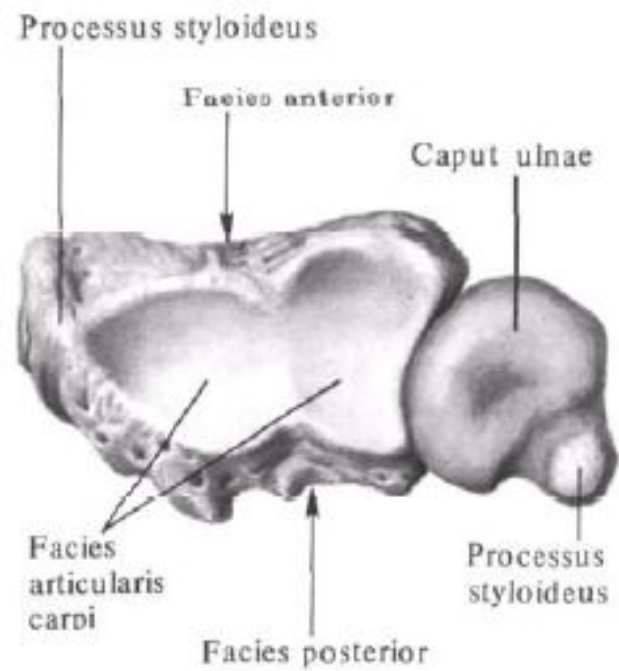

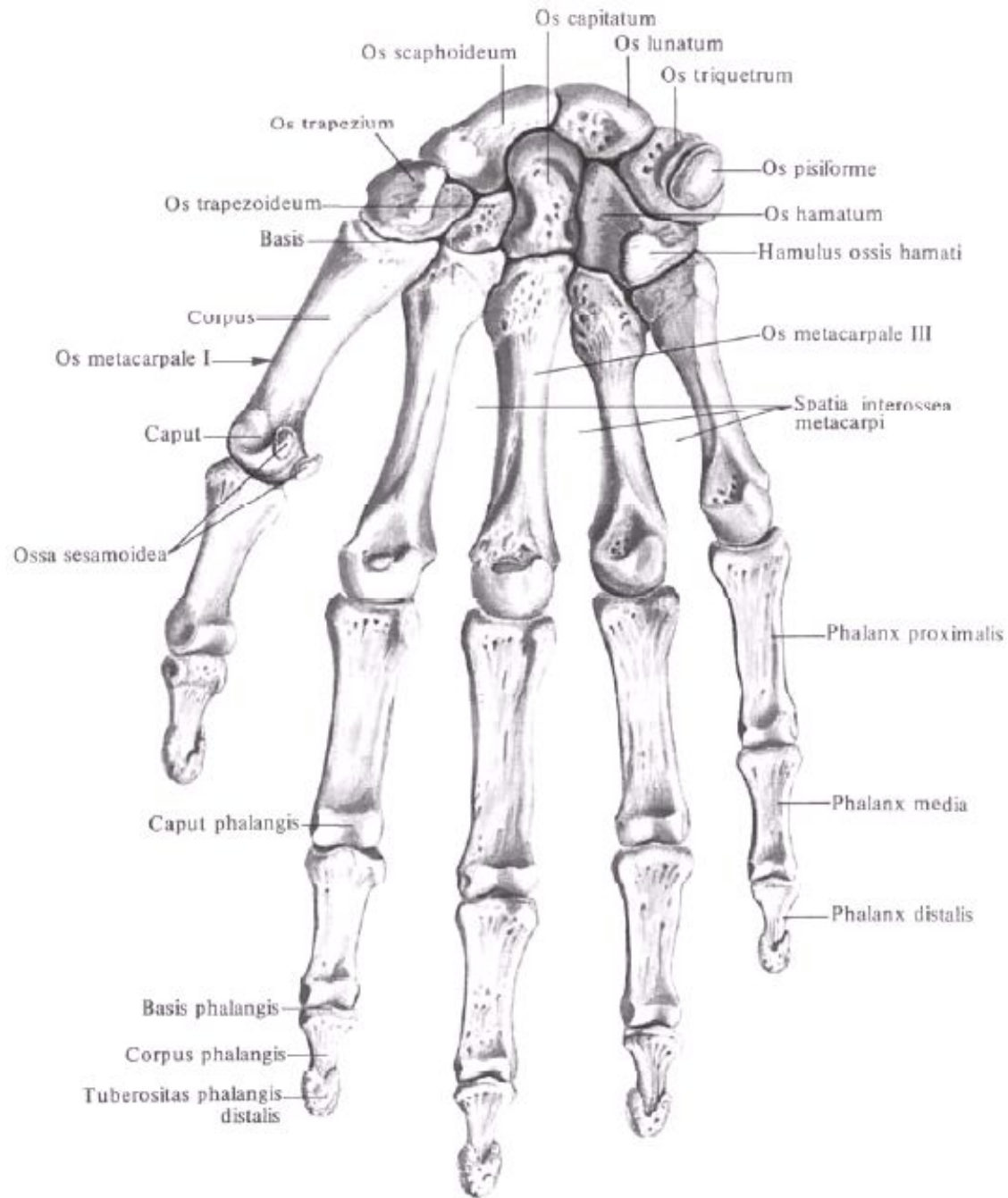

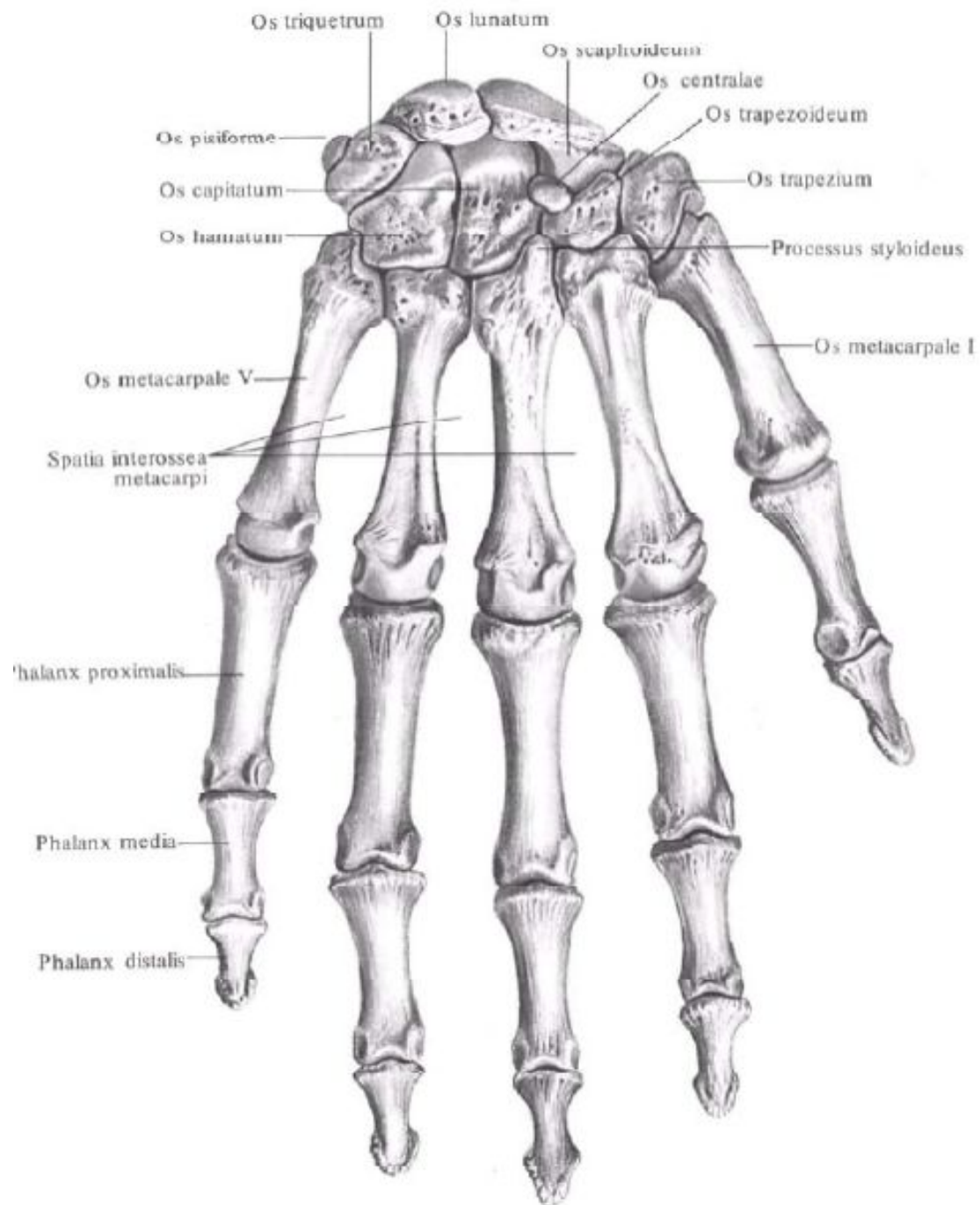

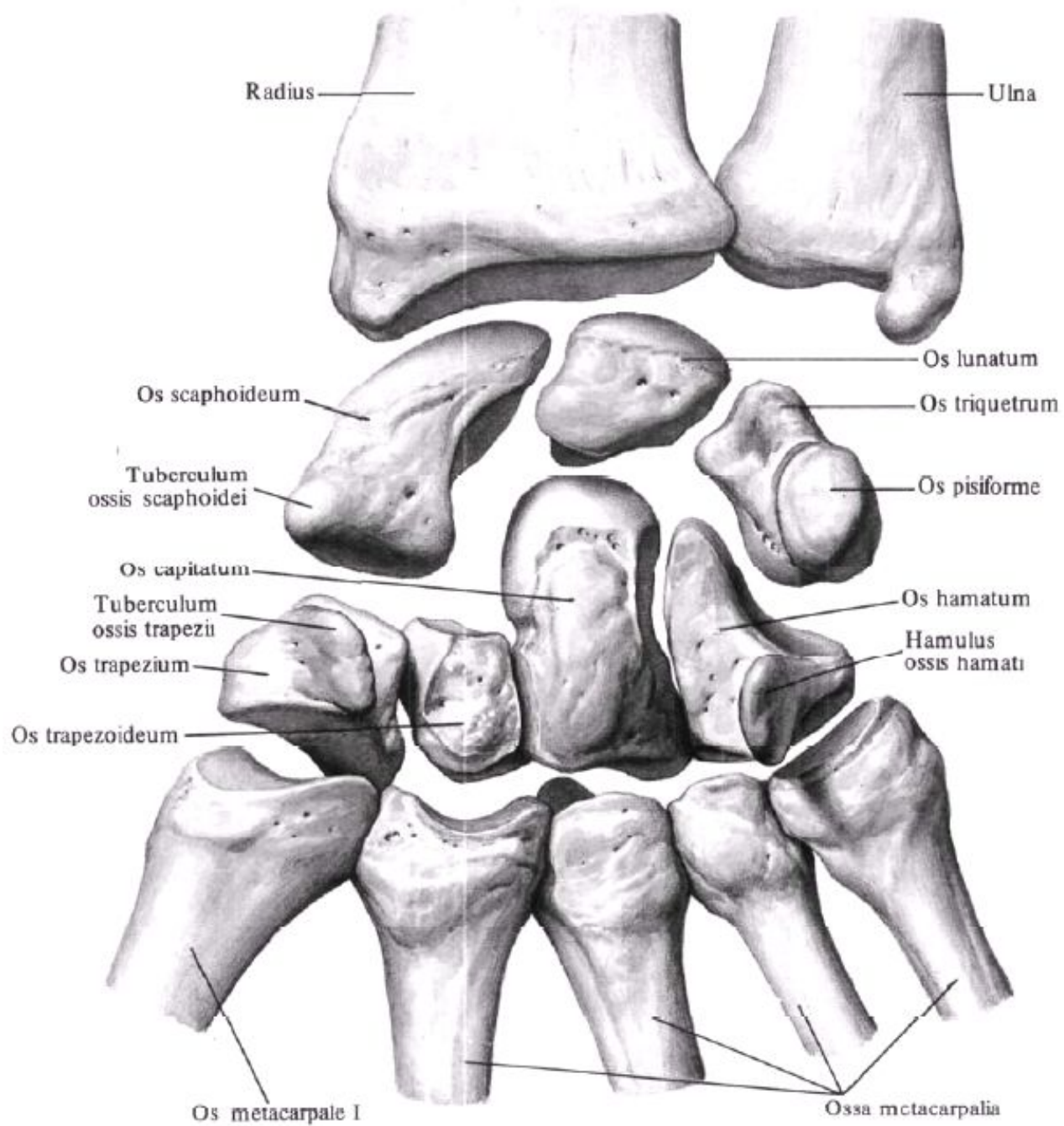

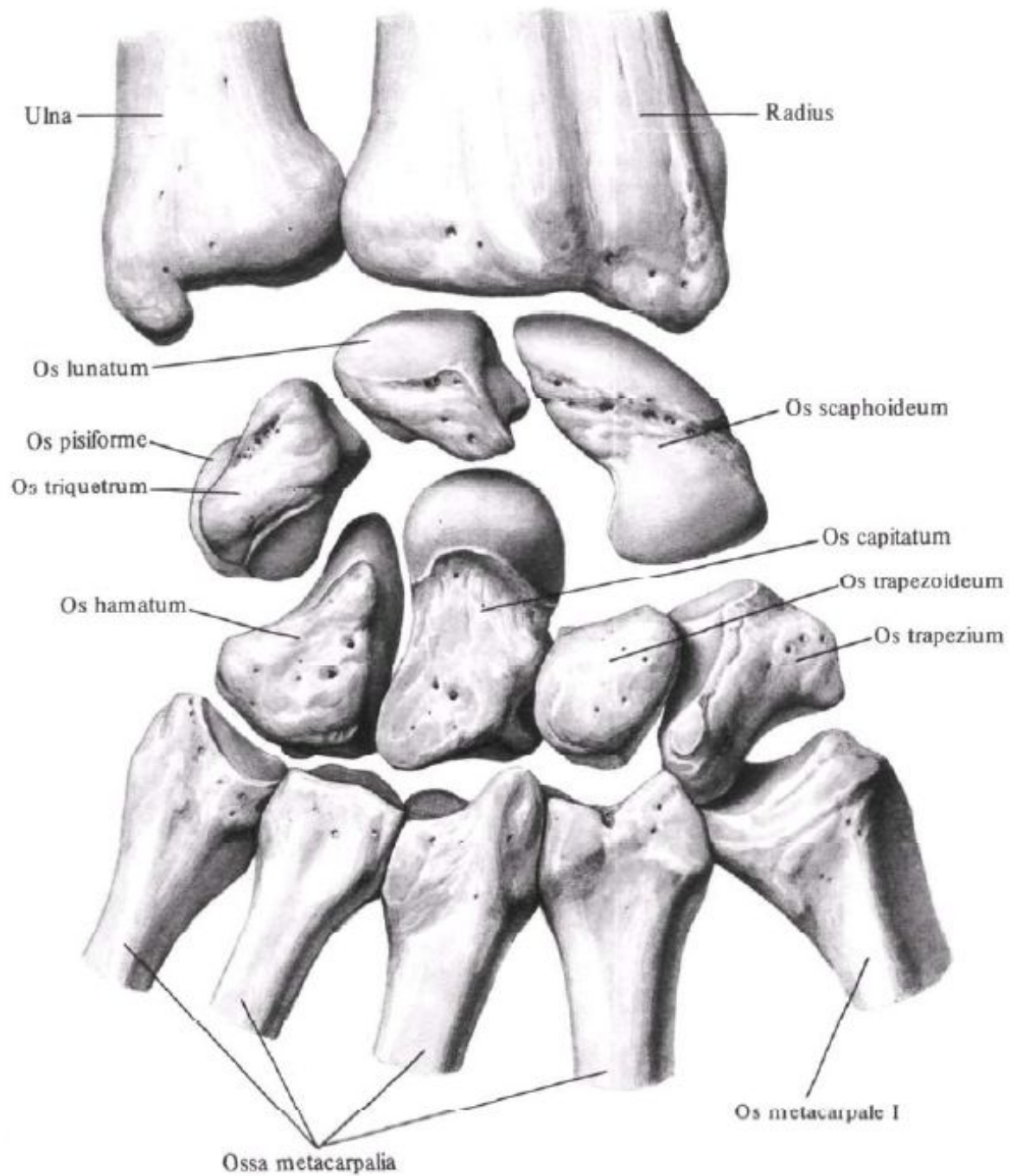

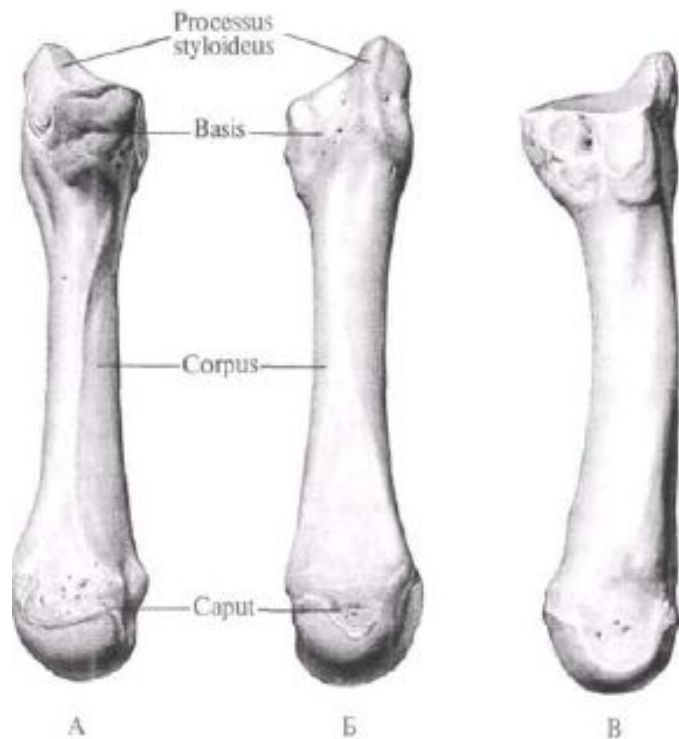

Пястная кость III, os metacarpale III, правая.

A – ладонная поверхность; Б – тыльная поверхность; В – локтевая поверхность.

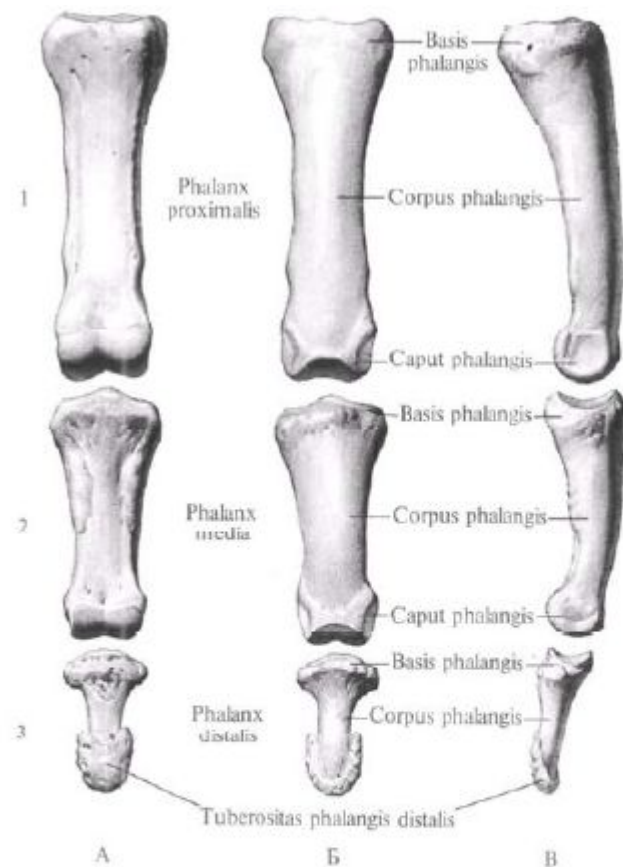

Фаланги III пальца правой кисти.

1 – проксимальная; 2 – средняя; 3 – дистальная. А – ладонная поверхность; Б – тыльная поверхность; В – локтевая поверхность.

Занятие №4

Кости таза. Таз в целом. Половые различия таза. Размеры таза (большого и малого). Бедренная кость.

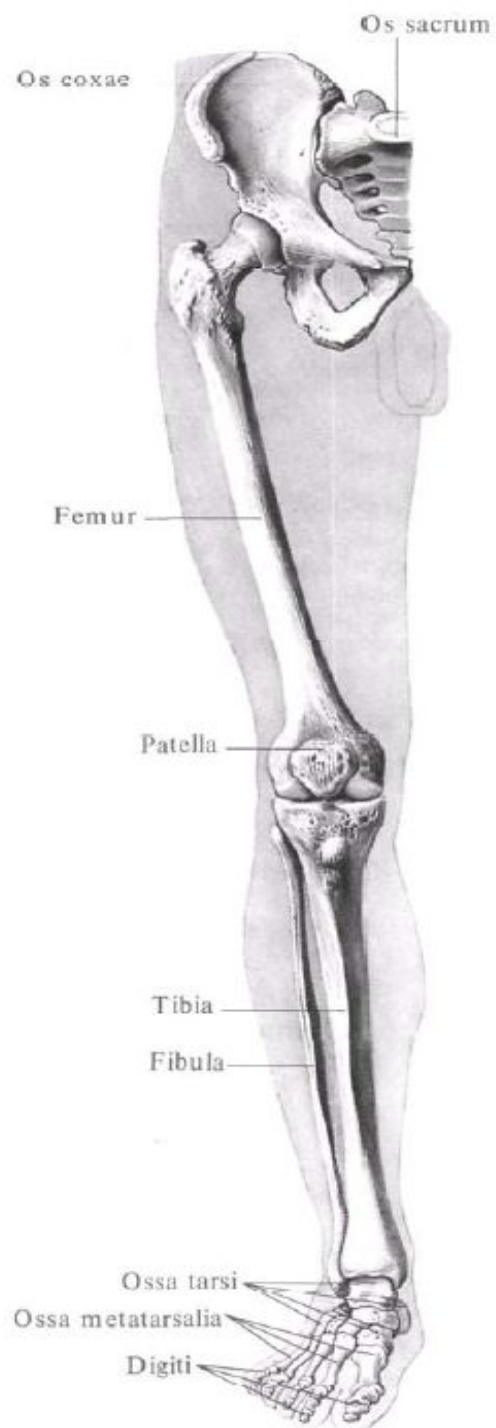

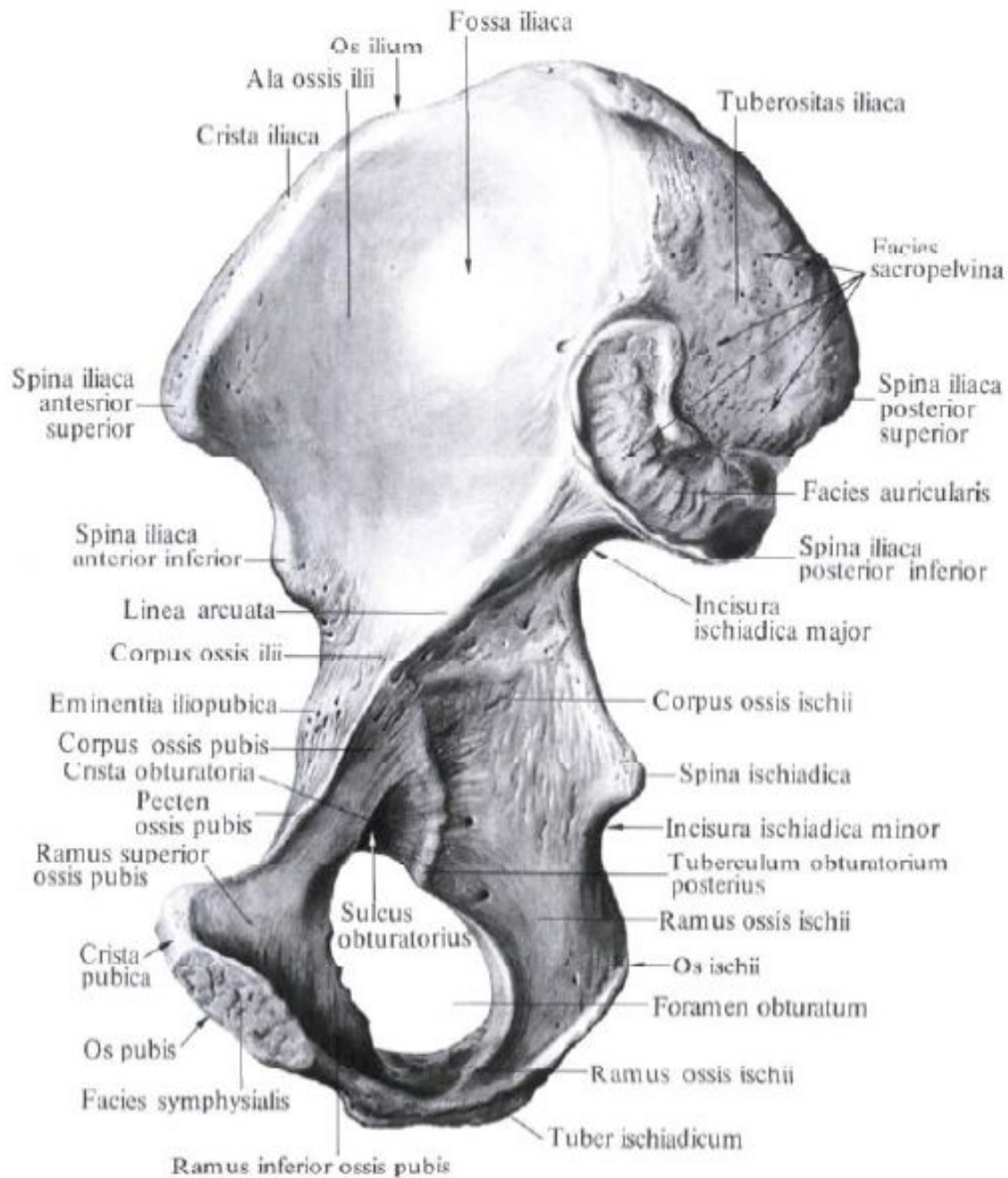

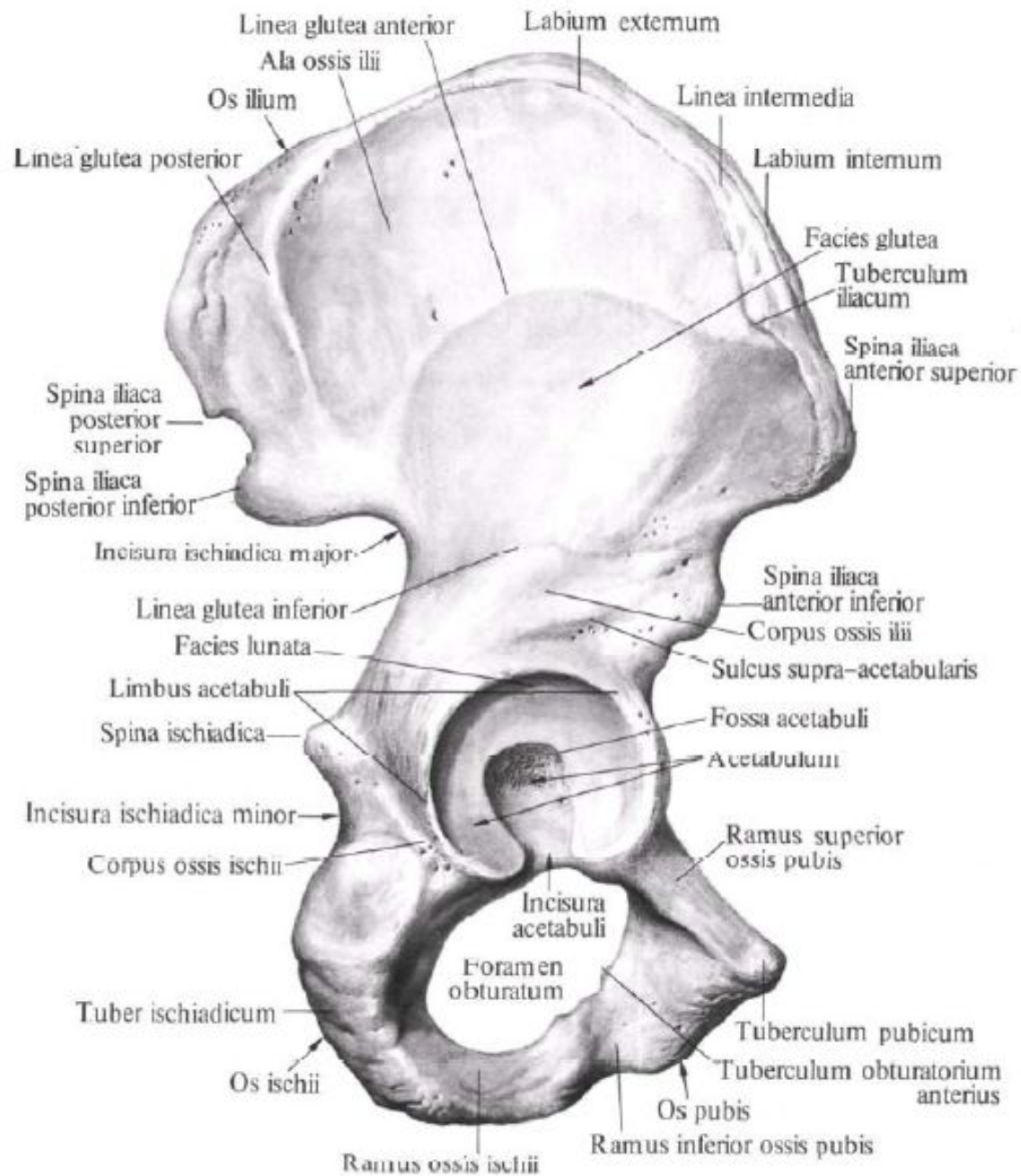

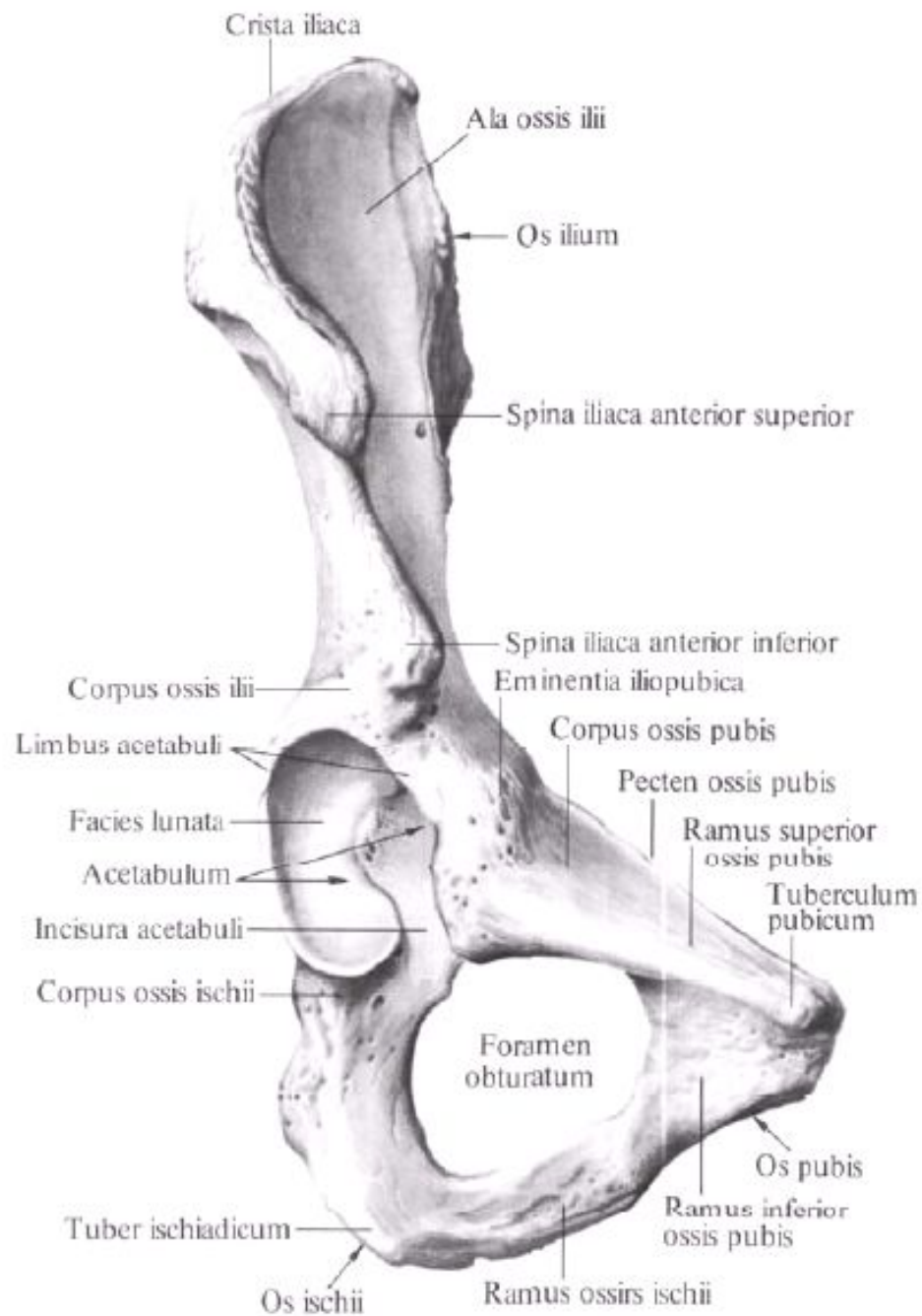

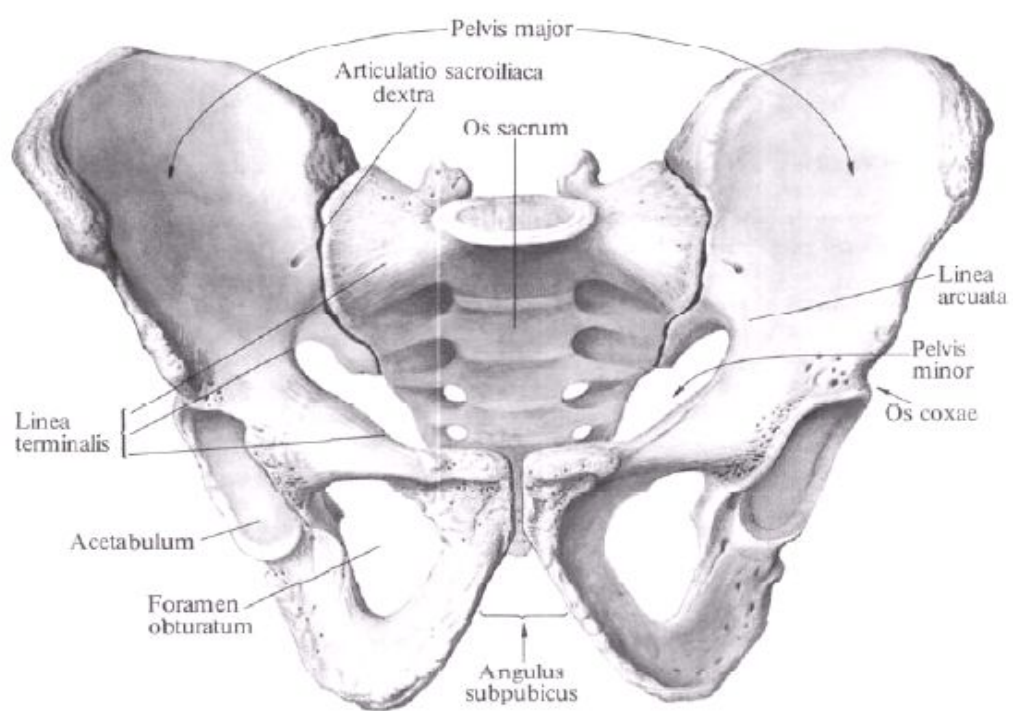

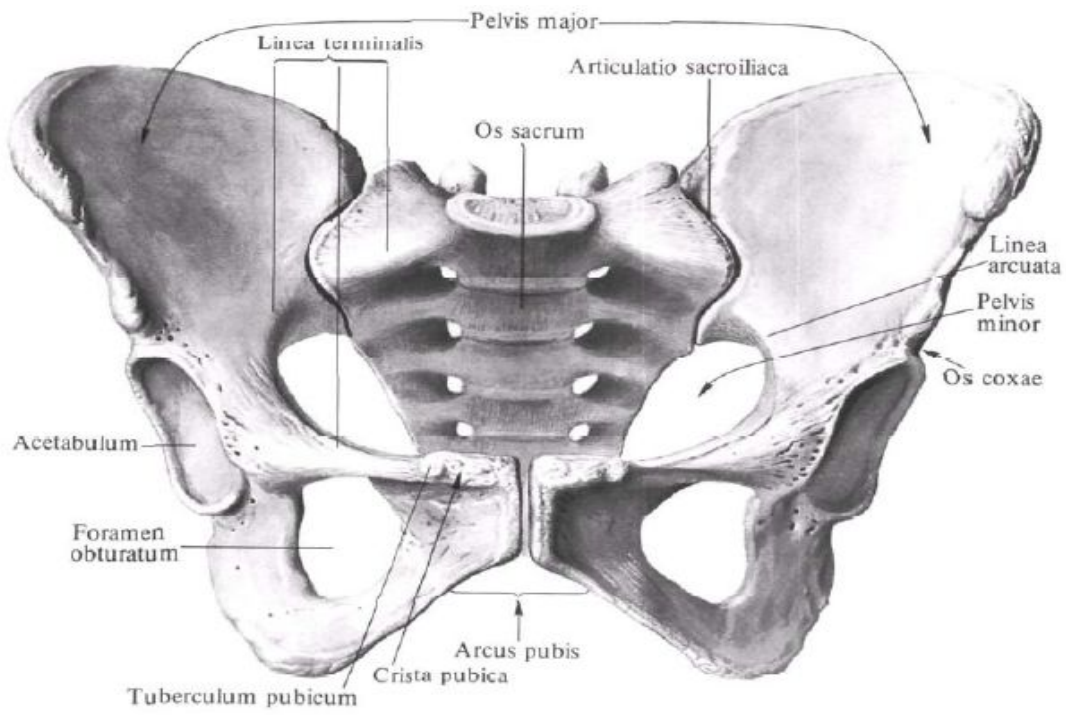

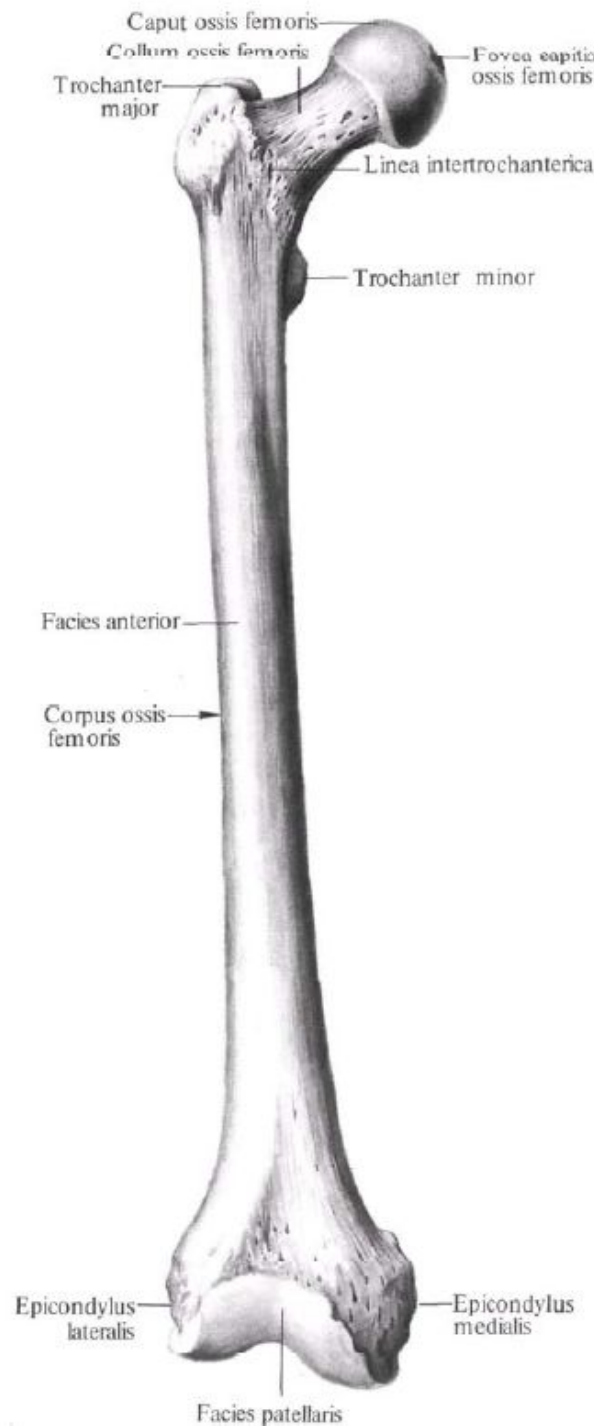

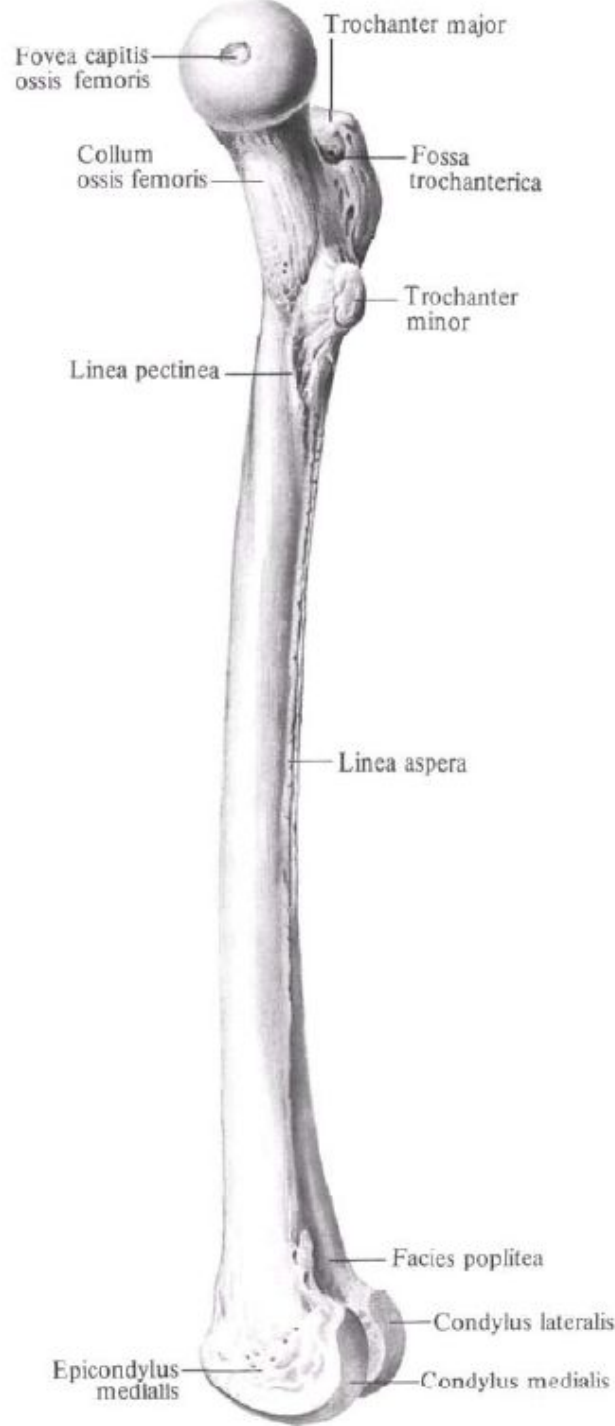

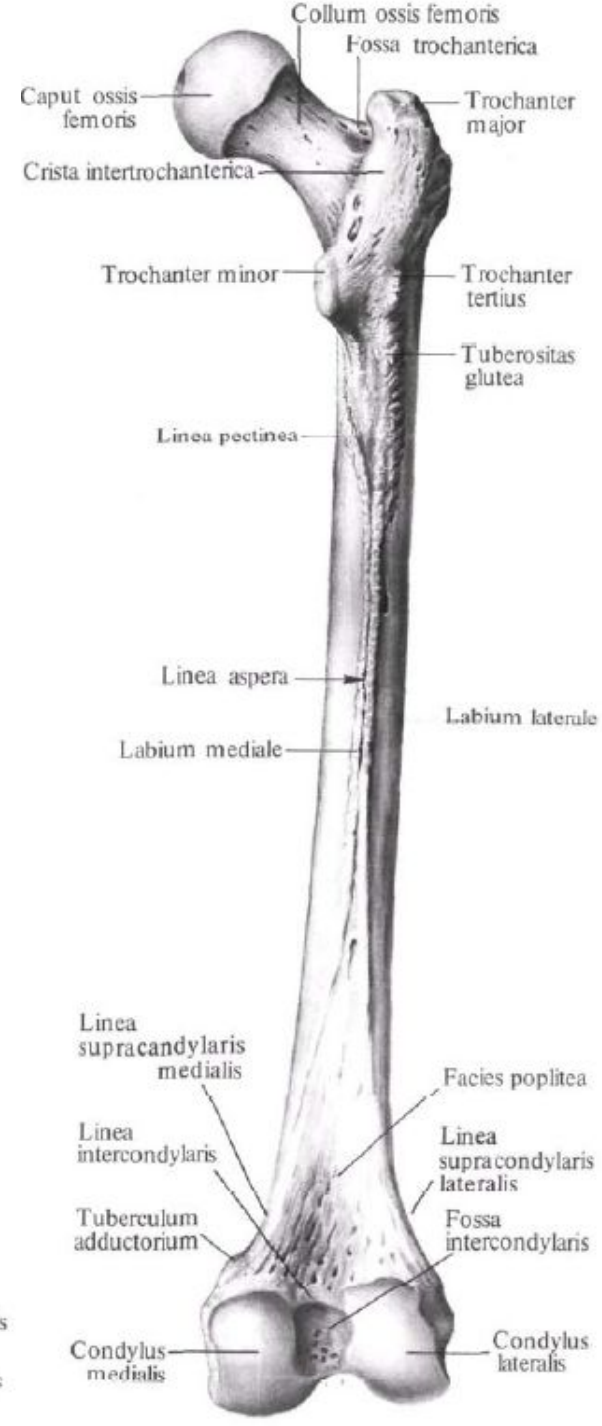

Занятие №5

Кости голени. Надколенник. Кости
СТОПЫ.

183

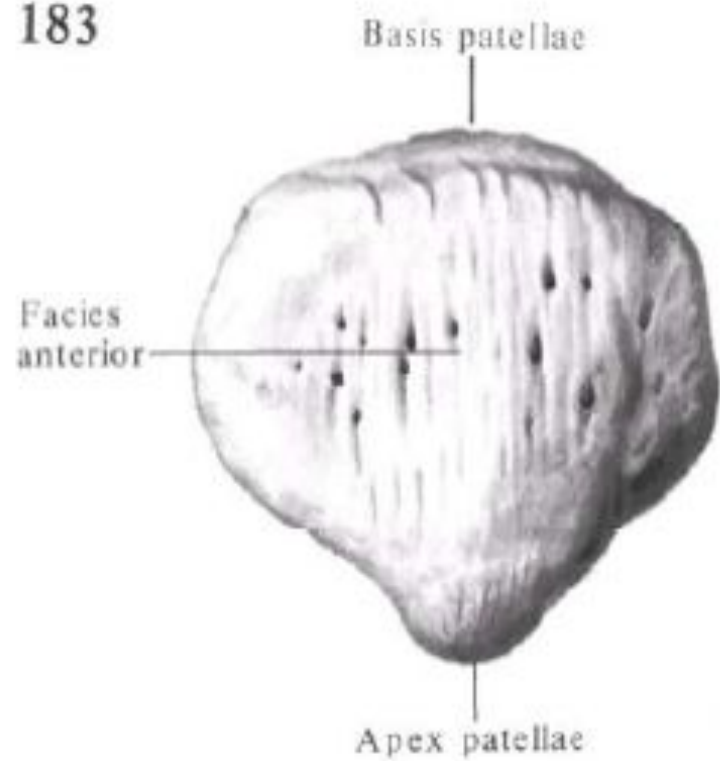

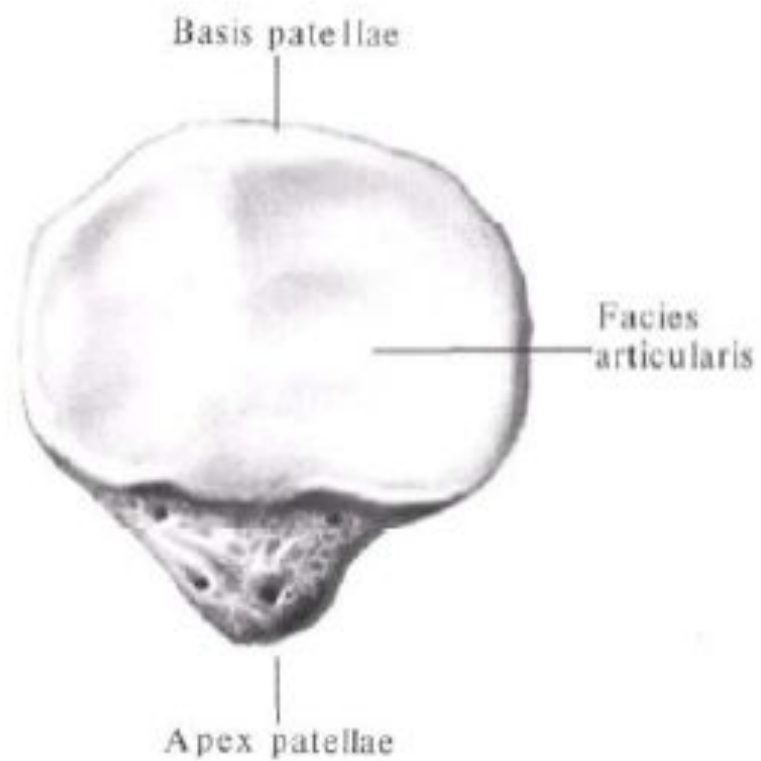

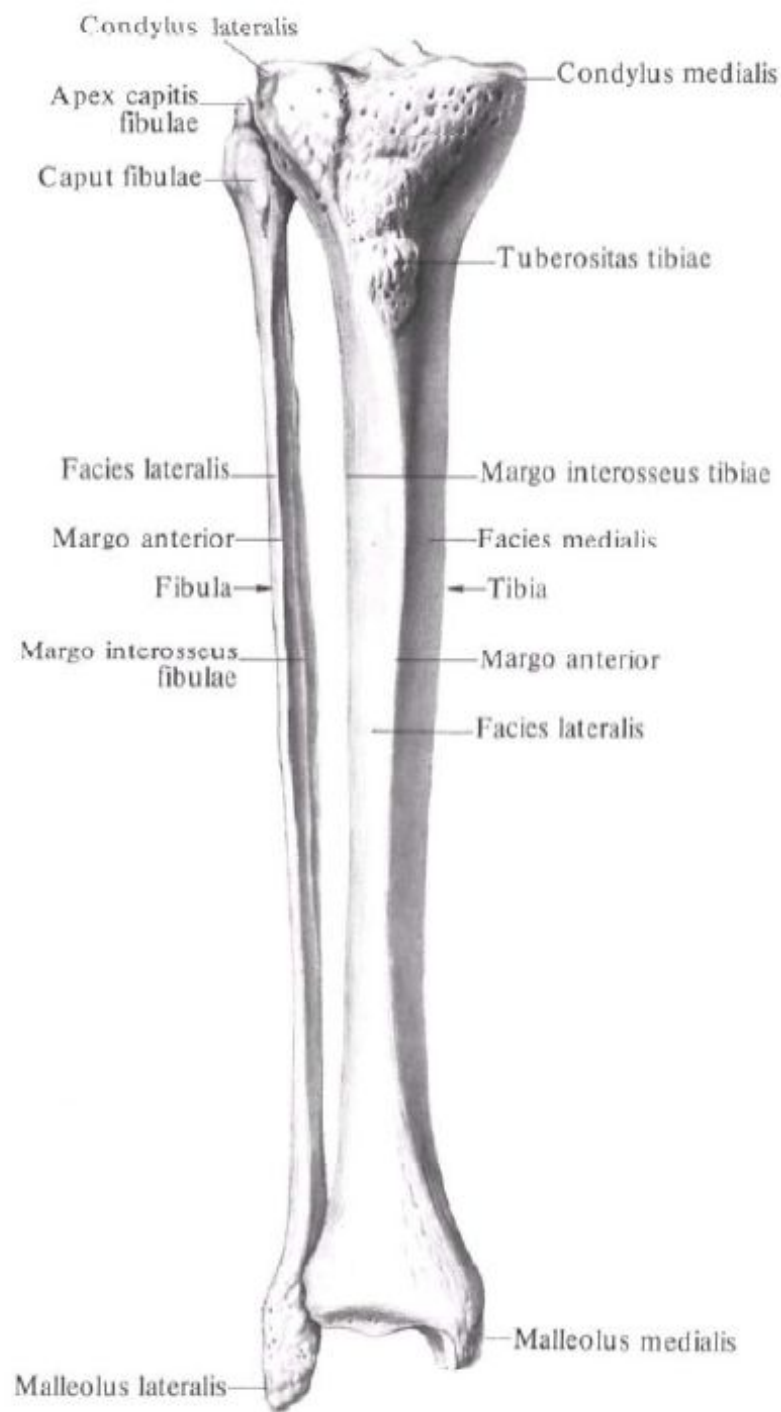

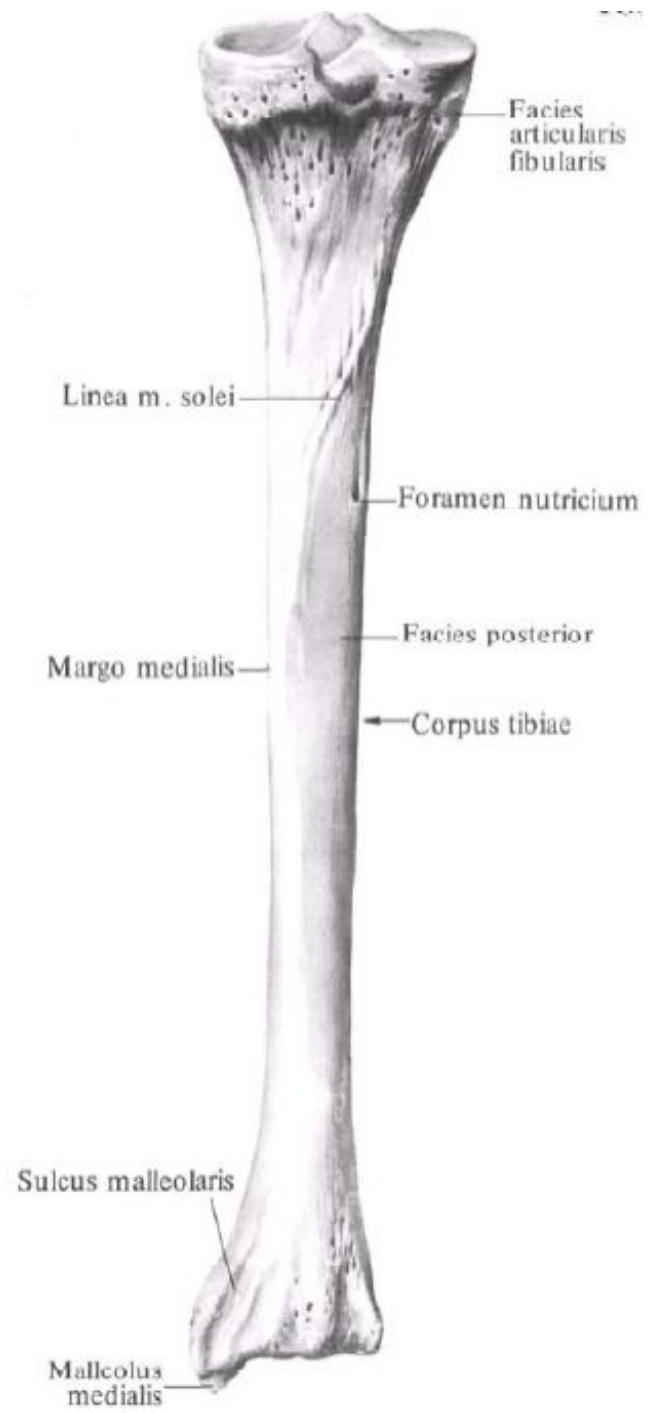

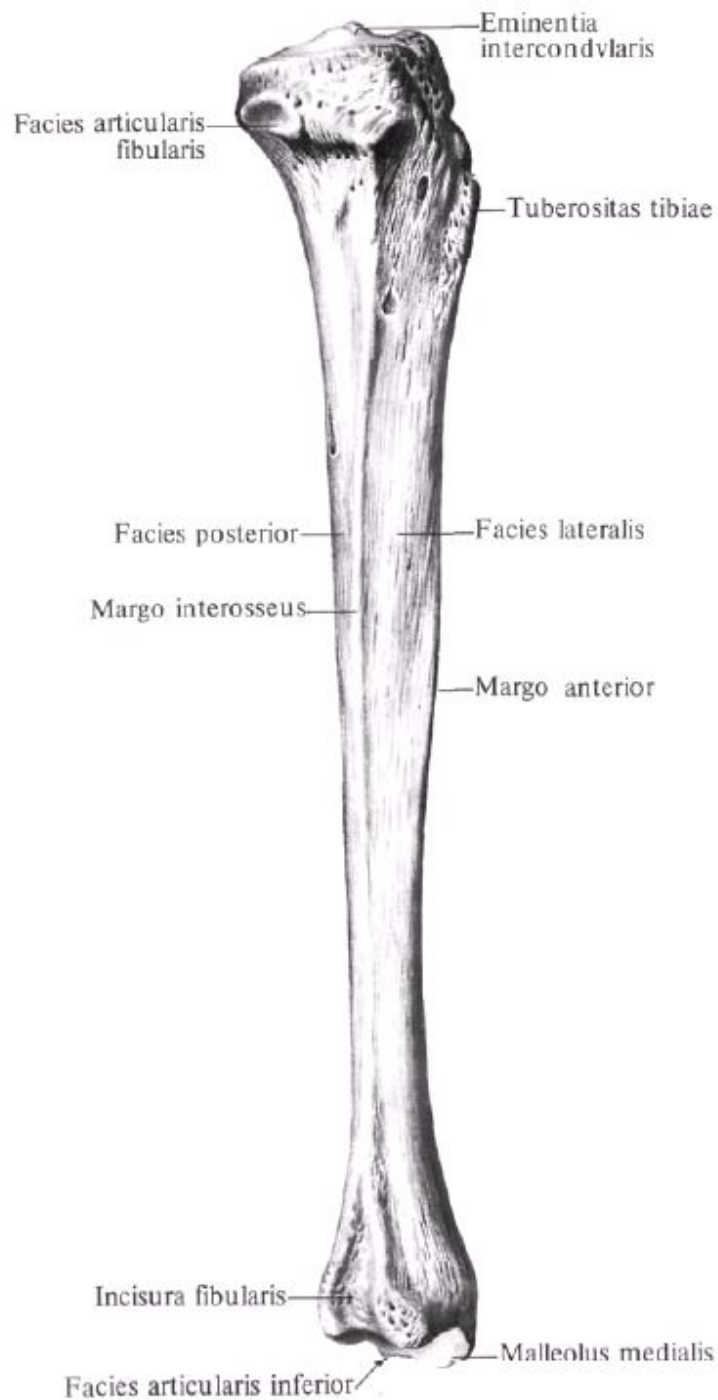

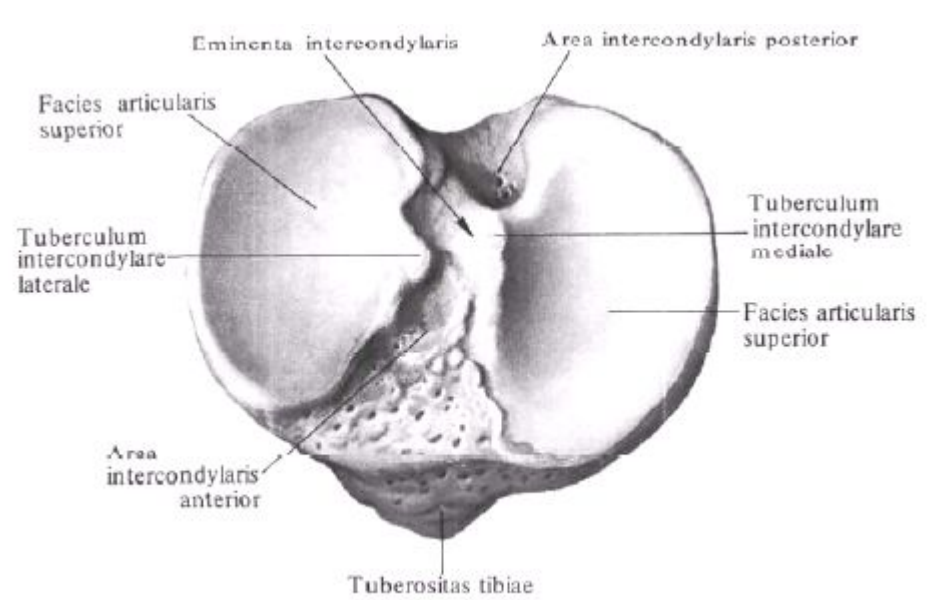

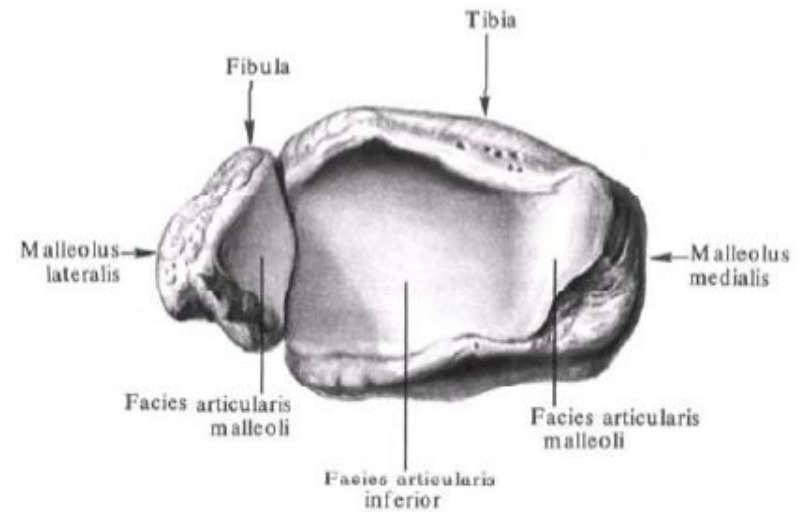

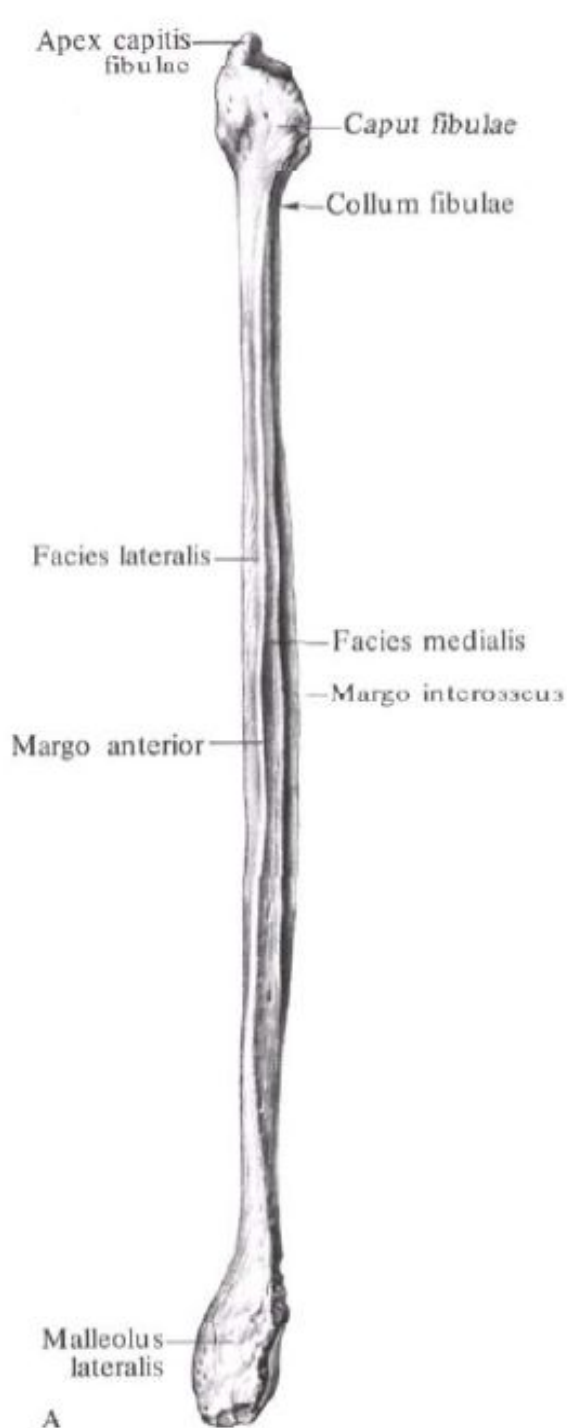

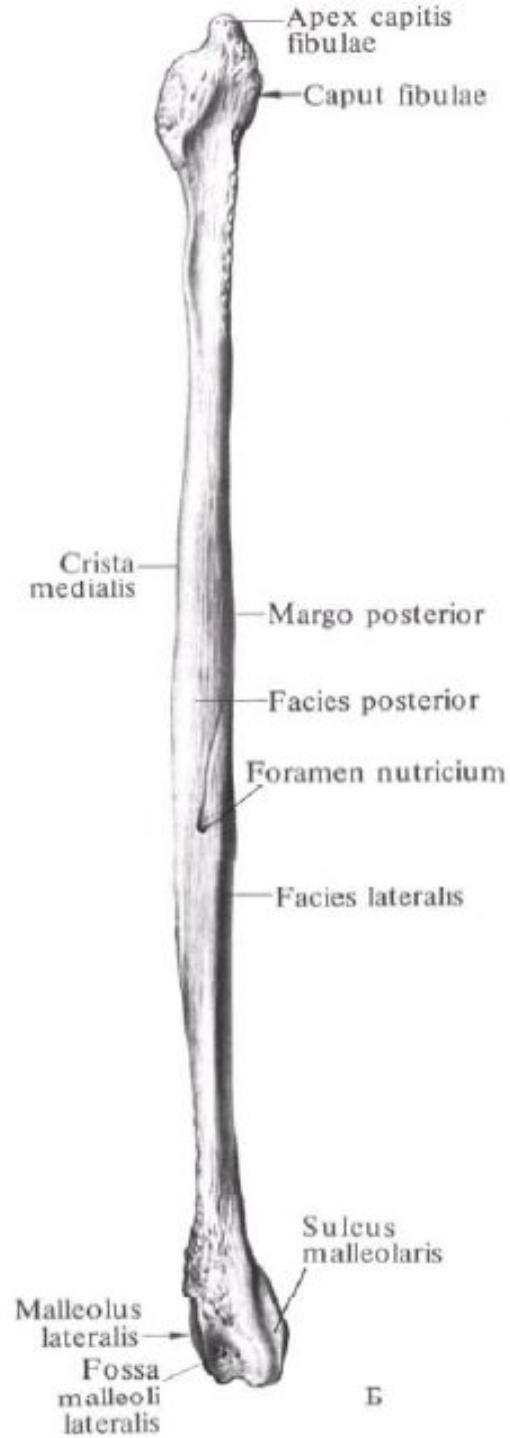

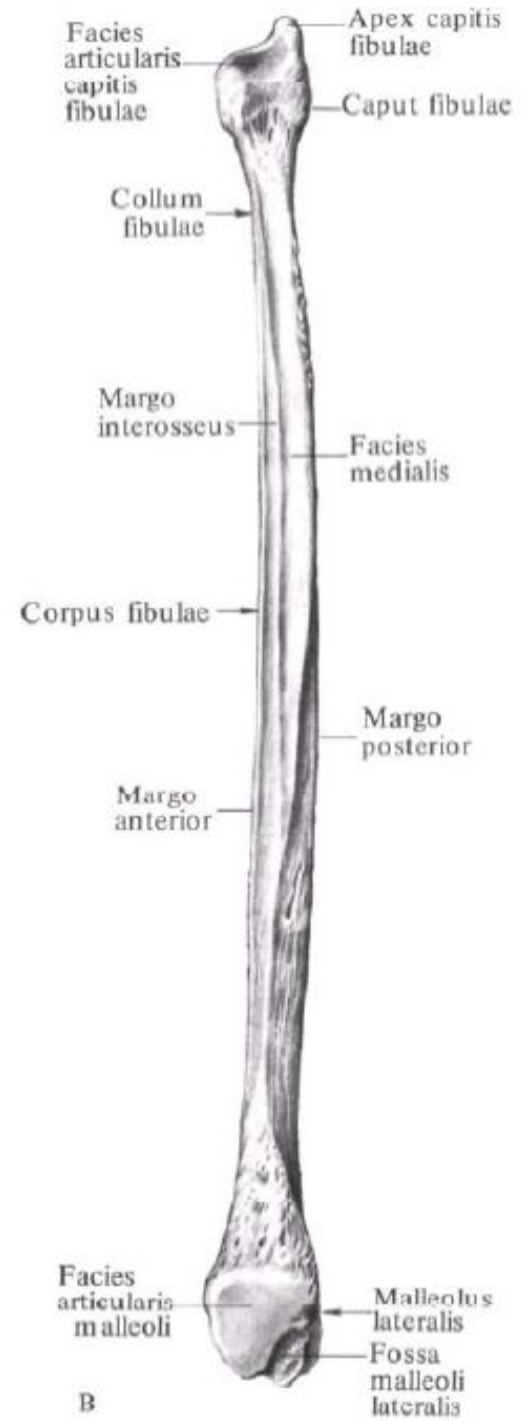

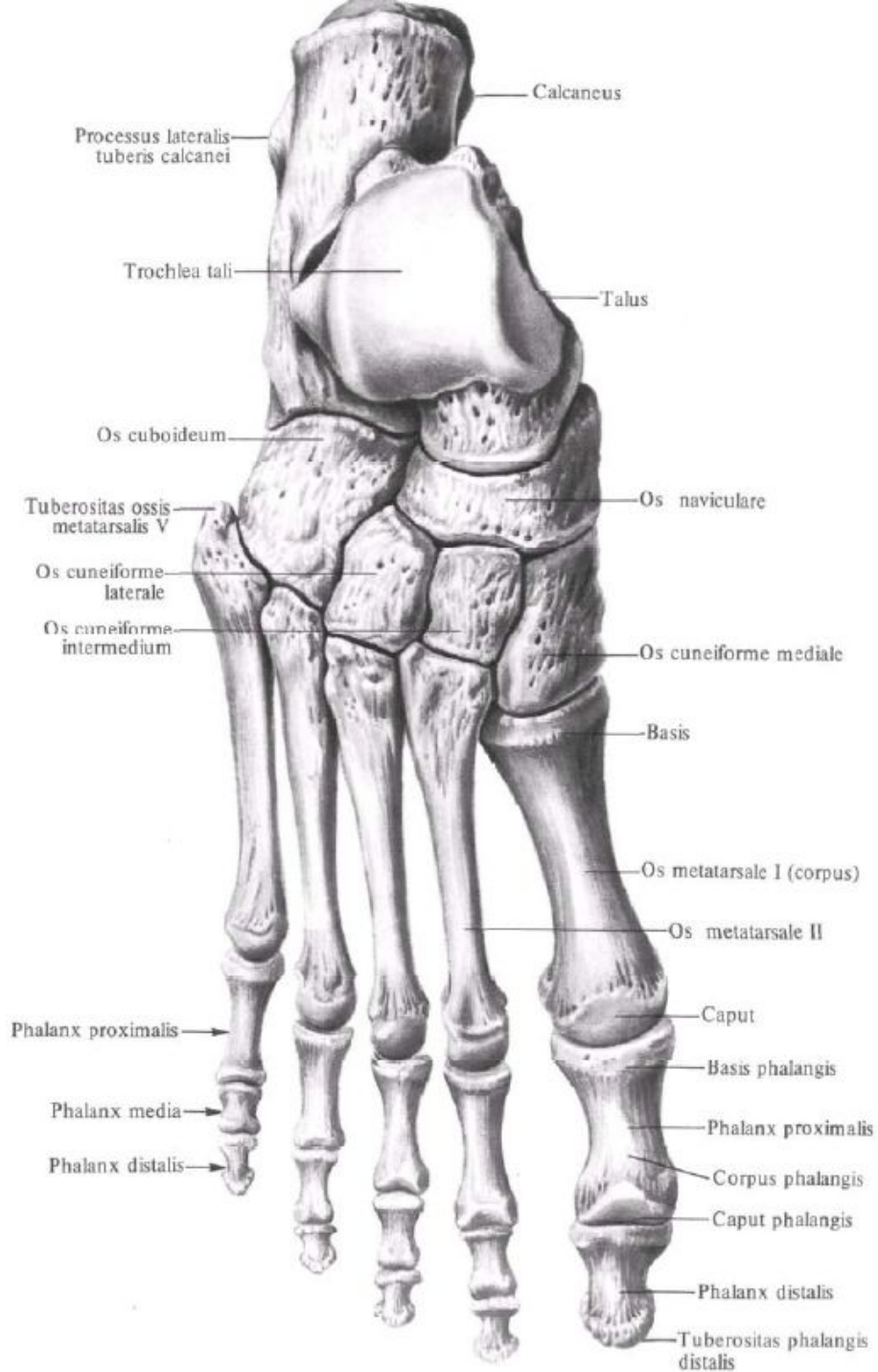

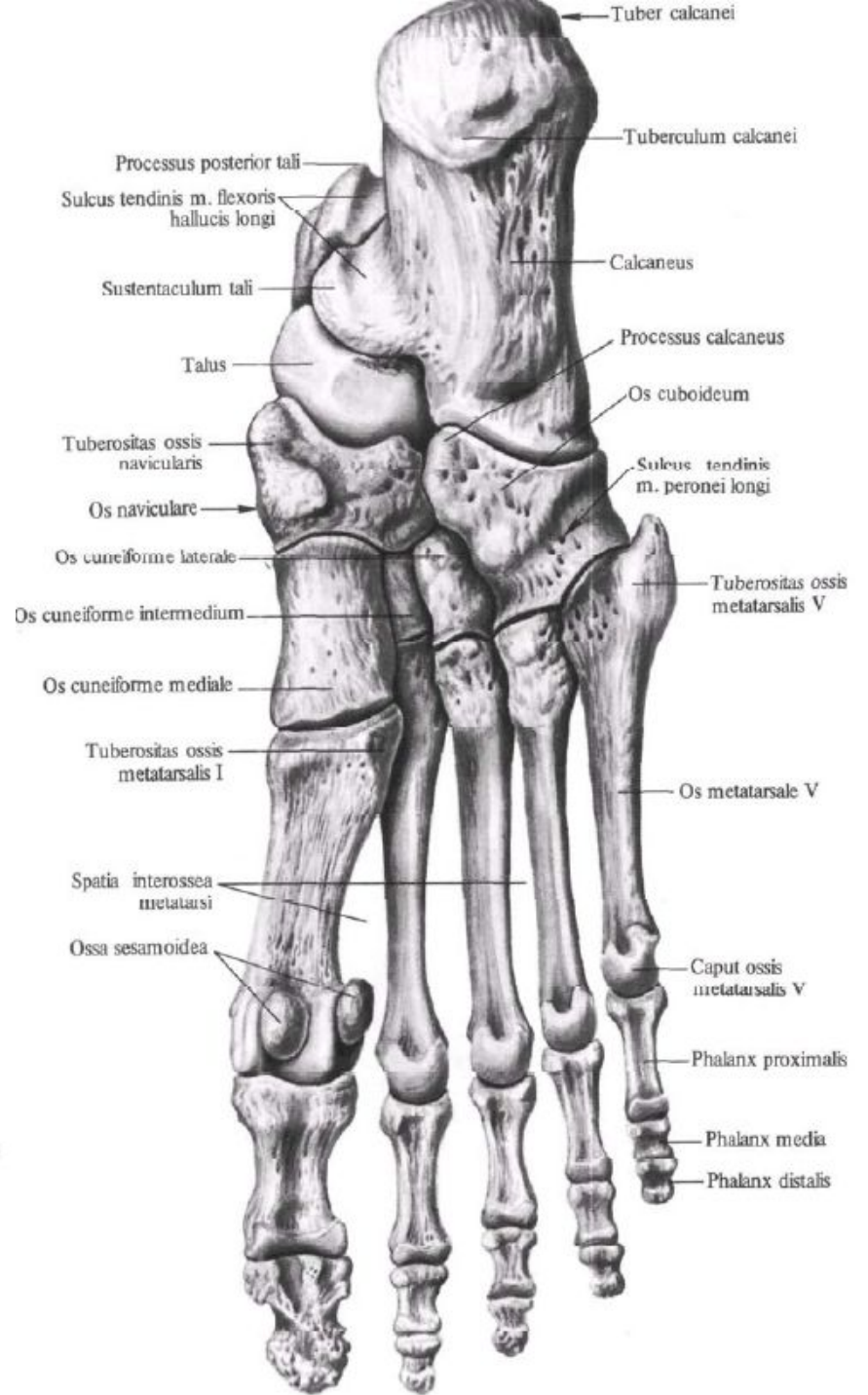

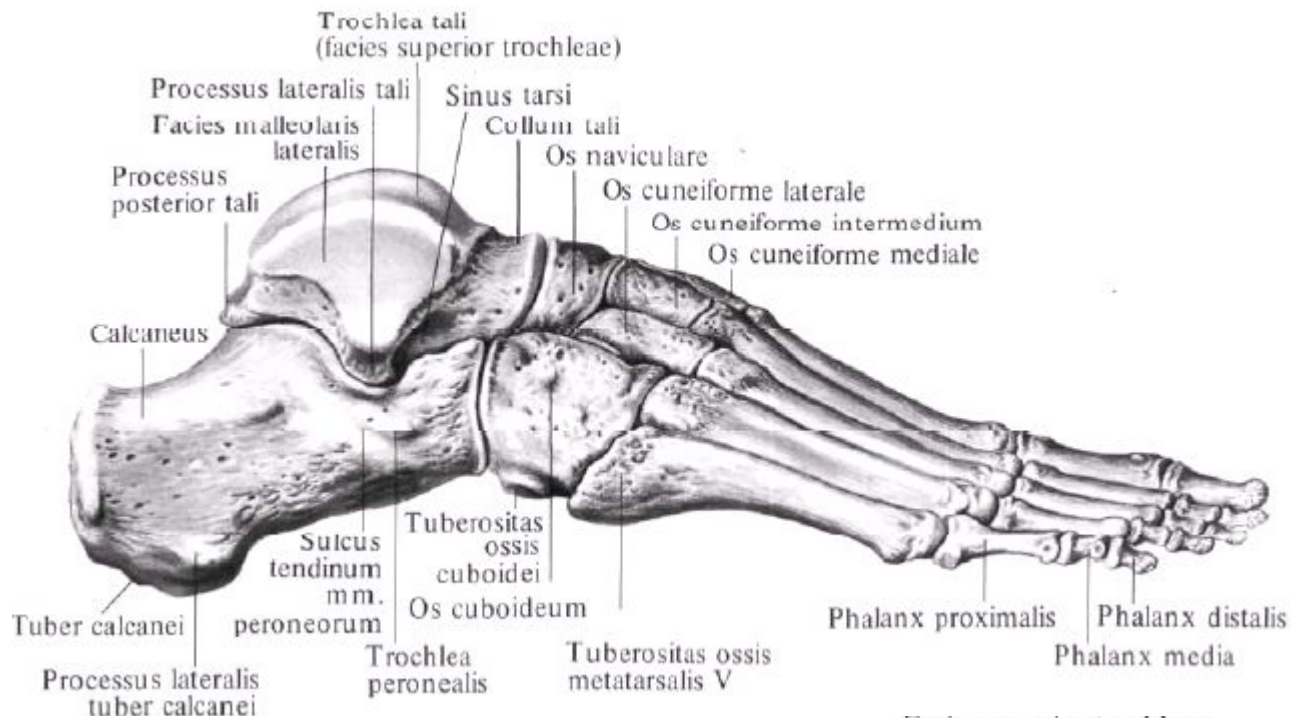

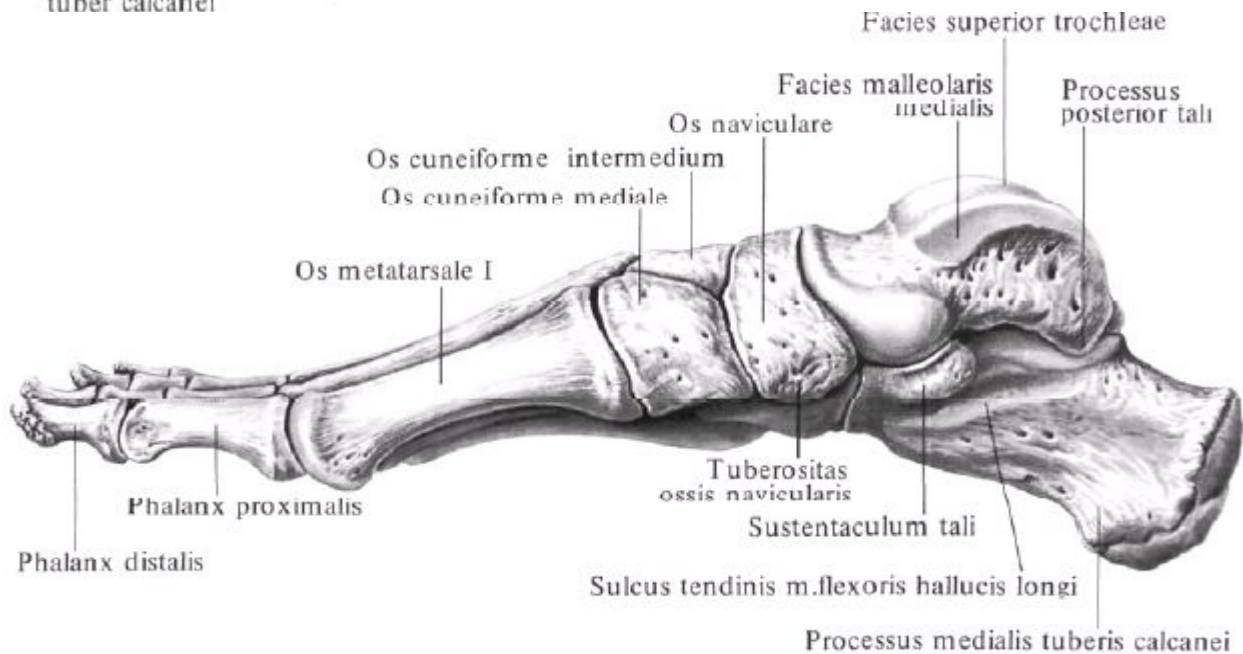

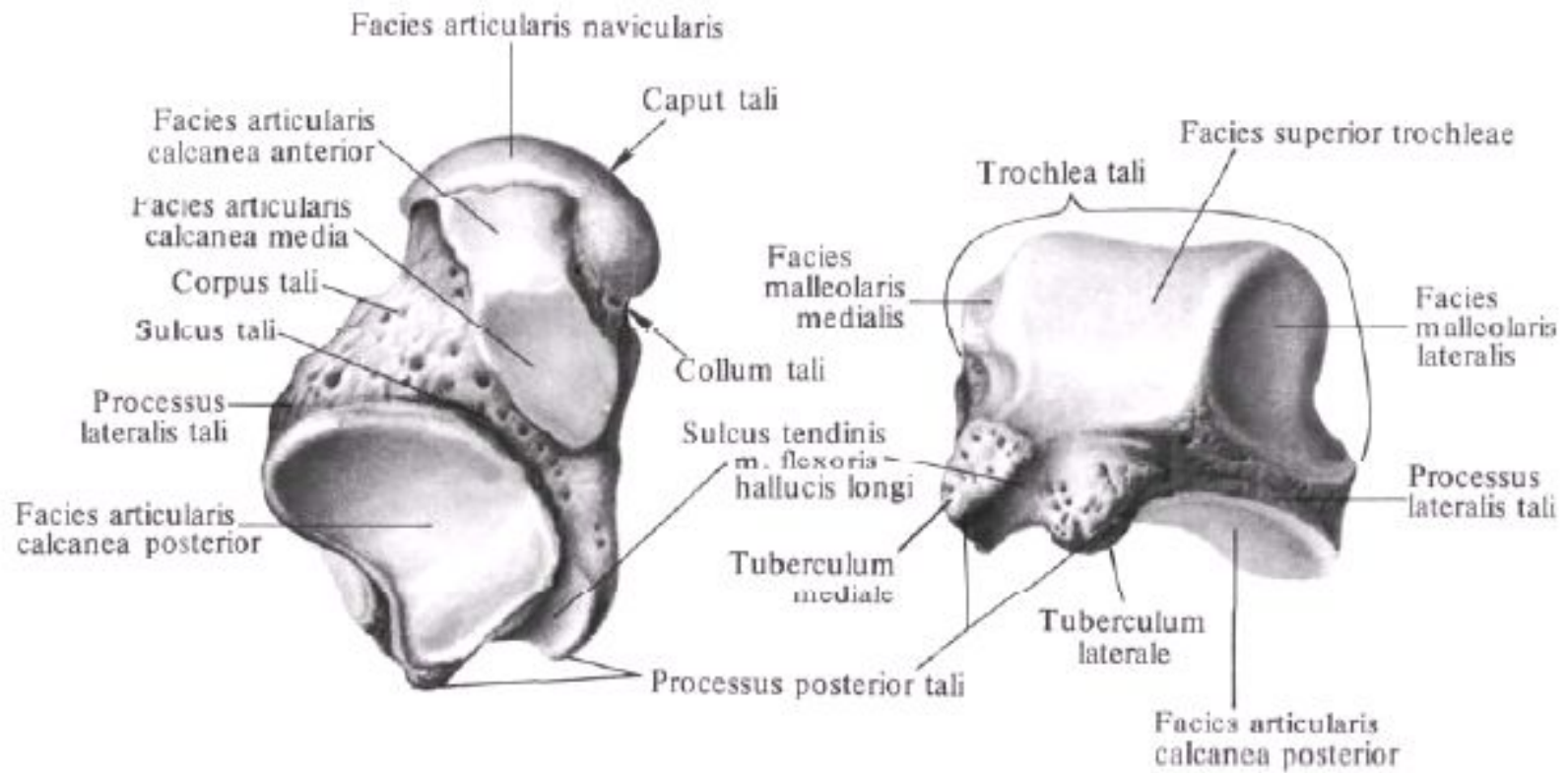

196



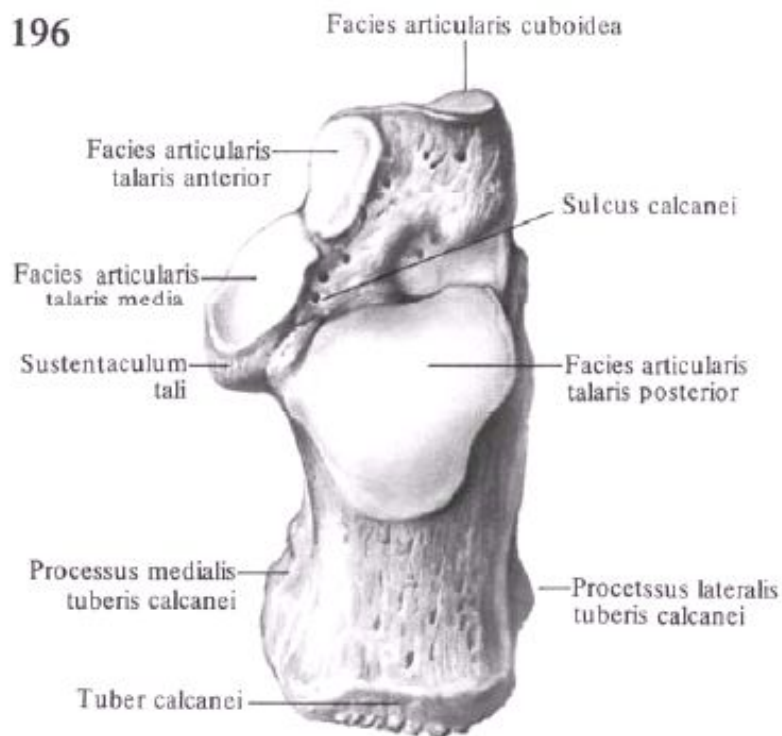

197





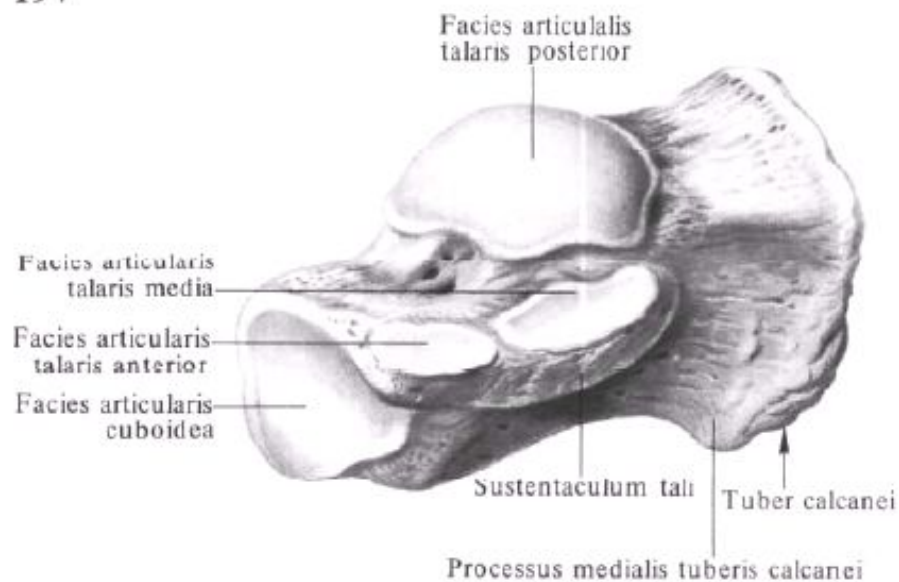

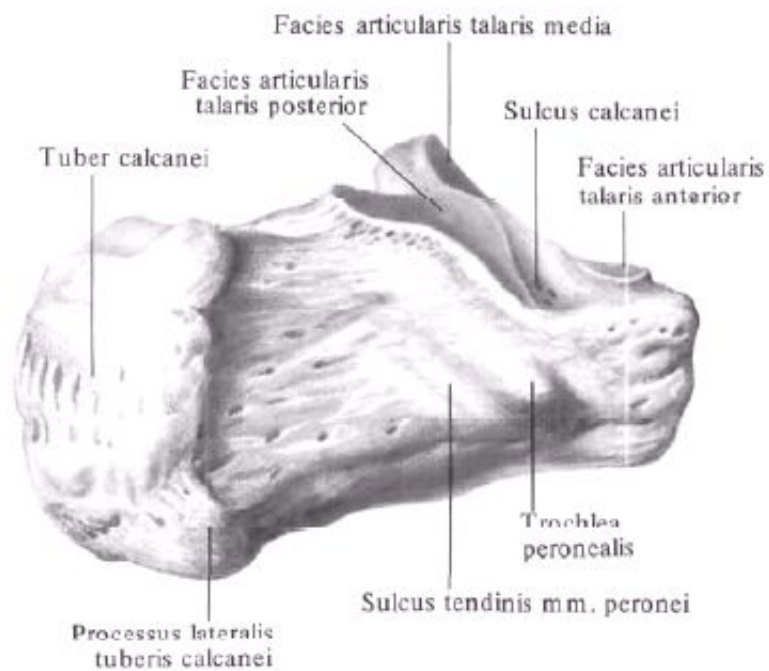

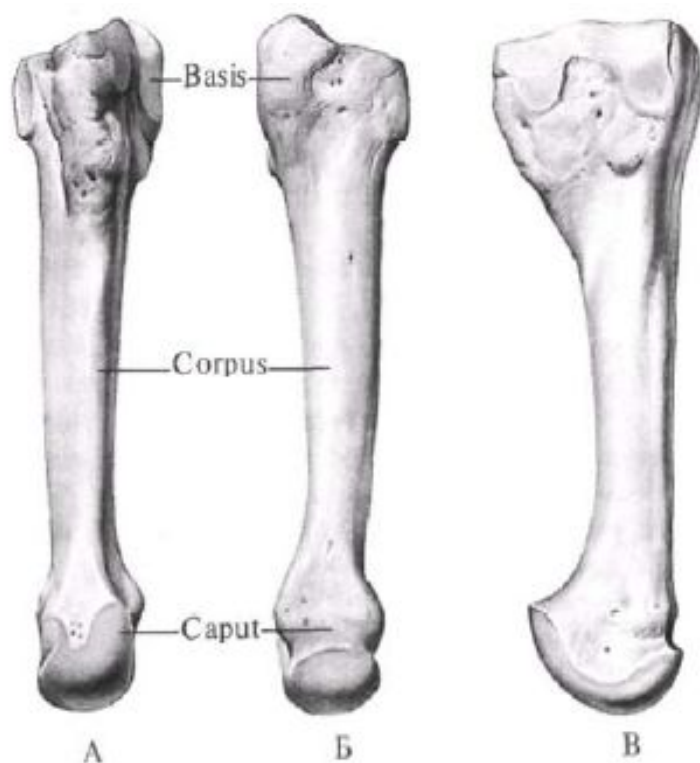

205. Плюсовая кость III, os metatarsale III, правая.

А – тыльная поверхность; Б – подошвенная поверхность; В – латеральная поверхность.



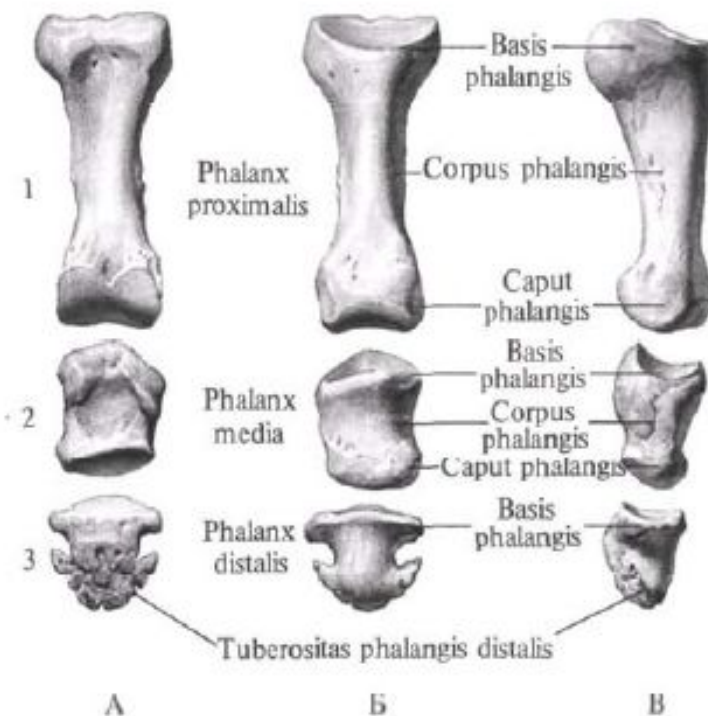

Фаланги III пальца стопы, правой.

1 – проксимальная; 2 – средняя; 3 – дистальная. А – тыльная поверхность; Б – подошвенная поверхность; В – латеральная поверхность.