Нервы и Сосуды Верхней Конечности

VISIBLE  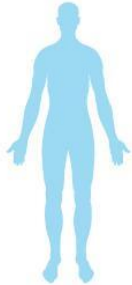 BODY™

nn. Supraclaviculares



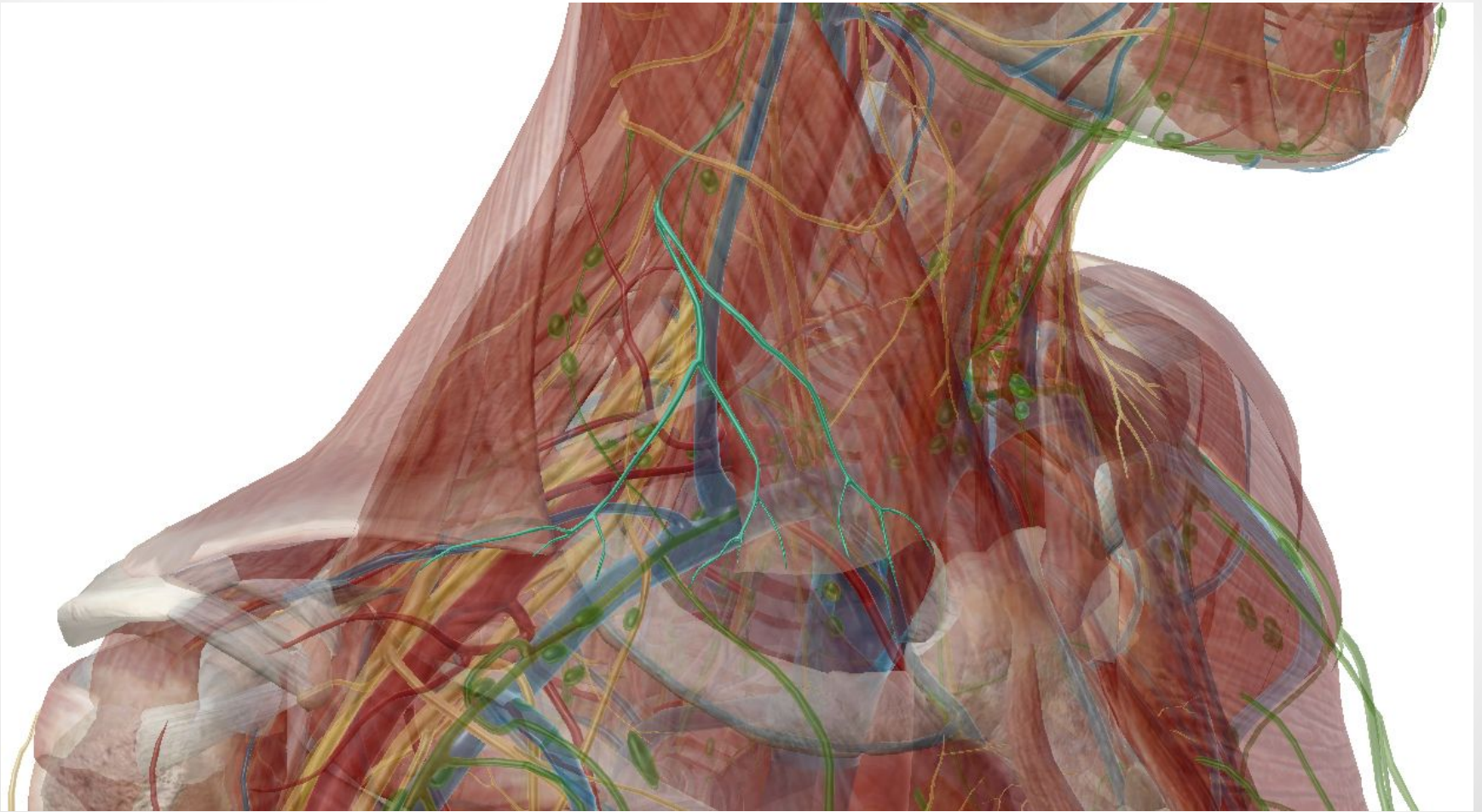

nn. Intercostales



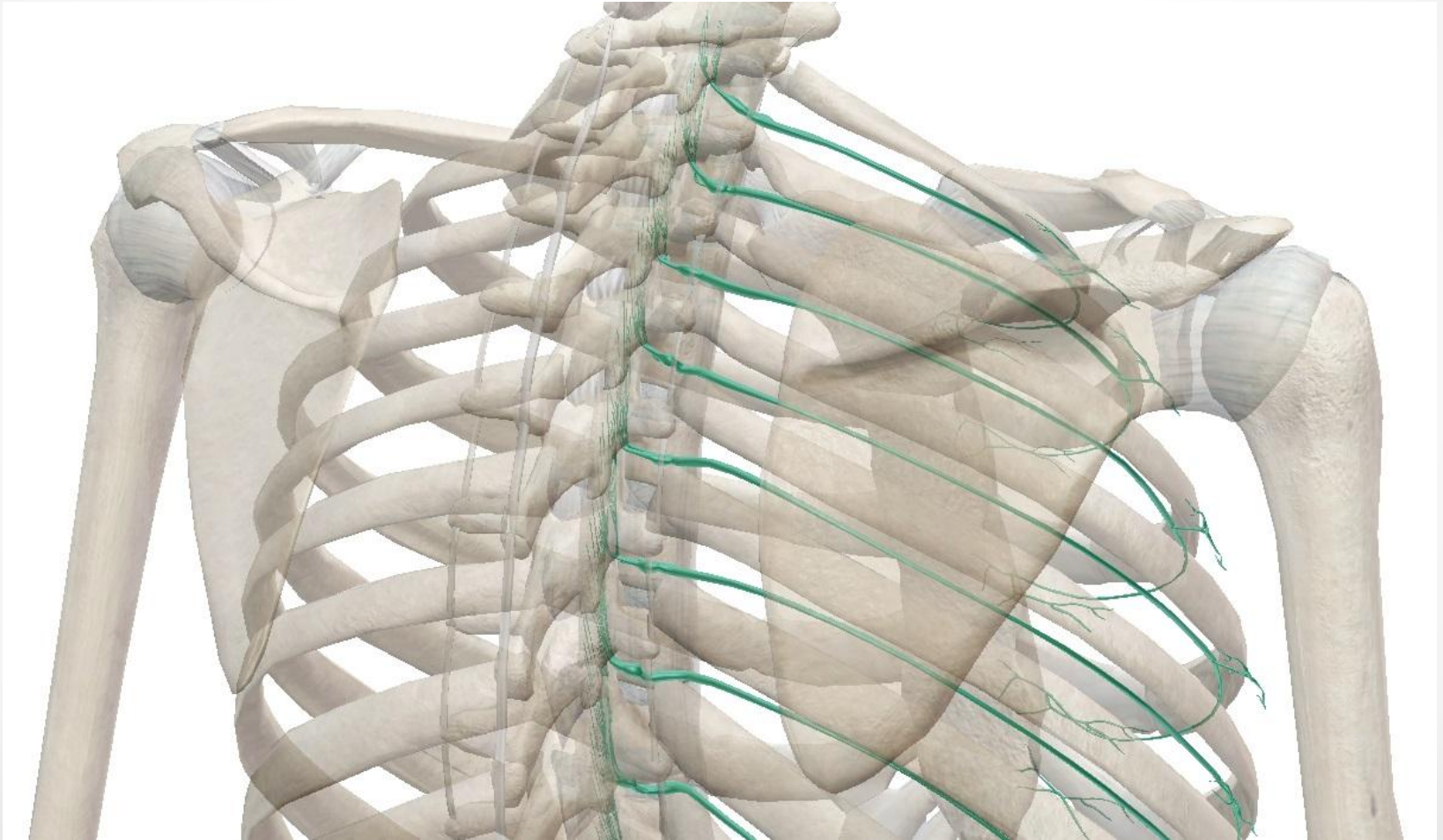

v. Cephalica



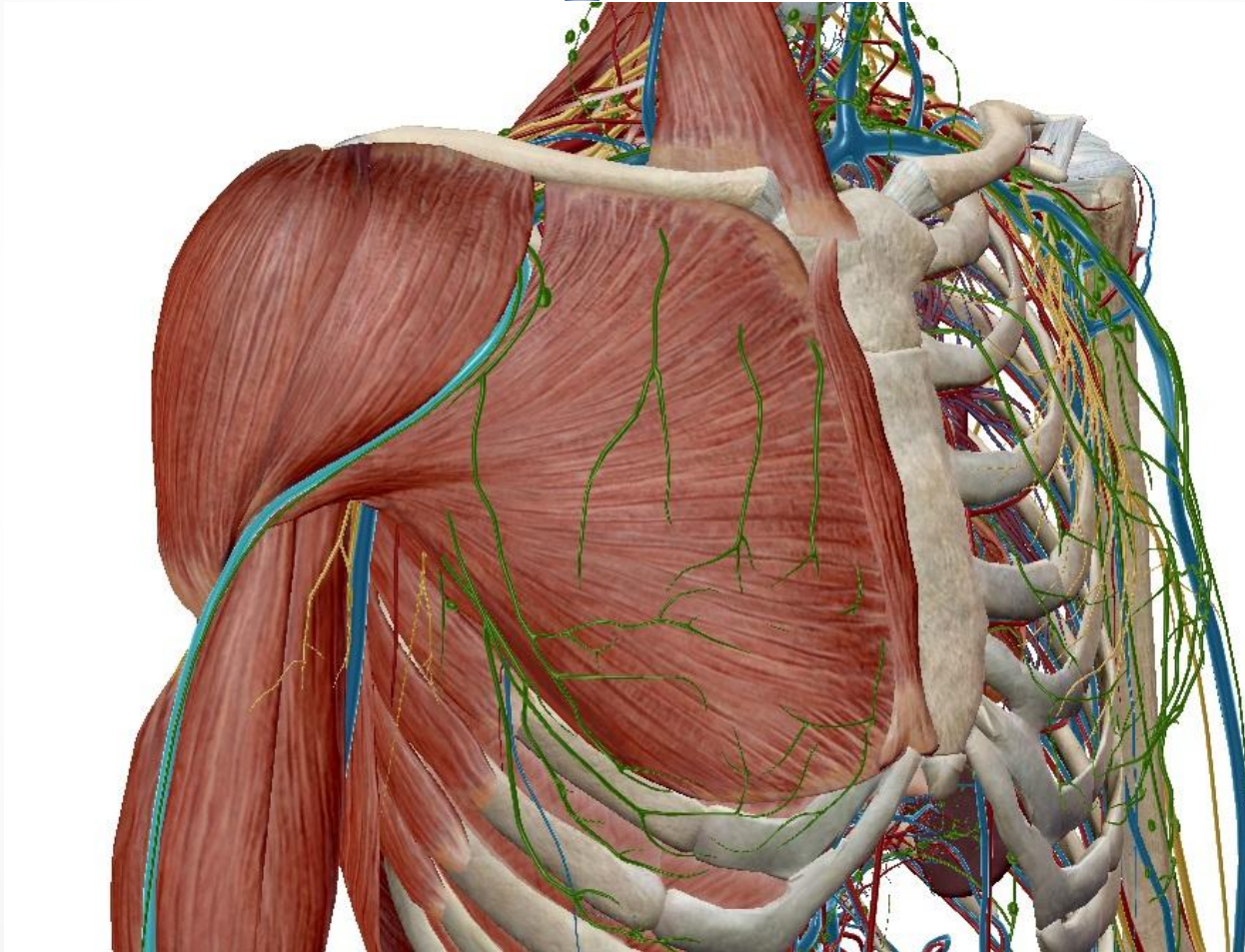

Trigonum Clavipectorale



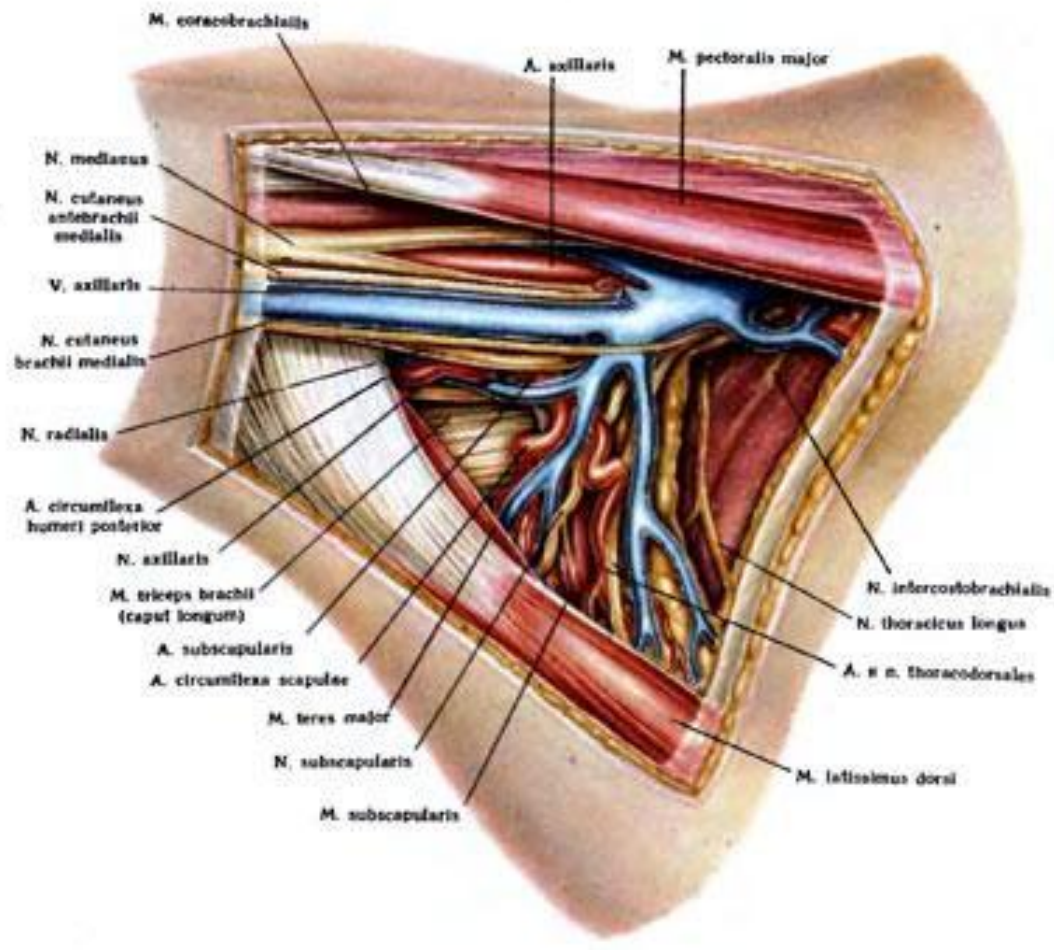

v. Cephalica впадает в v. Axillaris

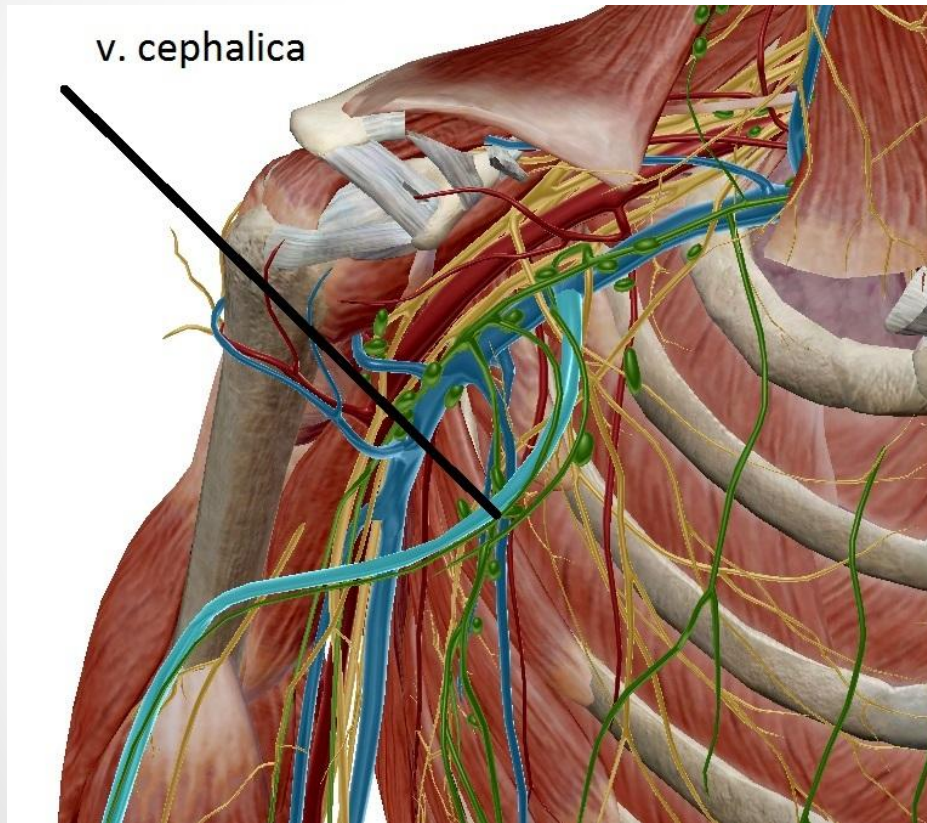

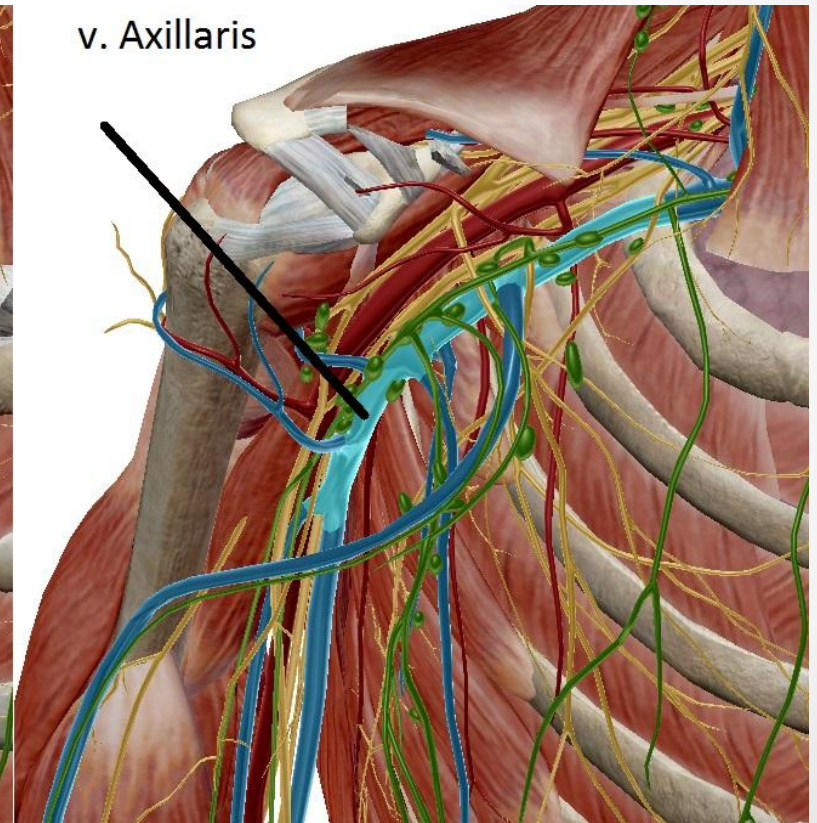

a. et v. Subclavia

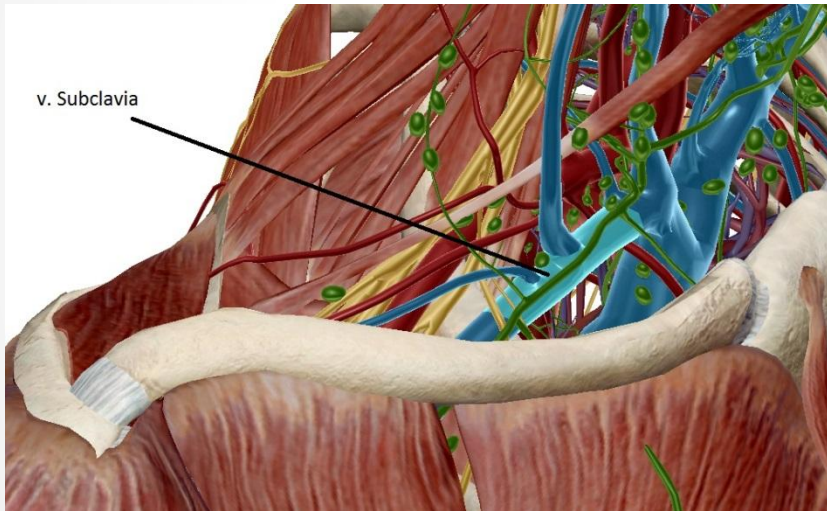

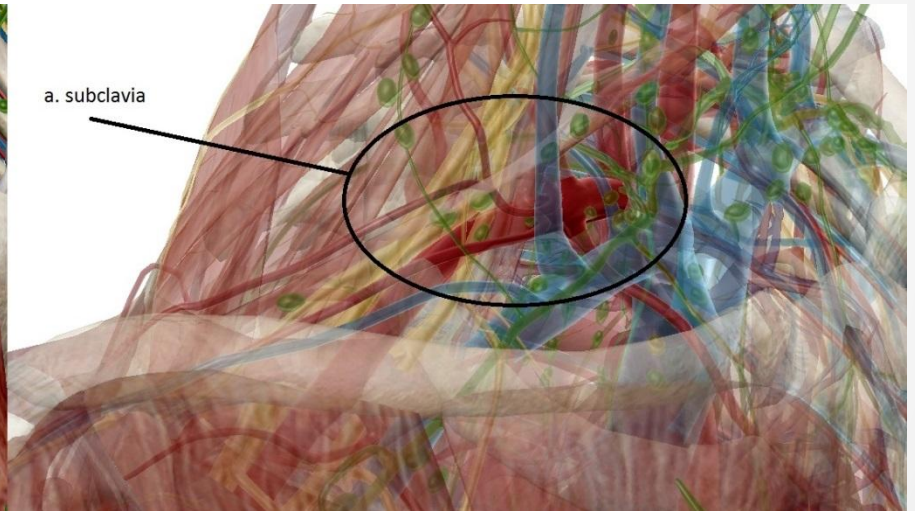

Проекция подмышечной артерии и вены

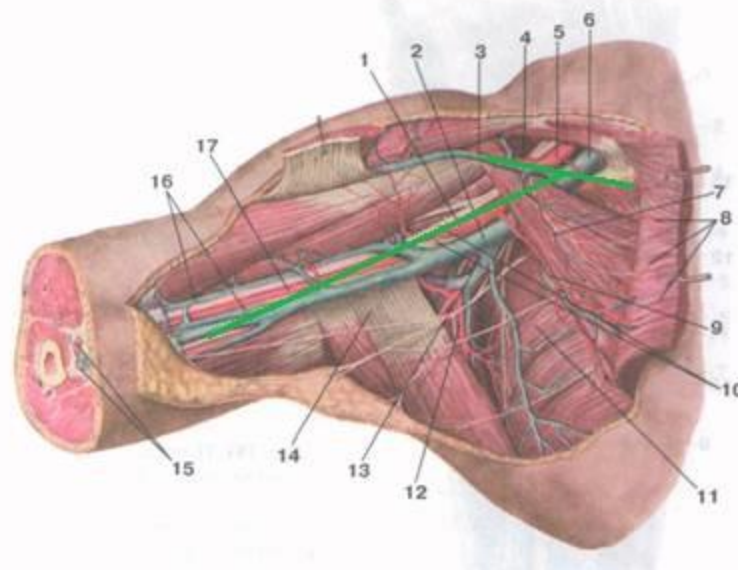

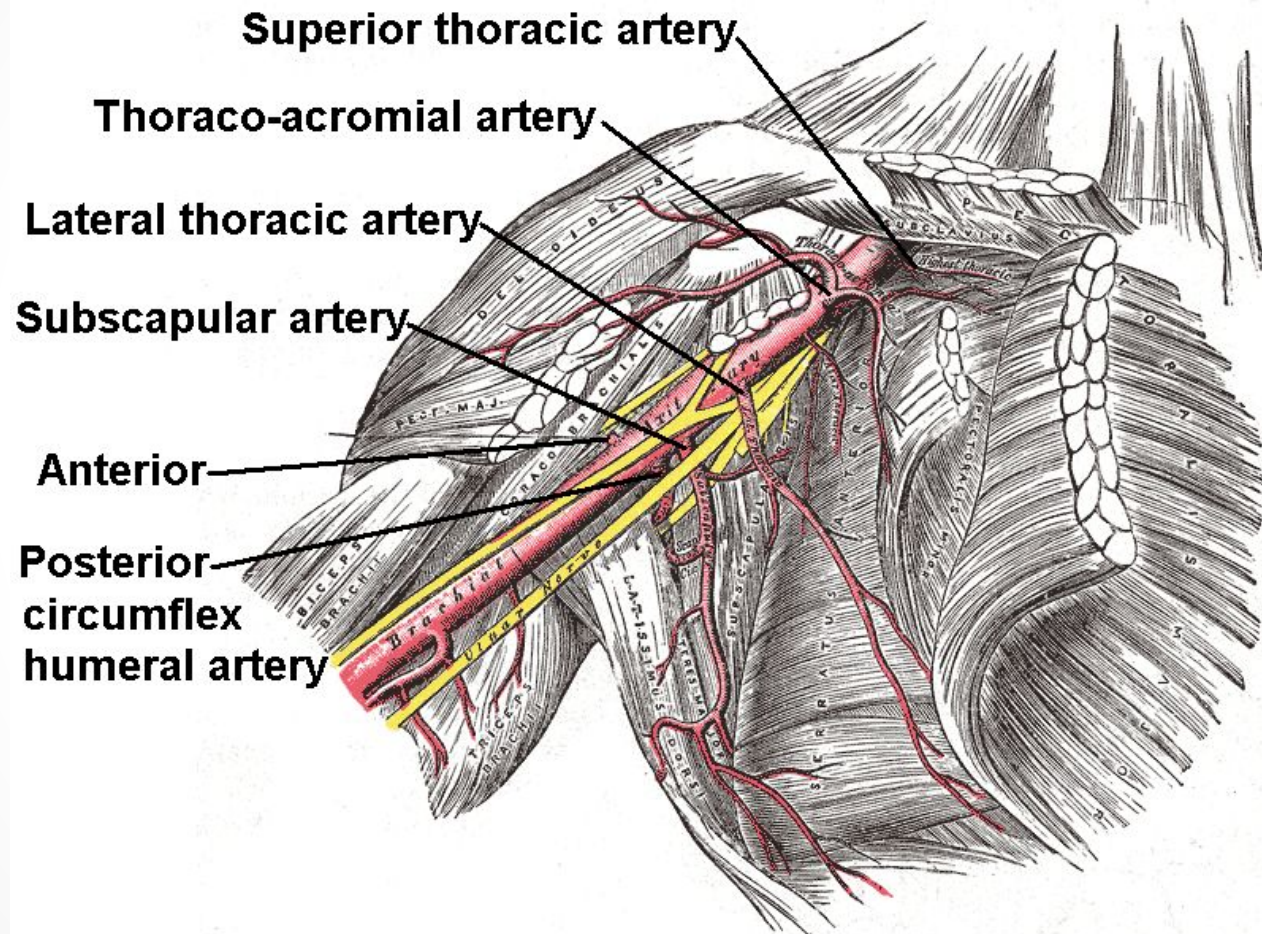

a. Thoracoacromialis r. Acromialis



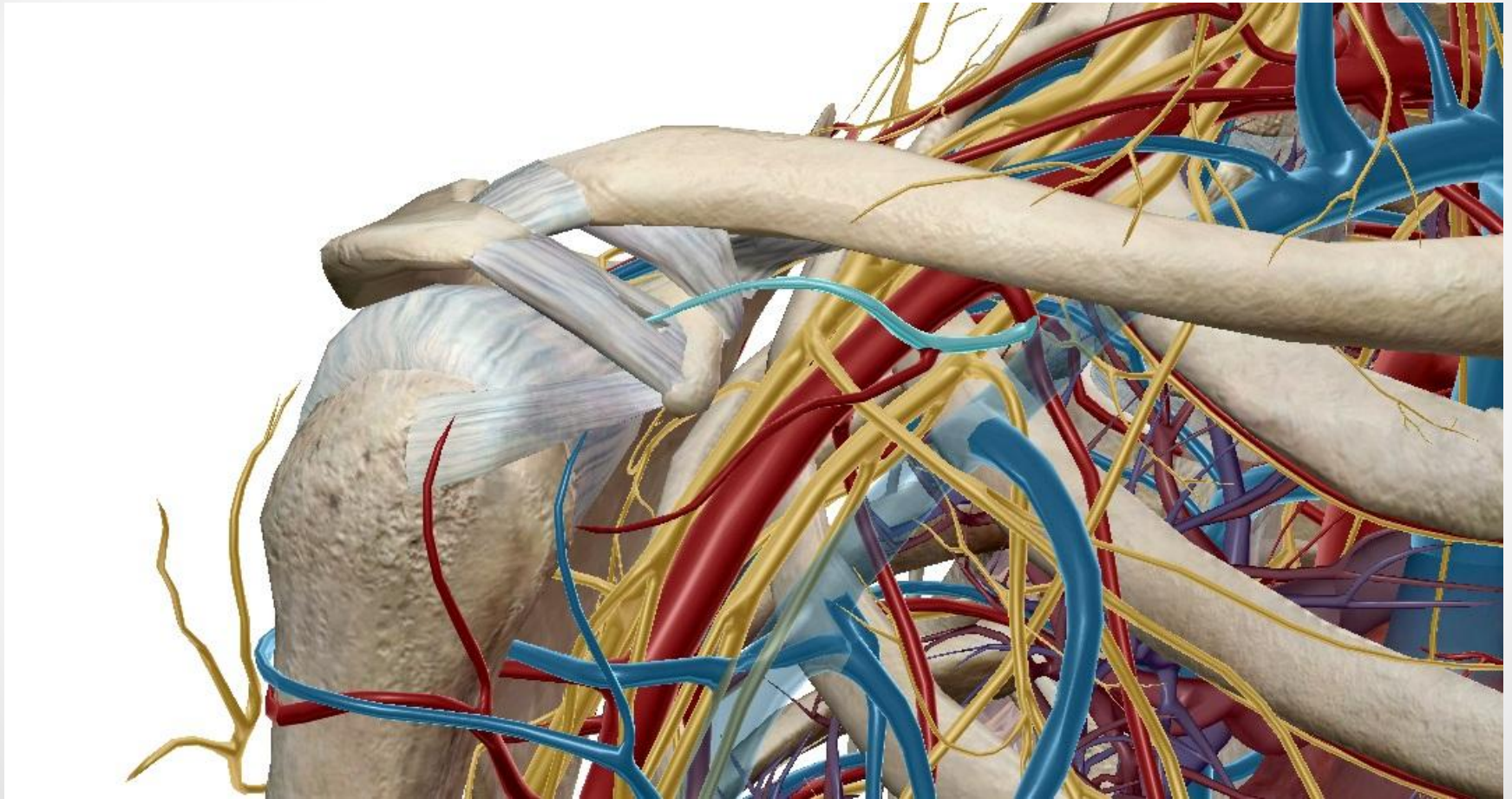

a. Thoracoacromialis r. Pectoralis



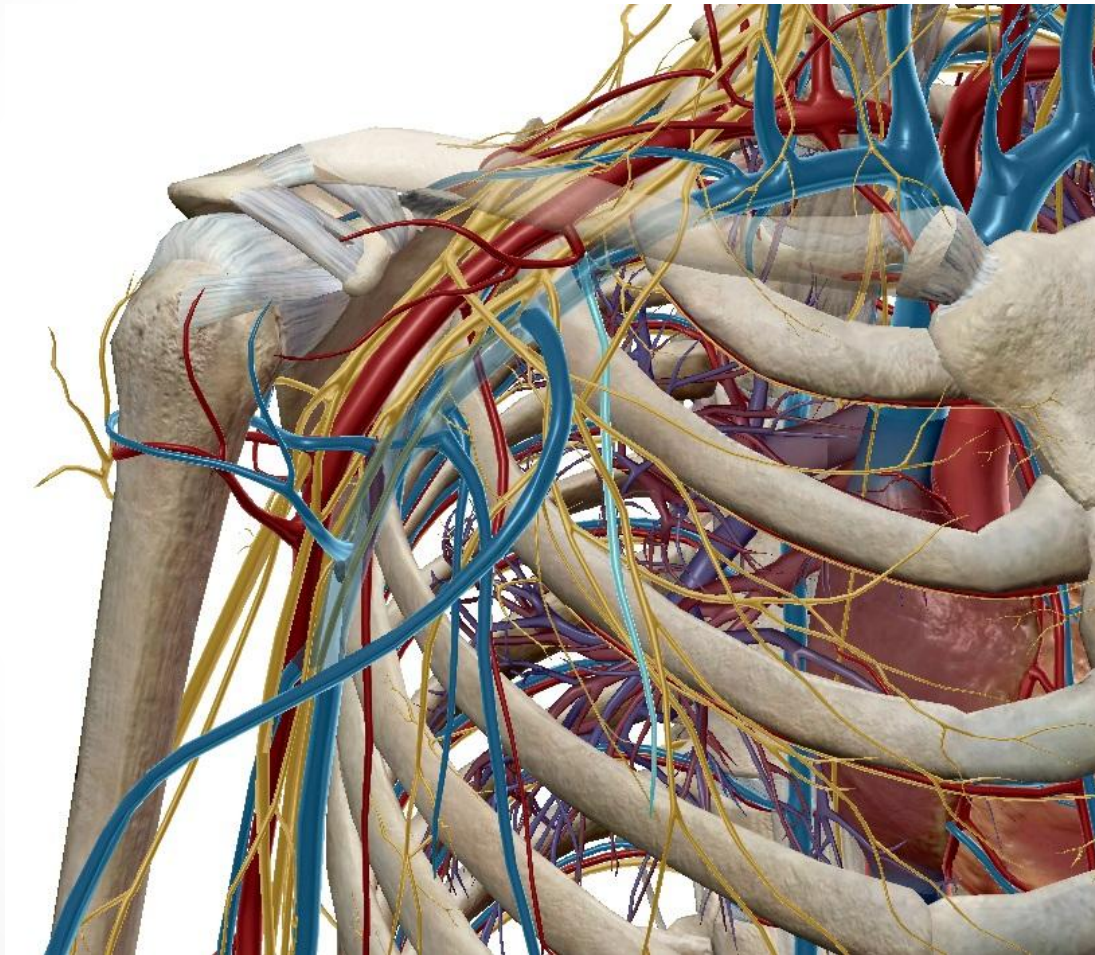

a. Thoracoacromialis r. Deltoideus



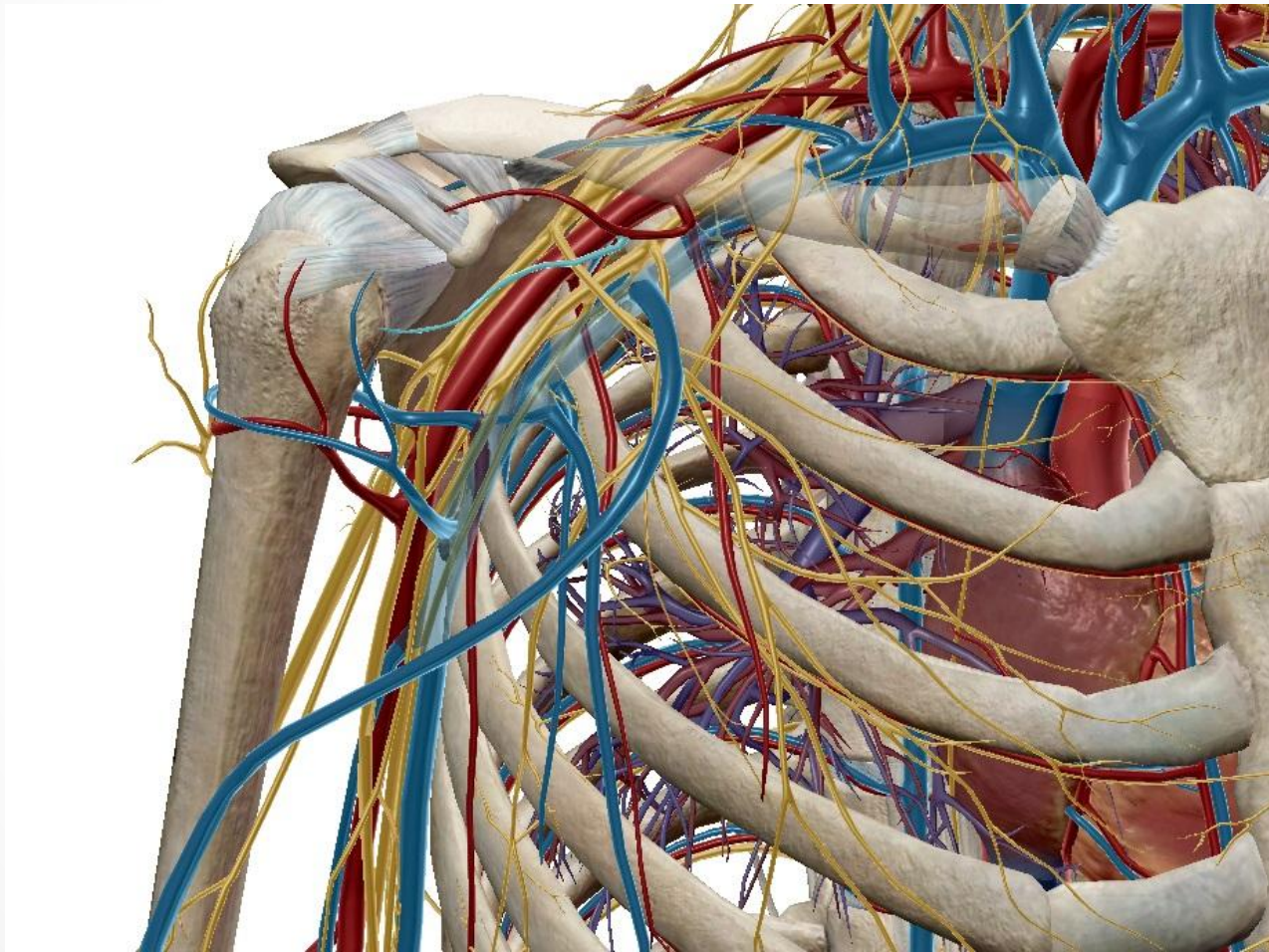

v. Axillaris



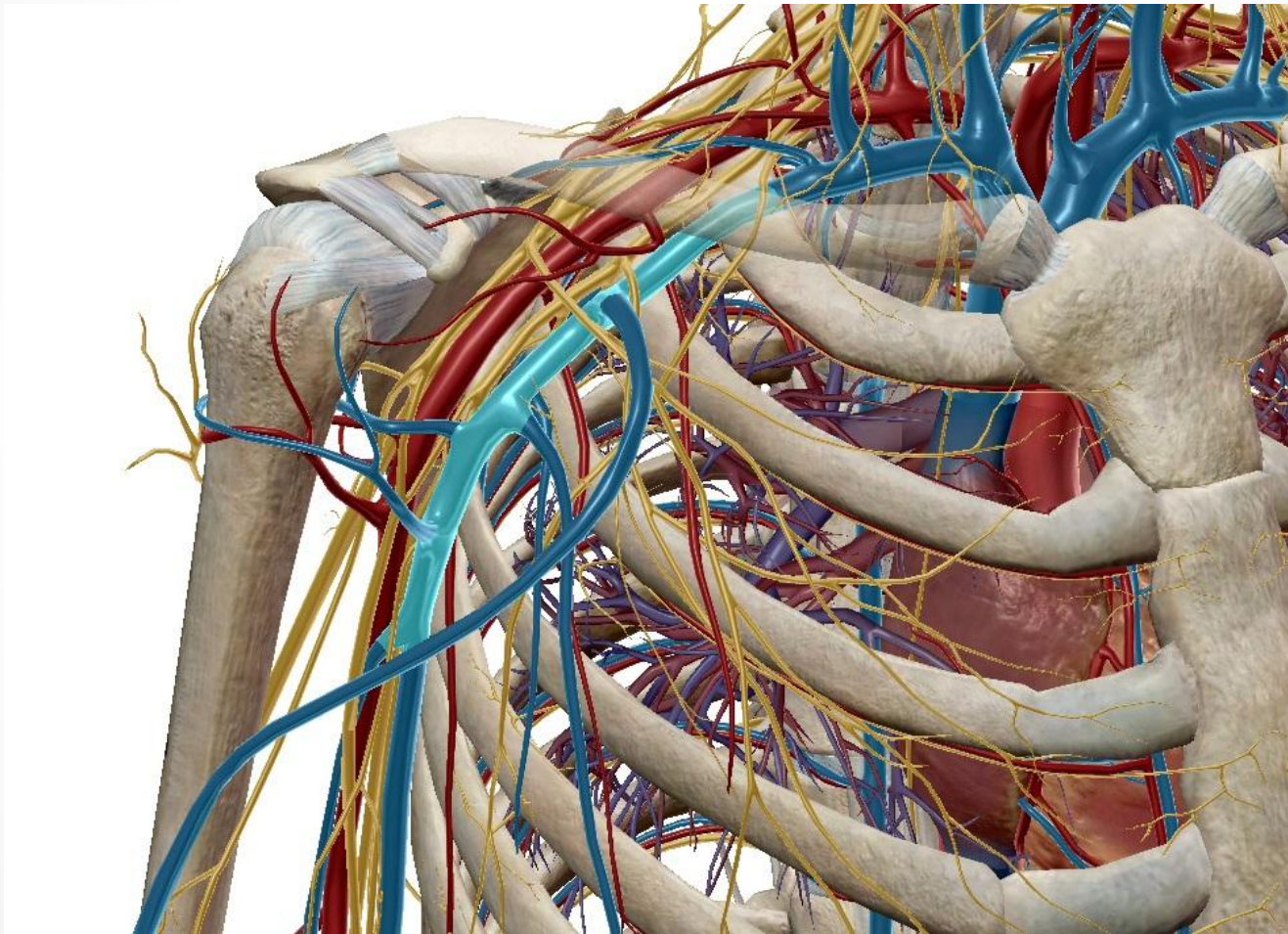

nn. Pectoralis medialis



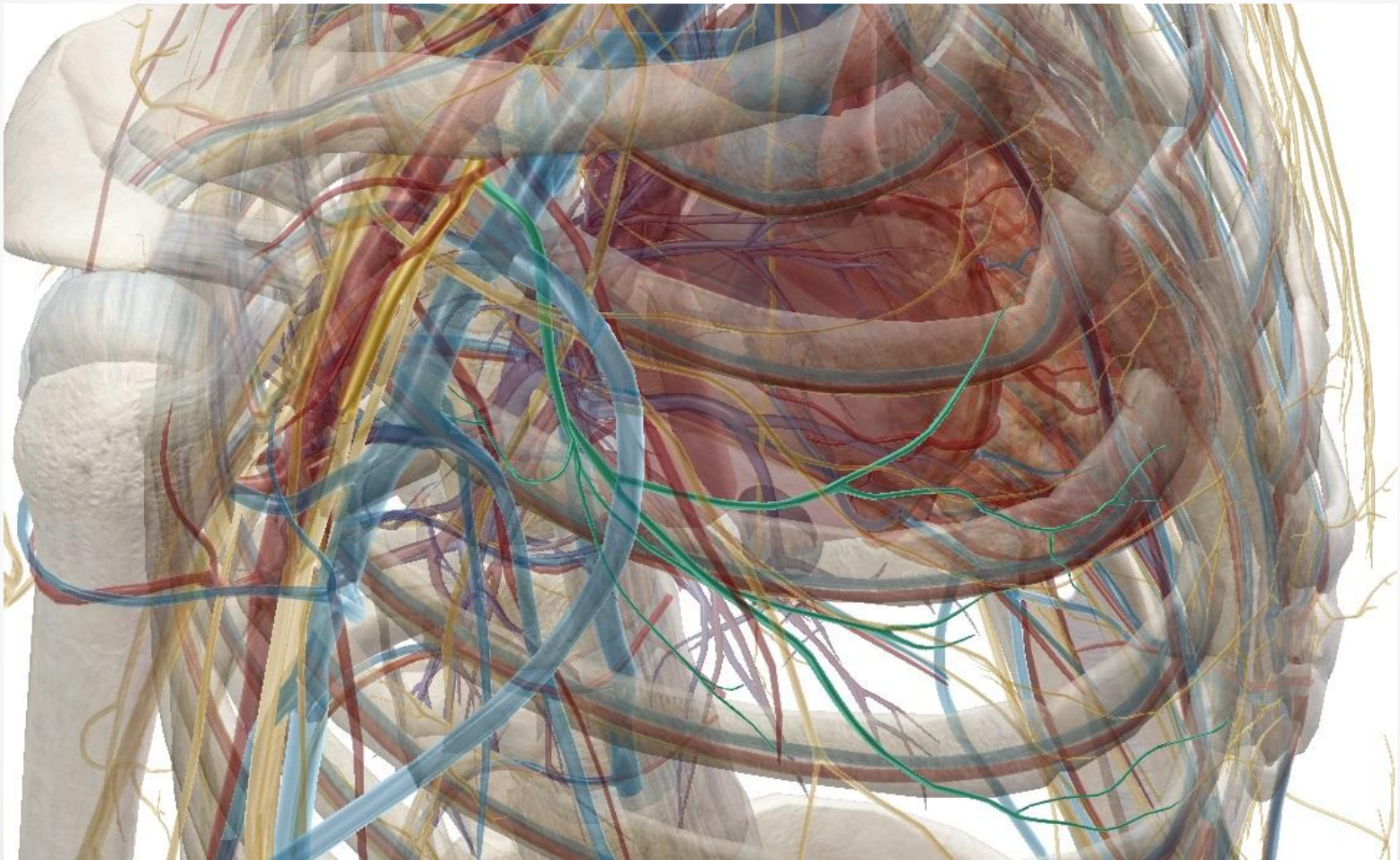

nn. Pectoralis lateralis



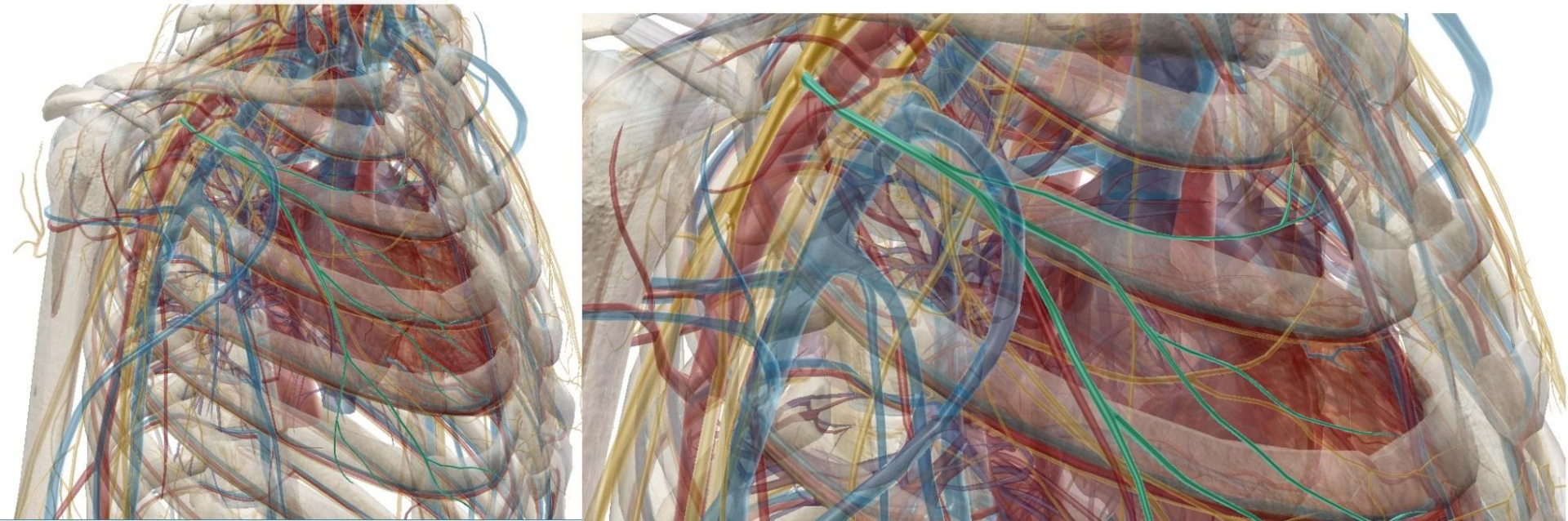

Nodi Lymphatici axillares

