Костно-связочно-мышечный аппарат таза. Размеры таза.

Размеры, индивидуальные особенности, значение в акушерской практике. Стенки таза, слабые места.

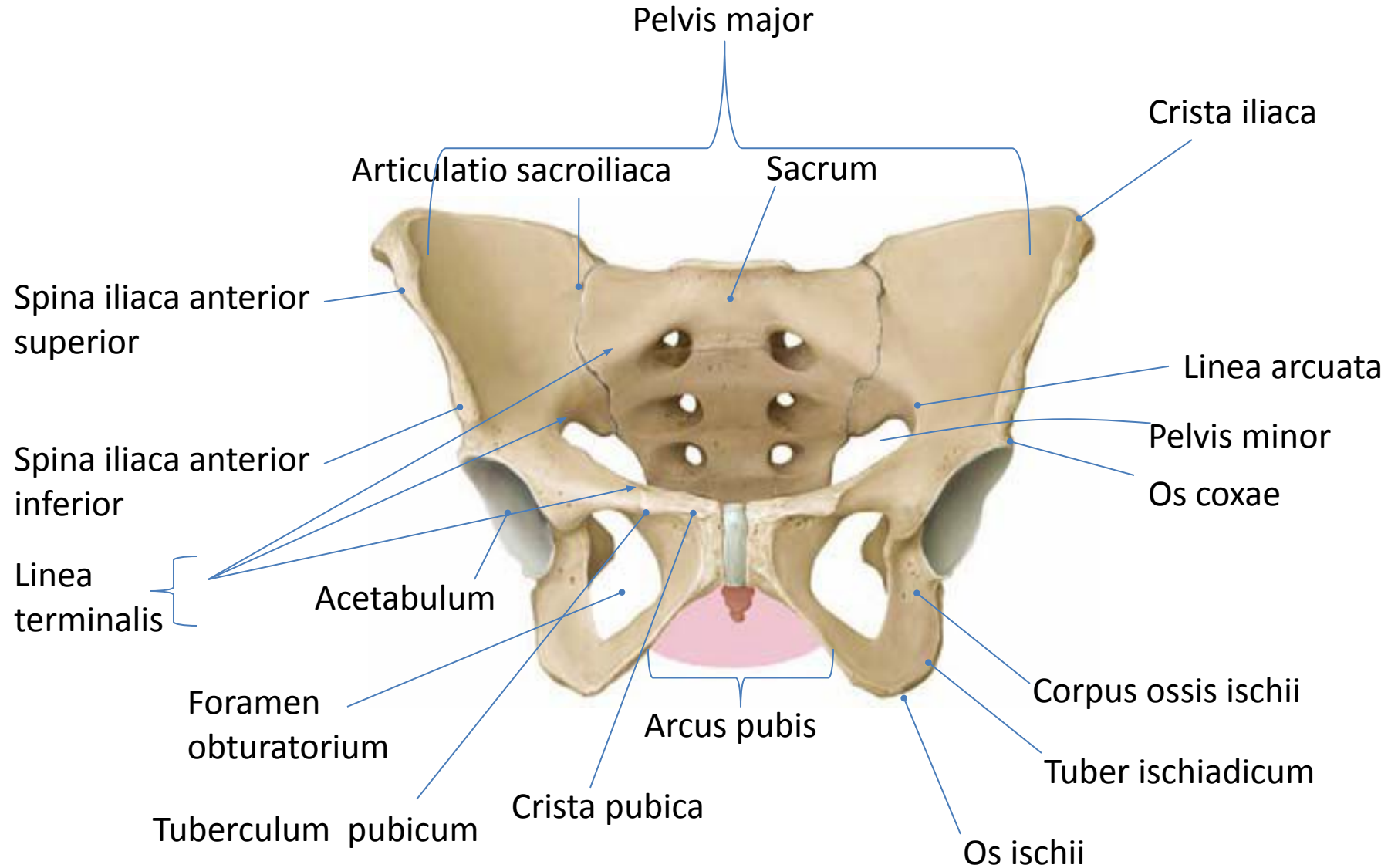

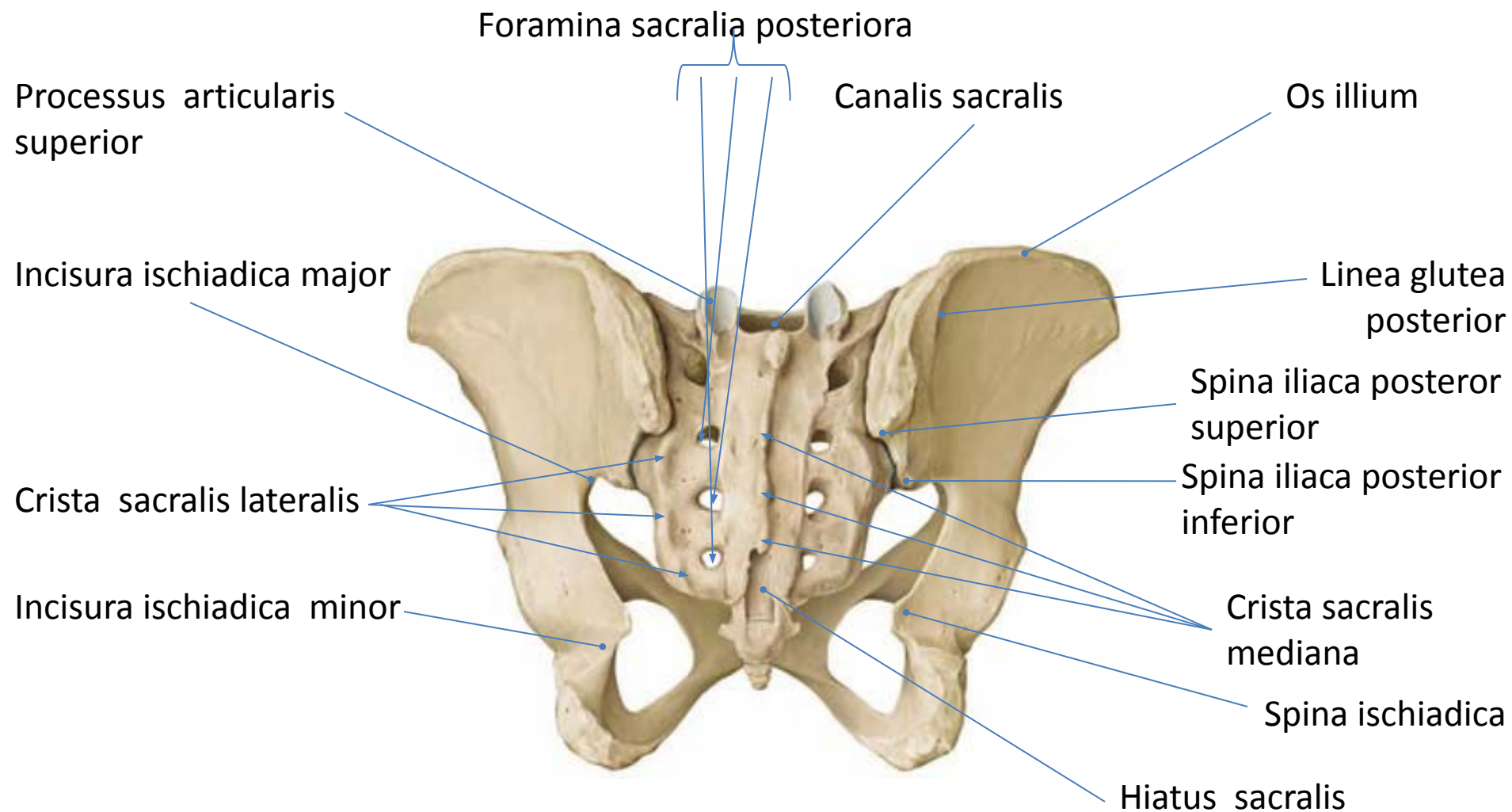

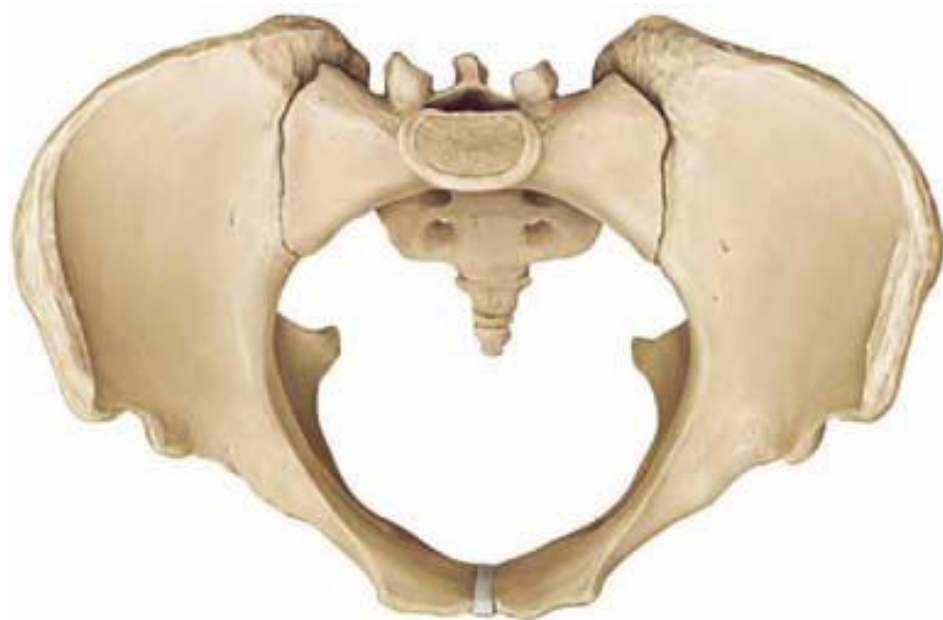

Red:
female pelvis

Gray:
male pelvis

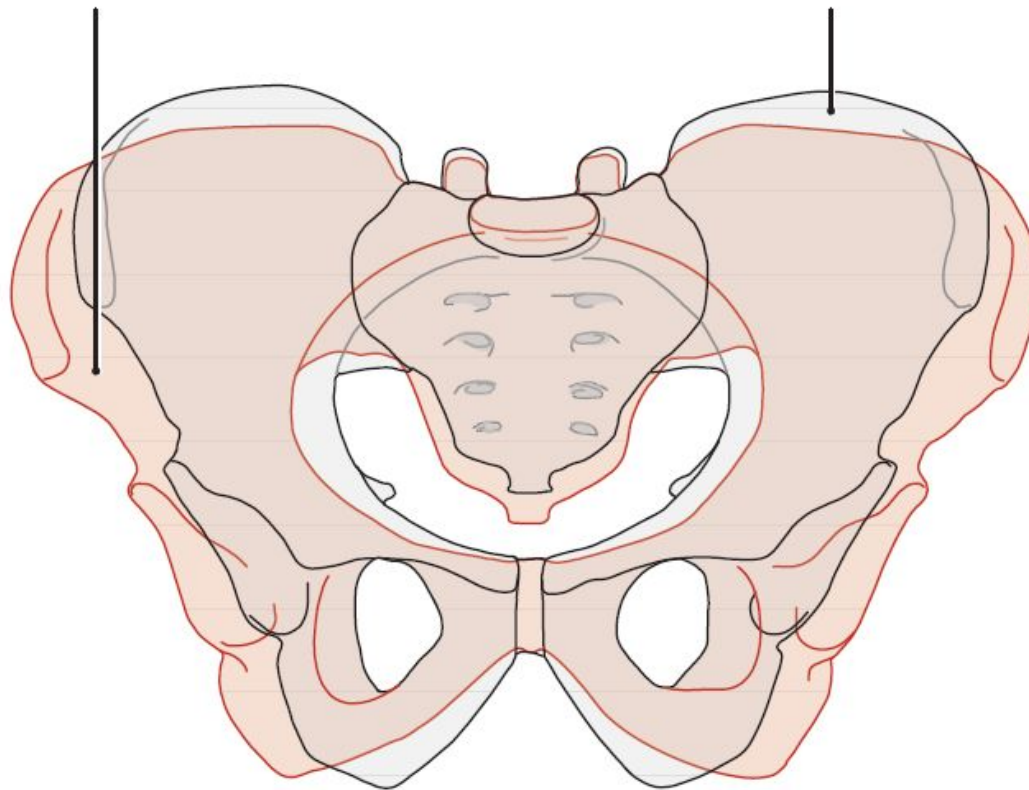

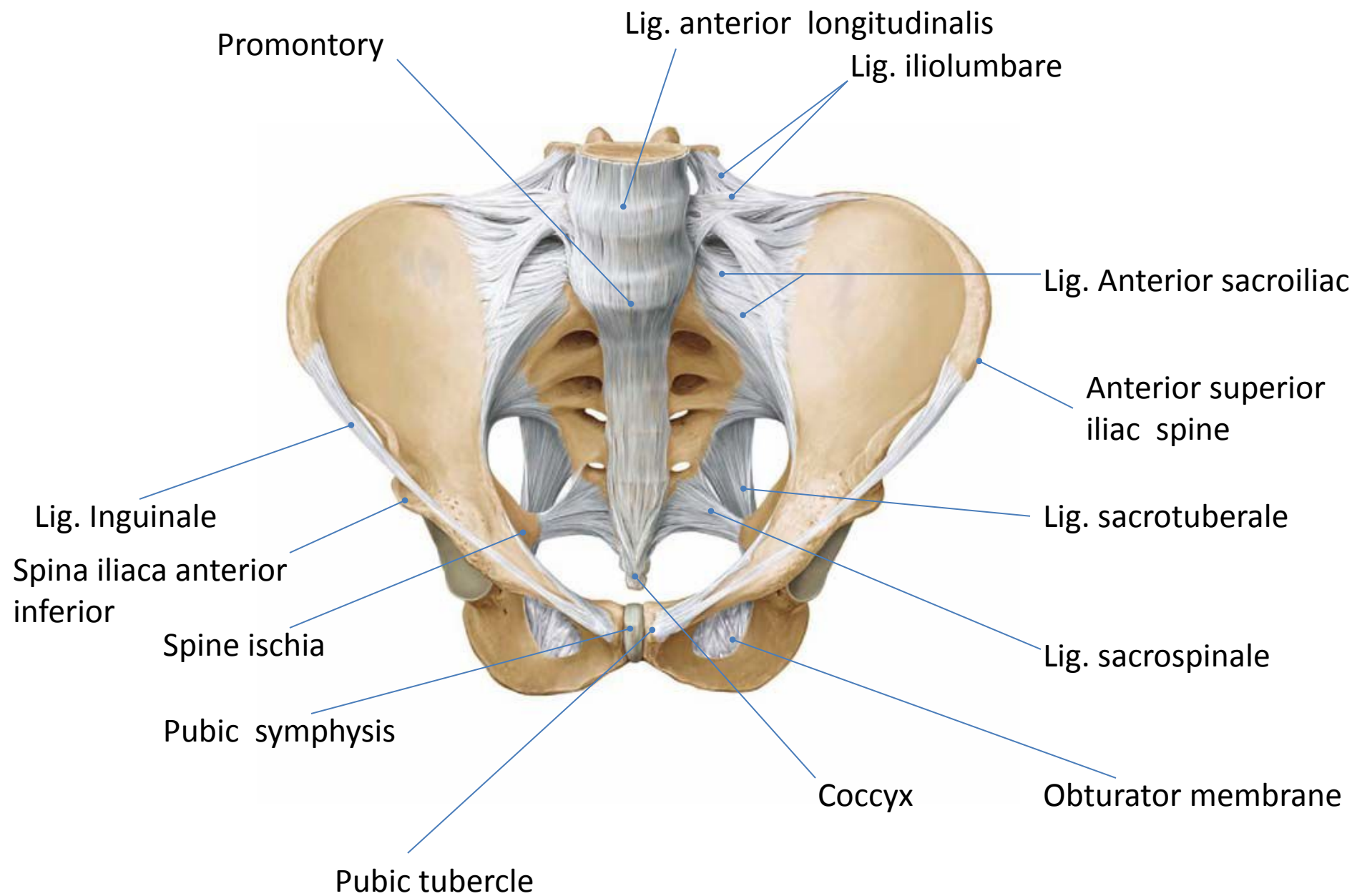

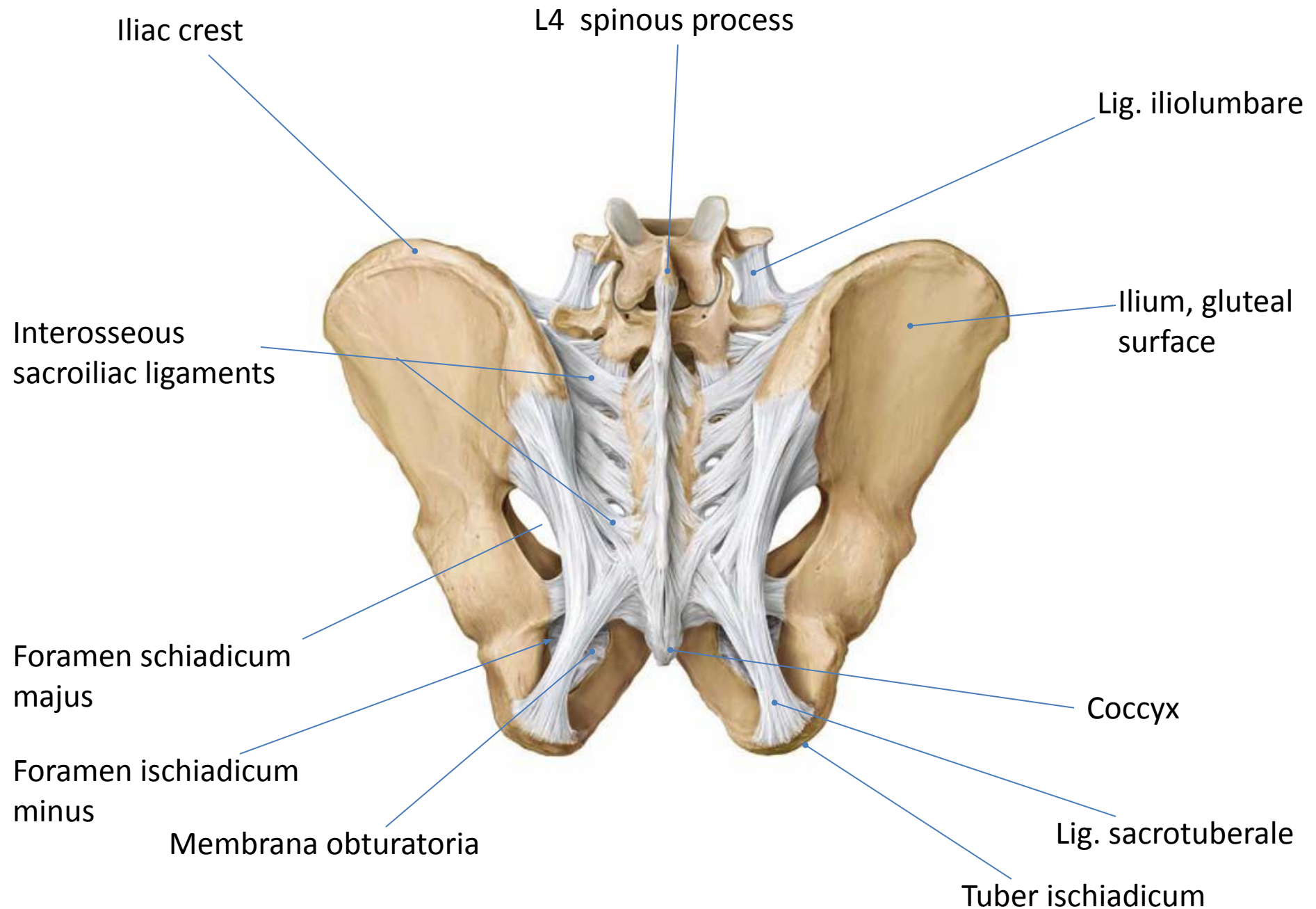

Правая тазовая кость, вид изнутри



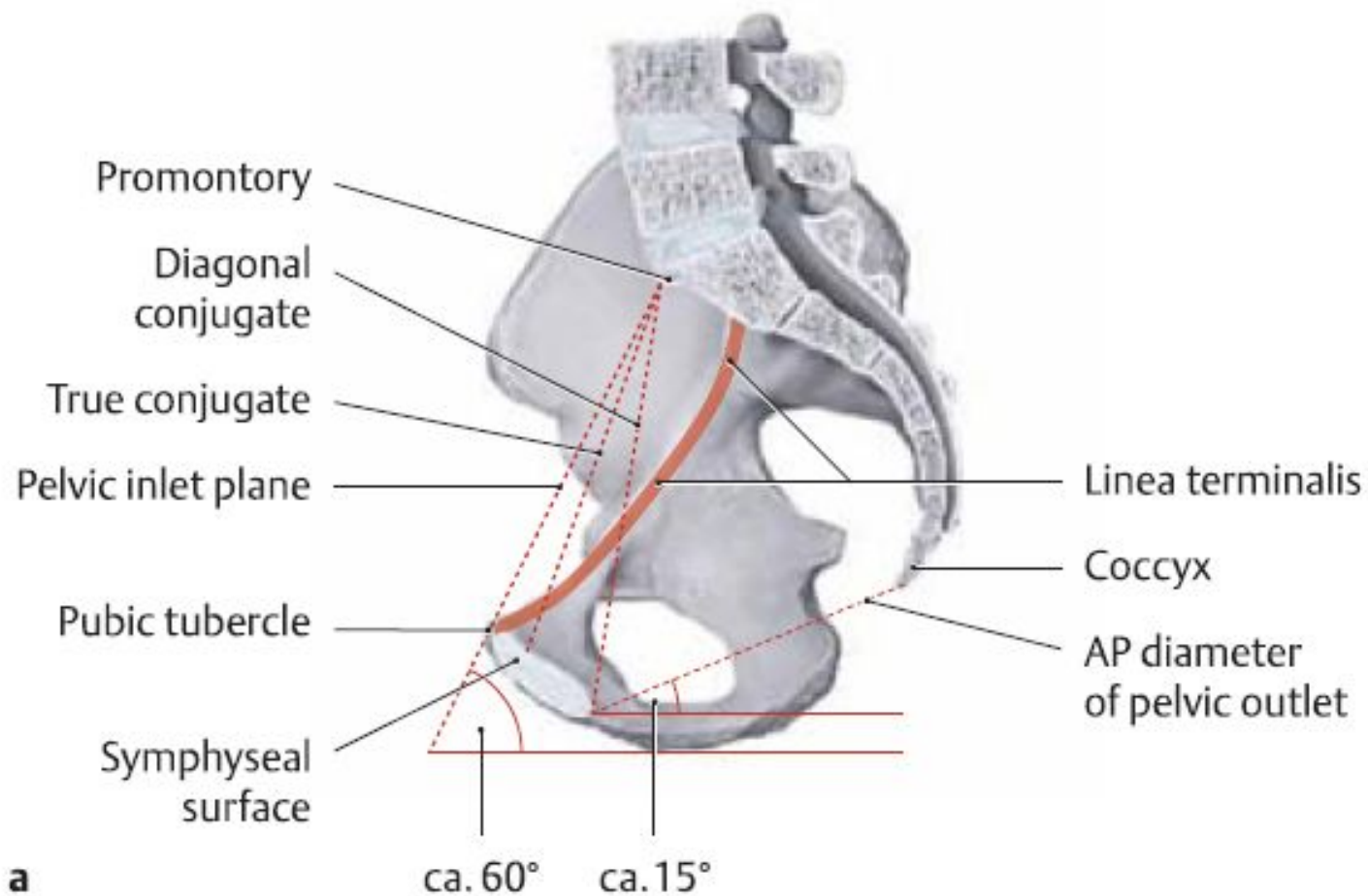

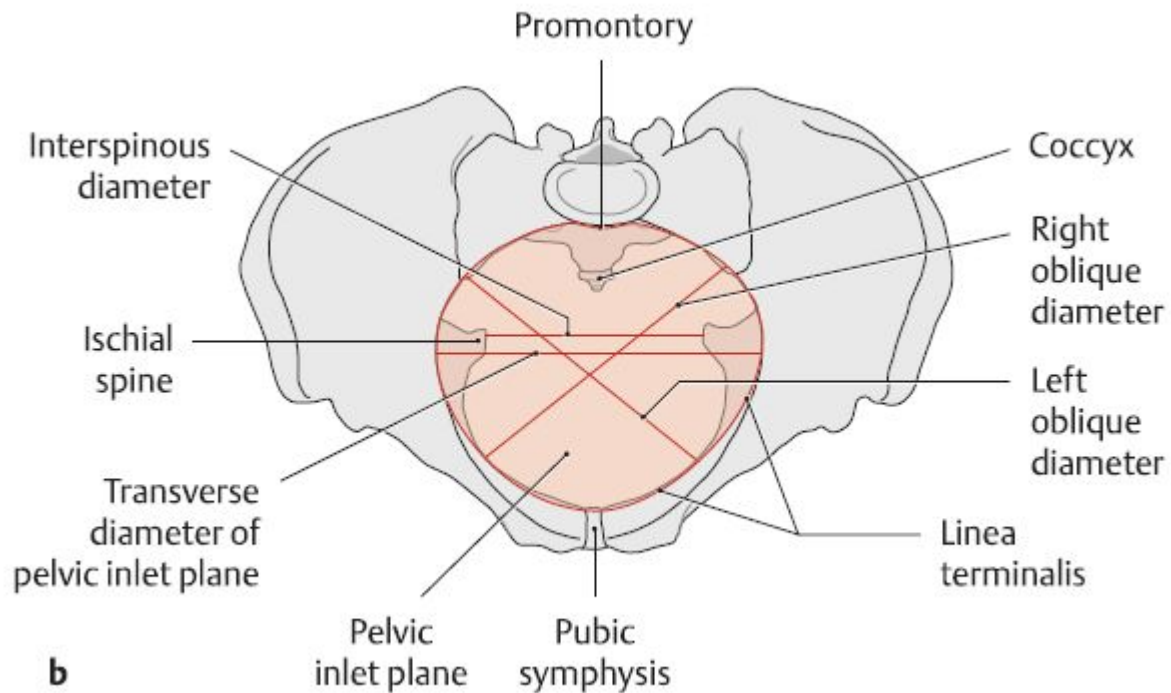

Женский и мужской таз, вид сверху

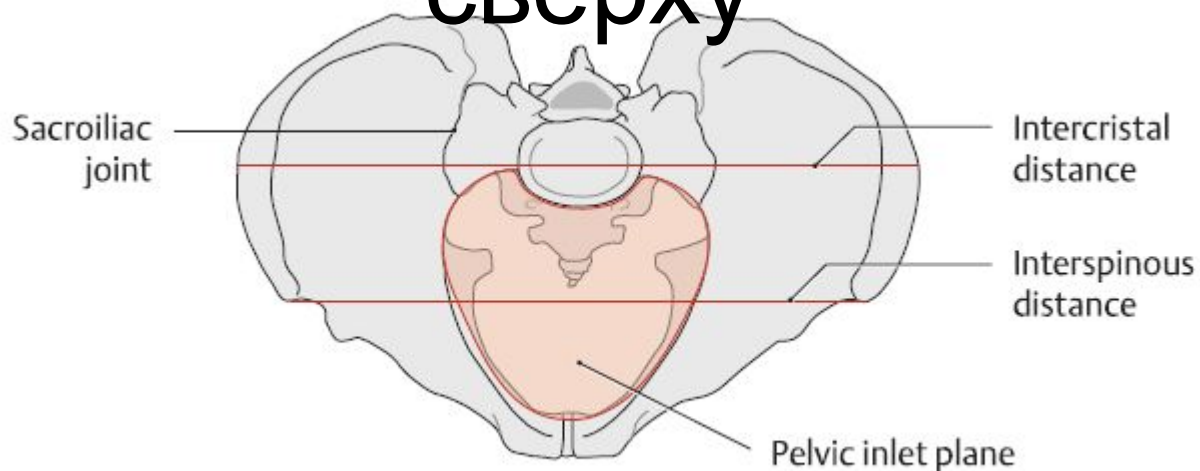

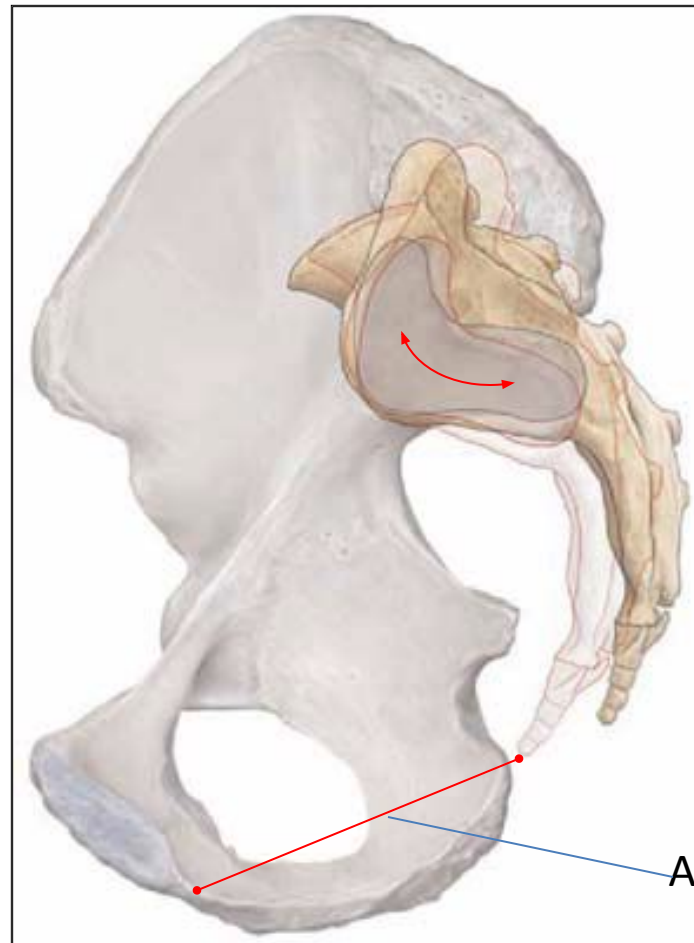

AP diameter of pelvis
outlet



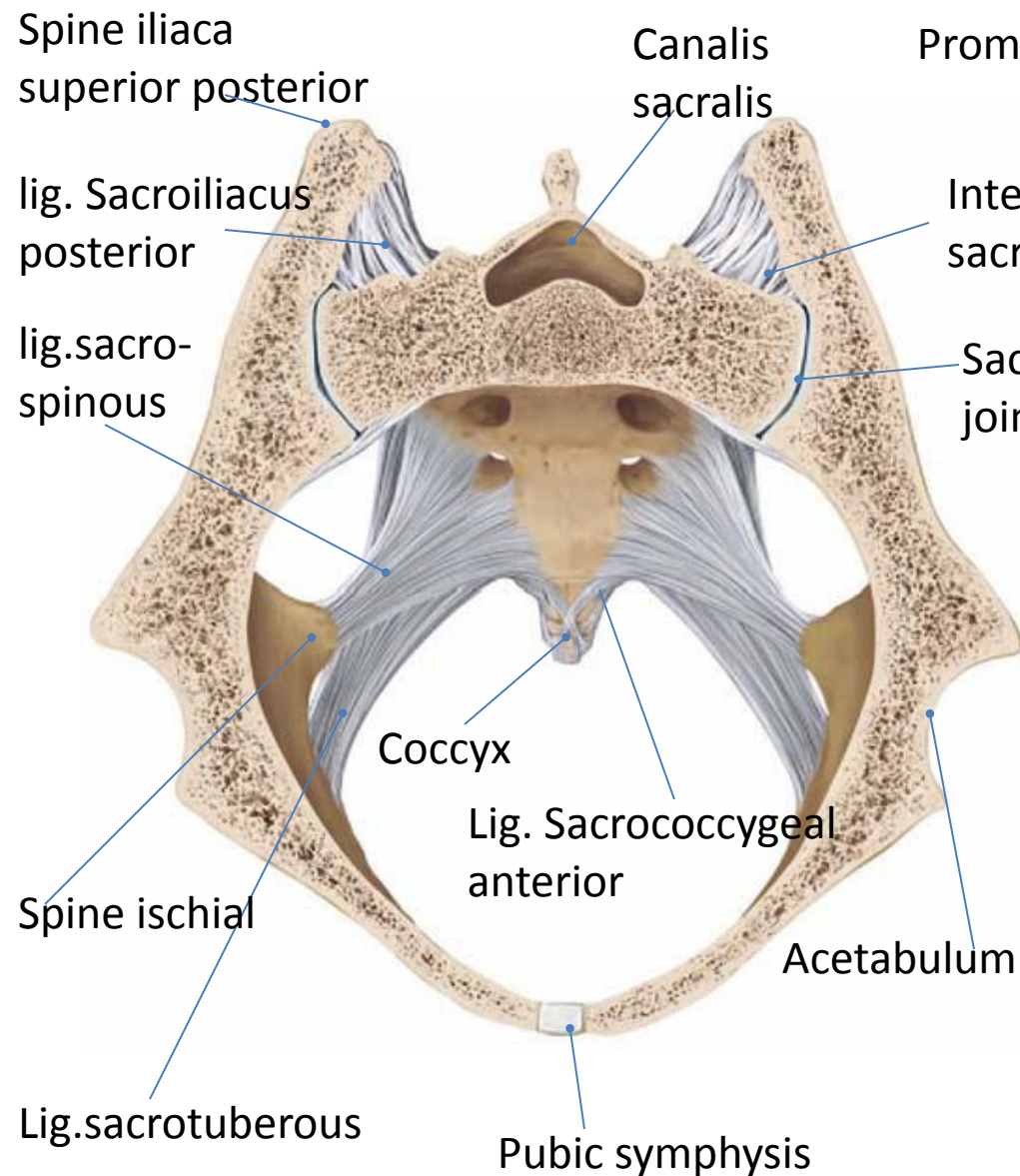

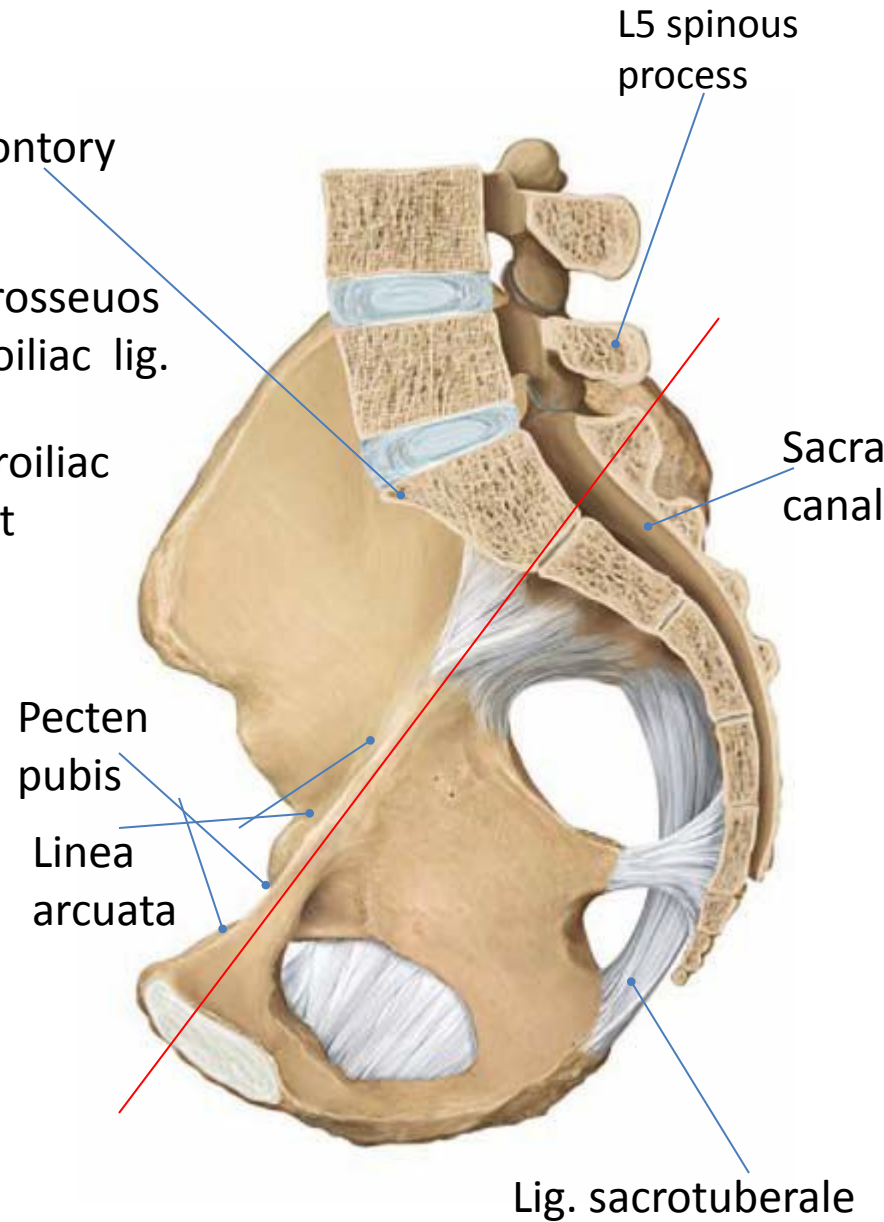

Слабые места таза



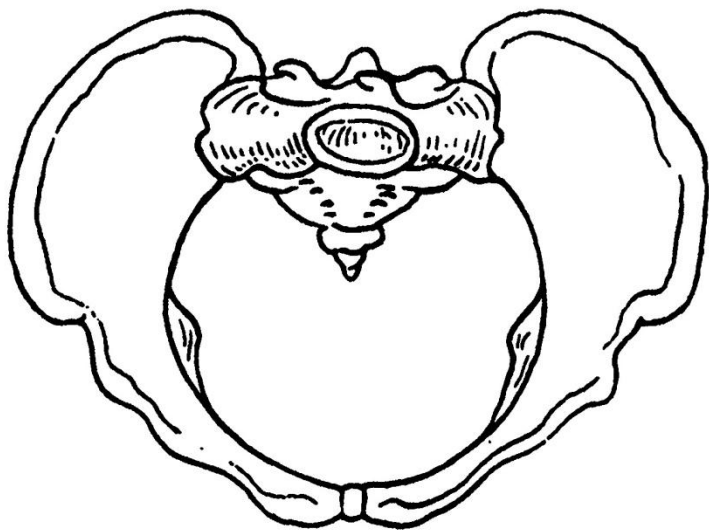

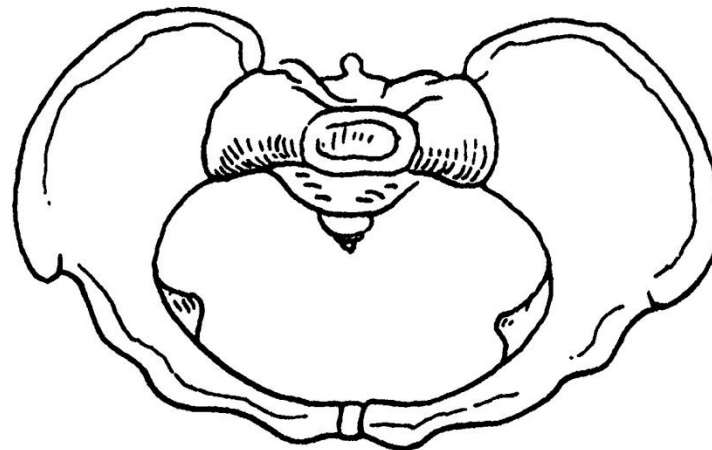

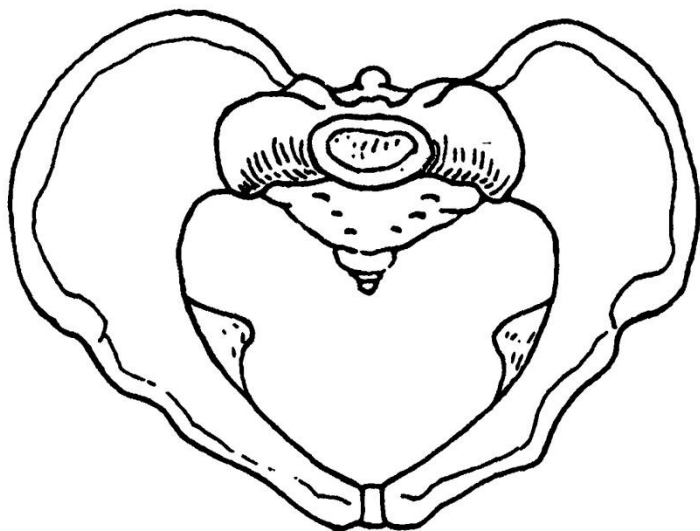

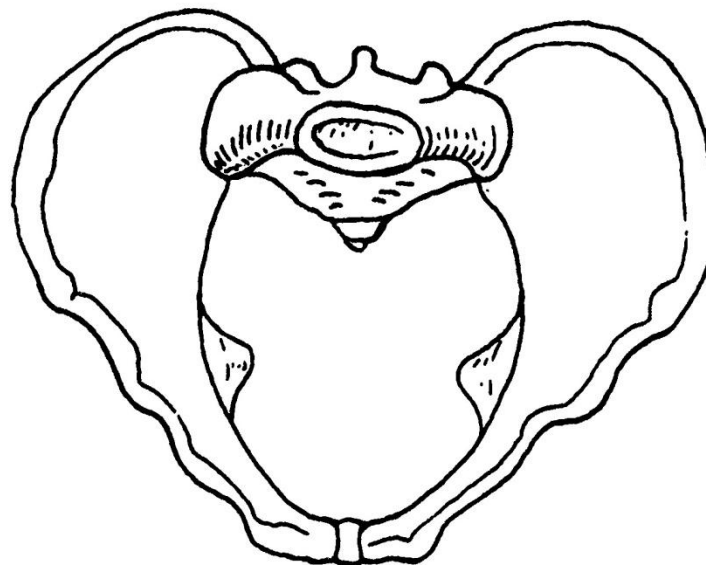

Типы таза (по Caldwell-Moloy).

