

Karaganda State Medical University  
Department of English

# Acute Cholecystitis

Made by: Kalyk Zhansaya  
Group: 2-003 GMF  
Checked by: Zhalikenova R.S

Karaganda 2016



Acute cholecystitis is the most common complication of cholelithiasis. Conversely,  $\geq 95\%$  of patients with acute cholecystitis have cholelithiasis. When a stone becomes impacted in the cystic duct and persistently obstructs it, acute inflammation results. Bile stasis triggers release of inflammatory enzymes (eg, phospholipase A, which converts lecithin to lysolecithin, which then may mediate inflammation). The damaged mucosa secretes more fluid into the gallbladder lumen than it absorbs. The resulting distention further releases inflammatory mediators (eg, prostaglandins), worsening mucosal damage and causing ischemia, all of which perpetuate inflammation. Bacterial infection can supervene. The vicious circle of fluid secretion and inflammation, when unchecked, leads to necrosis and perforation. If acute inflammation resolves then continues to recur, the gallbladder becomes fibrotic and contracted and does not concentrate bile or empty normally—features of chronic cholecystitis.



## Acute acalculous cholecystitis

Acalculous cholecystitis is cholecystitis without stones. It accounts for 5 to 10% of cholecystectomies done for acute cholecystitis. Risk factors include the following:

- Critical illness (eg, major surgery, burns, sepsis, or trauma)
- Prolonged fasting or TPN (both predispose to bile stasis)
- Shock
- Immune deficiency
- Vasculitis (eg, SLE, polyarteritis nodosa)

The mechanism probably involves inflammatory mediators released because of ischemia, infection, or bile stasis. Sometimes an infecting organism can be identified (eg, *Salmonella* sp or cytomegalovirus in immunodeficient patients). In young children, acute acalculous cholecystitis tends to follow a febrile illness without an identifiable infecting organism.



## Symptoms and Signs

Most patients have had prior attacks of biliary colic or acute cholecystitis. The pain of cholecystitis is similar in quality and location to biliary colic but lasts longer (ie, > 6 h) and is more severe. Vomiting is common, as is right subcostal tenderness. Within a few hours, the Murphy sign (deep inspiration exacerbates the pain during palpation of the right upper quadrant and halts inspiration) develops along with involuntary guarding of upper abdominal muscles on the right side. Fever, usually low grade, is common.

In the elderly, the first or only symptoms may be systemic and nonspecific (eg, anorexia, vomiting, malaise, weakness, fever). Sometimes fever does not develop.

Acute cholecystitis begins to subside in 2 to 3 days and resolves within 1 wk in 85% of patients even without treatment.

## Complications

Without treatment, 10% of patients develop localized perforation, and 1% develop free perforation and peritonitis. Increasing abdominal pain, high fever, and rigors with rebound tenderness or ileus suggest empyema (pus) in the gallbladder, gangrene, or perforation. When acute cholecystitis is accompanied by jaundice or cholestasis, partial common duct obstruction is likely, usually due to stones or inflammation.

Other complications include the following:

- Mirizzi syndrome: Rarely, a gallstone becomes impacted in the cystic duct and compresses and obstructs the common bile duct, causing cholestasis.
- Gallstone pancreatitis: Gallstones pass from the gallbladder into the biliary tract and block the pancreatic duct.
- Cholecystoenteric fistula: Infrequently, a large stone erodes the gallbladder wall, creating a fistula into the small bowel (or elsewhere in the abdominal cavity); the stone may pass freely or obstruct the small bowel (gallstone ileus).





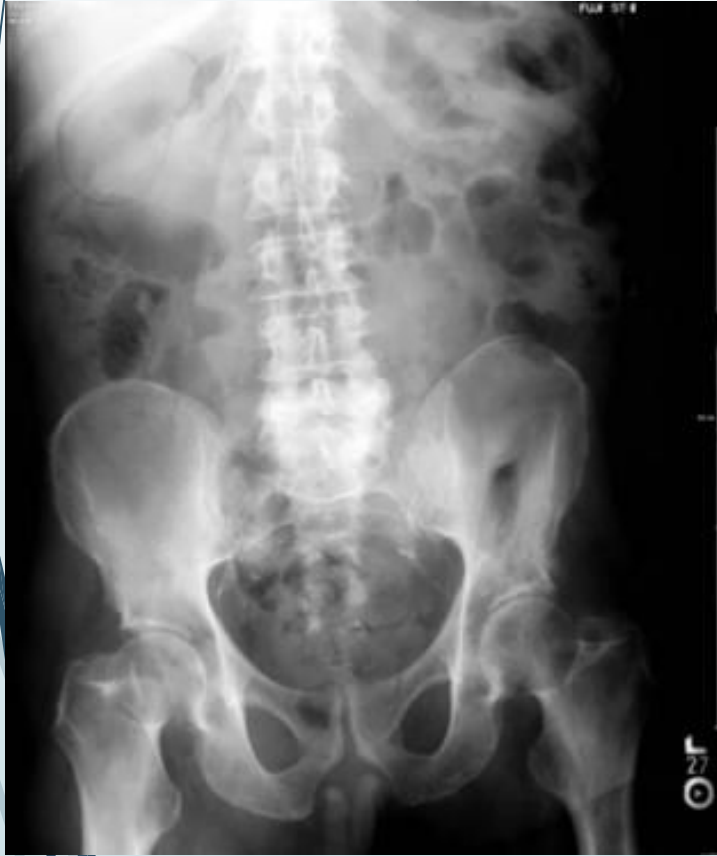

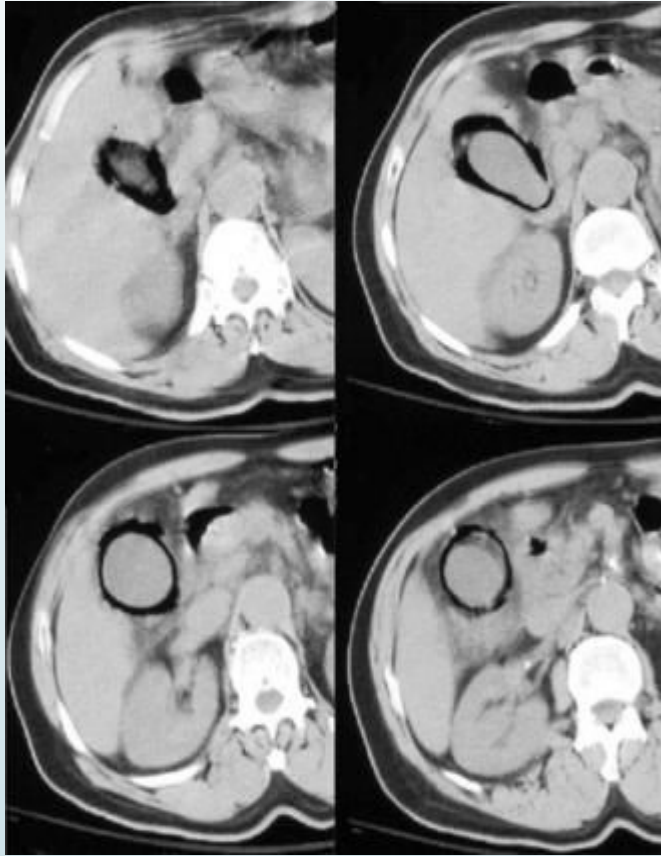

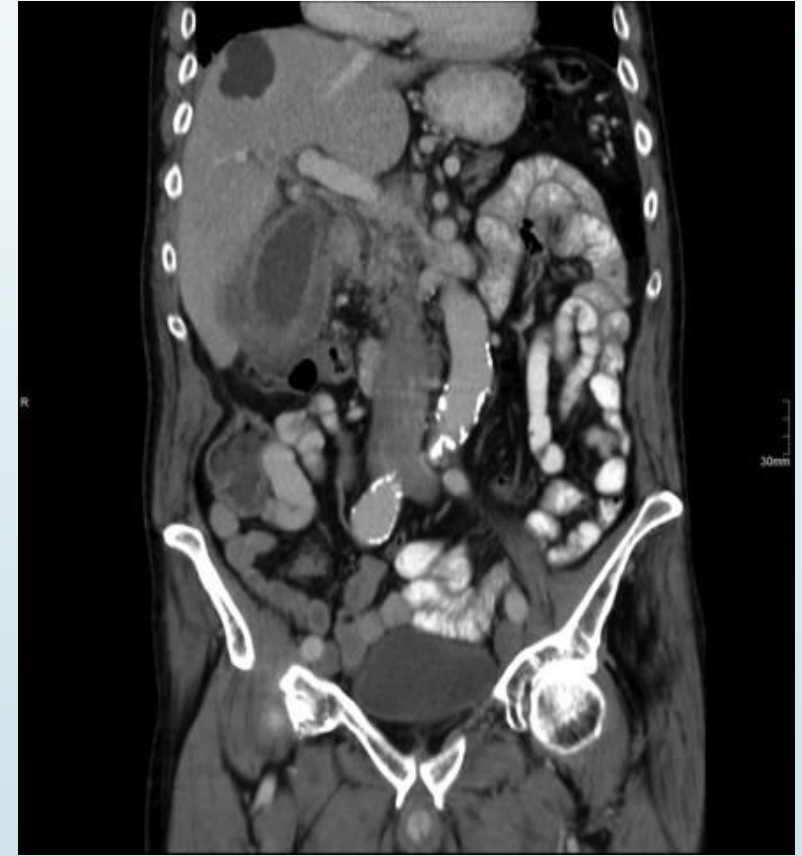

# Diagnosis

- Ultrasonography
- Cholescintigraphy if ultrasonography results are equivocal or if acalculous cholecystitis is suspected

Acute cholecystitis is suspected based on symptoms and signs.

Transabdominal ultrasonography is the best test to detect gallstones.

The test may also elicit local abdominal tenderness over the gallbladder (ultrasonographic Murphy sign). Pericholecystic fluid or thickening of the gallbladder wall indicates acute inflammation.

Cholescintigraphy is useful when results are equivocal; failure of the radionuclide to fill the gallbladder suggests an obstructed cystic duct (ie, an impacted stone). False-positive results may be due to the following:

- A critical illness
- Receiving TPN and no oral foods (because gallbladder stasis prevents filling)
- Severe liver disease (because the liver does not secrete the radionuclide)
- Previous sphincterotomy (which facilitates exit into the duodenum rather than the gallbladder)



# Treatment

- Supportive care (hydration, analgesics, antibiotics)
- Cholecystectomy

Management includes hospital admission, IV fluids, and analgesics, such as an NSAID ([ketorolac](#)) or opioid. Nothing is given orally, and nasogastric suction is instituted if vomiting or an ileus is present. Parenteral antibiotics are usually initiated to treat possible infection, but evidence of benefit is lacking. Empiric coverage, directed at gram-negative enteric organisms, involves IV regimens such as [ceftriaxone](#) 2 g q 24 h plus [metronidazole](#) 500 mg q 8 h, piperacillin/tazobactam 4 g q 6 h, or ticarcillin/clavulanate 4 g q 6 h.

Cholecystectomy cures acute cholecystitis and relieves biliary pain. Early cholecystectomy is generally preferred, best done during the first 24 to 48 h in the following situations:

- The diagnosis is clear and patients are at low surgical risk.
- Patients are elderly or have diabetes and are thus at higher risk of infectious complications.
- Patients have empyema, gangrene, perforation, or acalculous cholecystitis.